



โรงพยาบาลเชียงใหม่

427 หมู่ 2 ตำบล เชียงคาน อำเภอ
เชียงคาน เลย 42110

HN : 0045908

Name : นายลำพูน ดาวเรือง

Age : 01-01-1971 (54 ปี)

Operation Date : 22-03-2568 11:25:46

Treatment Coverage :

AN :

Gender: Male

Location :

โครงการคัดกรองมะเร็งลำไส้
(Colonoscopy Screening)

Screening Report (Colonoscopy)

ENDOSCOPIST

นพ.กิตติธิษณ์ เต็มรัมย์

ASSISTANTS

N/A

ATTENDENT

PATIENT IN: 11:25:46

OPERATION TIME : 11:25:46 - 11:32:33 (6 Minutes)

WITHDRAWAL TIME : - 11:32:33 (692 Minutes)

INSERTION TIME : 11:25:46 - 00000000 (685 Minutes)

PLACE :

ENDOSCOPE USED : medica SN 00000 [medica]

BRIEF HISTORY : FIT: +

INDICATION : CRC screening

ANESTHESIA : IV sedation

MEDICATION : N/A

PRE-DIAGNOSTIC : FIT: +

BOWEL PREPARATION : Good

TECHNIQUE : None

FINDINGS:

Anal canal:	Normal
Rectum:	Normal
Sigmoid Colon:	Normal
Descending Colon:	Normal
Splenic flexure:	multiple diverticular
Transverse Colon:	multiple diverticular
Hepatic flexure:	Normal
Ascending Colon:	multiple diverticular
Appendiceal Orifice:	Normal
Cecum:	Normal
Terminal ileum:	N/A

POST-DIAGNOSTIC

Colonic Diverticulosis

PROCEDURE

4523 Colonoscopy

COMPLICATION : No Immediate Complication

ESTIMATED BLOOD LOSS : N/A

BLOOD TRANSFUSION : N/A

PLAN : N/A



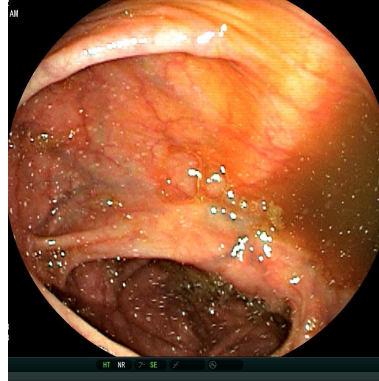

[1]



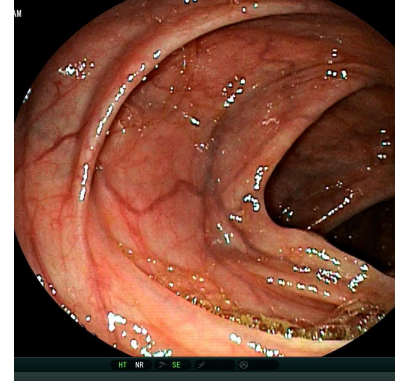

[2]



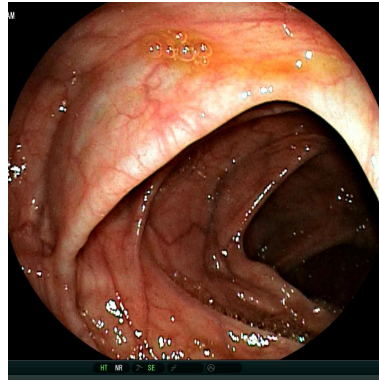

[3]



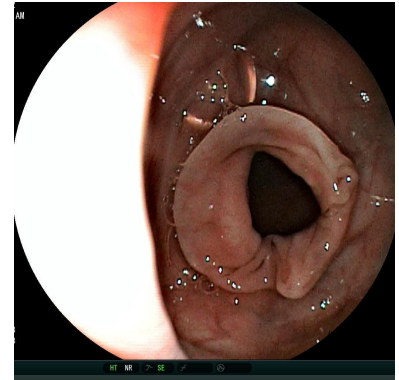

[4]



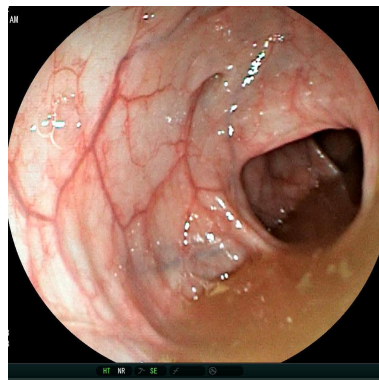

[5]



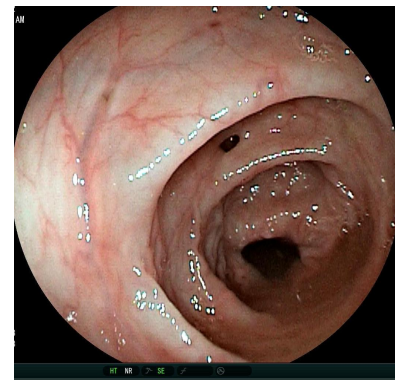

[6]



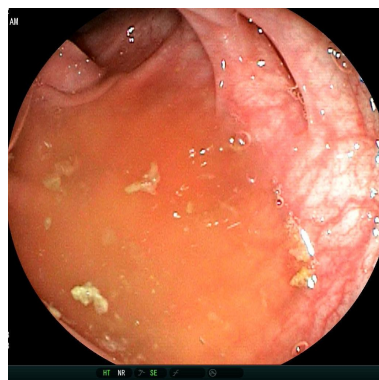

[7]



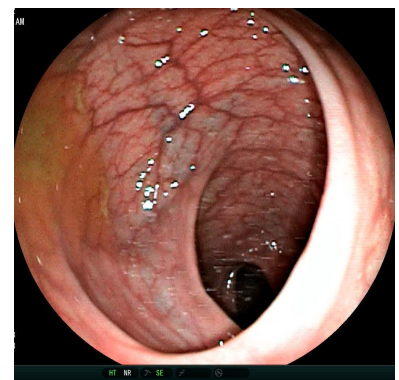

[8]

Signature _____ นพ.กิตติธิษณ์ เต็มรัมย์

Reported by EndoCAPTURE