



โรงพยาบาลเชียงใหม่

427 หมู่ 2 ตำบล เชียงคาน อำเภอ  
เชียงคาน เลข 42110

HN : 0051069

Name : นางวราภรณ์ บุทดา

Age : 01-01-1973 ( 52 ปี )

Operation Date : 21-03-2568 11:32:10

Treatment Coverage :

AN :

Gender: Female

Location :

โครงการคัดกรองมะเร็งลำไส้

(Colonoscopy Screening)

Screening Report (Colonoscopy)

#### ENDOSCOPIST

พญ.อุมาพร สีหะวงษ์

#### ASSISTANTS

N/A

#### ATTENDENT

PATIENT IN: 11:32:10

OPERATION TIME : 11:32:10 - 12:05:52 ( 33  
Minutes )

WITHDRAWAL TIME : 12:05:51 - 12:05:52 ( 0  
Minutes)

INSERTION TIME : 11:32:10 - 12:05:51 ( 33  
Minutes )

PLACE :

ENDOSCOPE USED : medica SN 00000 [medica]

BRIEF HISTORY : FIT+

INDICATION : CRC screening

ANESTHESIA : IV sedation

MEDICATION : N/A

PRE-DIAGNOSTIC : FIT+

BOWEL PREPARATION : Excellent

TECHNIQUE : None

#### FINDINGS:

|                      |        |
|----------------------|--------|
| Anal canal:          | Normal |
| Rectum:              | Normal |
| Sigmoid Colon:       | Normal |
| Descending Colon:    | Normal |
| Splenic flexure:     | Normal |
| Transverse Colon:    | Normal |
| Hepatic flexure:     | Normal |
| Ascending Colon:     | N/A    |
| Appendiceal Orifice: | N/A    |
| Cecum:               | N/A    |
| Terminal ileum:      | N/A    |

Incomplete colonoscopy due to difficult  
angulation

#### POST-DIAGNOSTIC

Normal

#### PROCEDURE

4523 Colonoscopy

COMPLICATION : None Complication

ESTIMATED BLOOD LOSS : N/A

BLOOD TRANSFUSION : N/A

PLAN : N/A



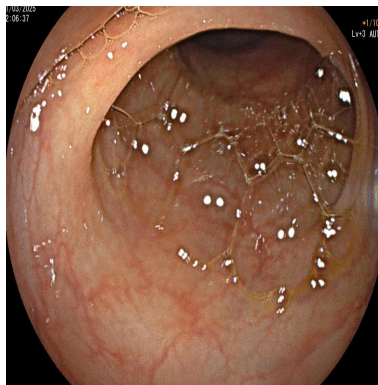

[1]



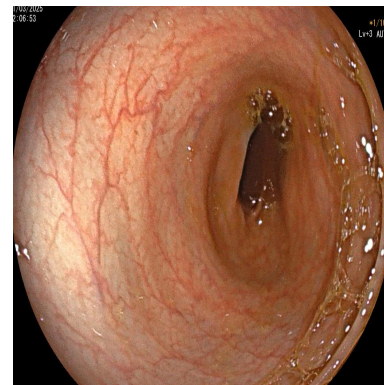

[2]



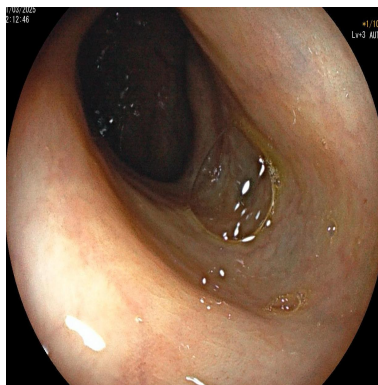

[3]



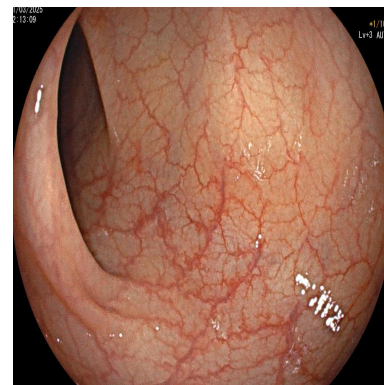

[4]



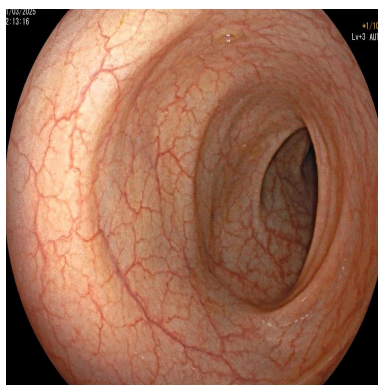

[5]



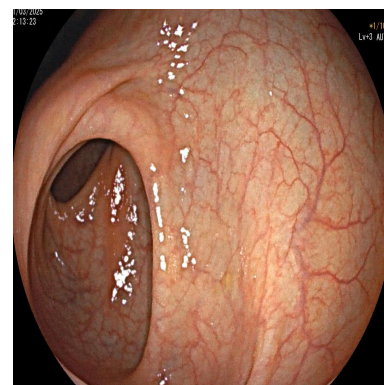

[6]



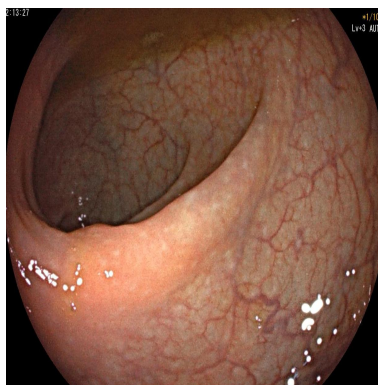

[7]



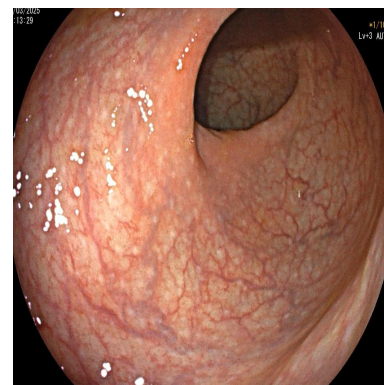

[8]

Signature

พญ.อุมาพร สีหะวงษ์

Reported by EndoCAPTURE