



โรงพยาบาลเชียงใหม่

427 หมู่ 2 ตำบล เชียงคาน อำเภอ
เชียงคาน เลย 42110

HN : 0069578

Name : นายสุพจน์ คำลา
Age : 01-01-1960 (65 ปี)

AN :

Gender: Male
Location :

โครงการคัดกรองมะเร็งลำไส้
(Colonoscopy Screening)

Operation Date : 22-03-2568 09:10:02
Treatment Coverage :

Screening Report (Colonoscopy)

ENDOSCOPIST

นพ.กิตติธัช เต็มรัมย์

ASSISTANTS

N/A

ATTENDENT

PATIENT IN: 09:10:02

OPERATION TIME : 09:10:02 - 09:25:59 (15
Minutes)

WITHDRAWAL TIME : - 09:25:59 (565 Minutes)

INSERTION TIME : 09:10:02 - 00000000 (550
Minutes)

PLACE :

ENDOSCOPE USED : medica SN 00000 [medica]

BRIEF HISTORY : FIT: +

INDICATION : CRC screening

ANESTHESIA : IV sedation

MEDICATION : N/A

PRE-DIAGNOSTIC : FIT: +

BOWEL PREPARATION : Good

TECHNIQUE : None

FINDINGS:

Anal canal: Normal

Rectum: Normal

Sigmoid Colon: sessile polyp size 0.5 cm
at 20 cm from AV

Descending Colon: Normal

Splenic flexure: Normal

Transverse Colon: Normal

Hepatic flexure: Normal

Ascending Colon: Normal

Appendiceal Orifice: N/A

Cecum: N/A

Terminal ileum: N/A

POST-DIAGNOSTIC

Sigmoid Colonic polyp

PROCEDURE

4523 Colonoscopy

4542 Polypectomy

Hemoclip 1 pcs.

COMPLICATION : No Immediate Complication

ESTIMATED BLOOD LOSS : N/A

BLOOD TRANSFUSION : N/A

PLAN : N/A



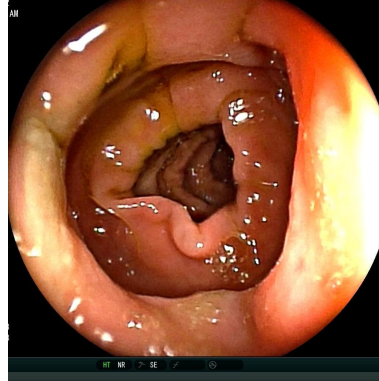

[1]



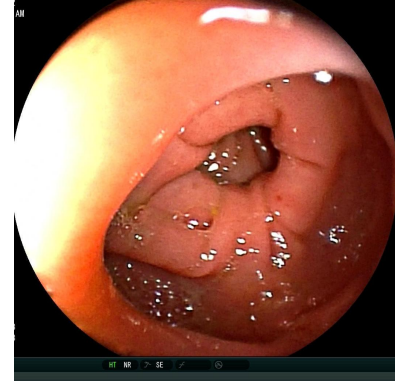

[2]



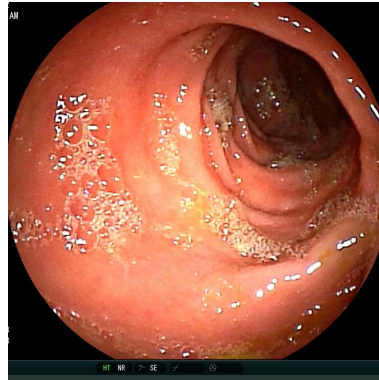

[3]



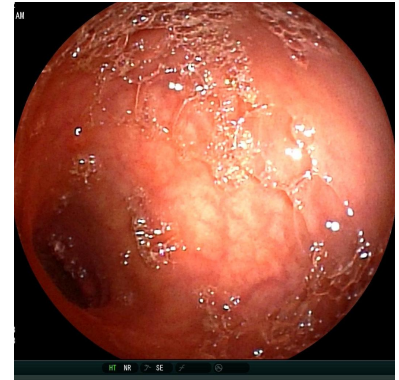

[4]



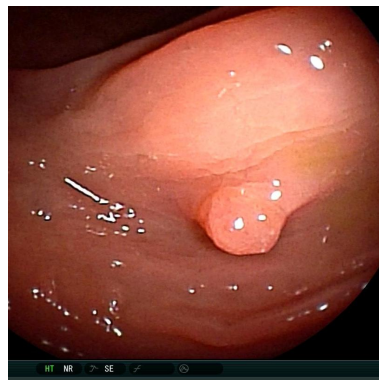

[5]



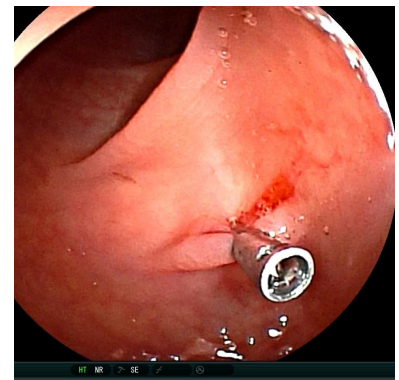

[6]



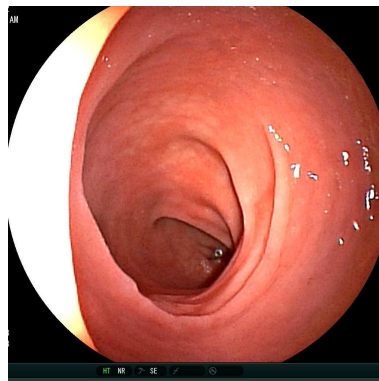

[7]



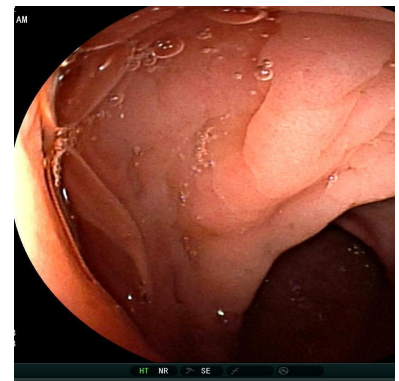

[8]

Signature

กิตติธัช เต็มรัมย์

นพ.กิตติธัช เต็มรัมย์

Reported by EndoCAPTURE