



โรงพยาบาลเชียงใหม่

427 หมู่ 2 ตำบล เชียงคาน อำเภอ  
เชียงคาน เลข 42110

HN : 5405793

Name : นางจินตนา สุทธิ  
Age : 01-01-1964 ( 61 ปี )

AN :

Gender: Female  
Location :

โครงการคัดกรองมะเร็งลำไส้  
(Colonoscopy Screening)

Operation Date : 22-03-2568 11:03:27  
Treatment Coverage :

Screening Report (Colonoscopy)

#### ENDOSCOPIST

พญ.อุมาพร สีหะวงษ์

#### ASSISTANTS

N/A

#### ATTENDENT

PATIENT IN: 11:03:27

OPERATION TIME : 11:03:27 - 11:09:14 ( 5 Minutes )

WITHDRAWAL TIME : 11:09:14 - 11:09:14 ( 0 Minutes )

INSERTION TIME : 11:03:27 - 11:09:14 ( 5 Minutes )

PLACE :

ENDOSCOPE USED : medica SN 00000 [medica]

BRIEF HISTORY : FIT+

INDICATION : CRC screening

ANESTHESIA : IV sedation

MEDICATION : N/A

PRE-DIAGNOSTIC : FIT+

BOWEL PREPARATION : Excellent

TECHNIQUE : None

#### FINDINGS:

|                      |        |
|----------------------|--------|
| Anal canal:          | Normal |
| Rectum:              | Normal |
| Sigmoid Colon:       | Normal |
| Descending Colon:    | Normal |
| Splenic flexure:     | Normal |
| Transverse Colon:    | Normal |
| Hepatic flexure:     | Normal |
| Ascending Colon:     | Normal |
| Appendiceal Orifice: | Normal |
| Cecum:               | Normal |
| Terminal ileum:      | Normal |

#### POST-DIAGNOSTIC

Normal Colonoscopy

#### PROCEDURE

4523 Colonoscopy

COMPLICATION : None Complication

ESTIMATED BLOOD LOSS : N/A

BLOOD TRANSFUSION : N/A

PLAN : N/A



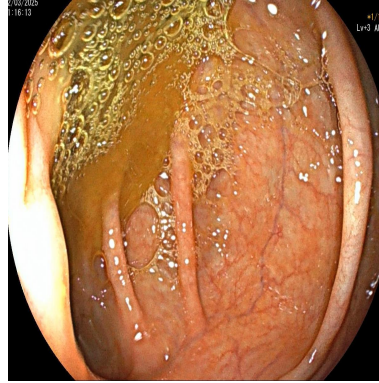

[1]



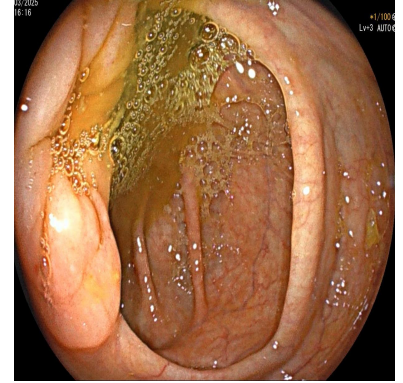

[2]



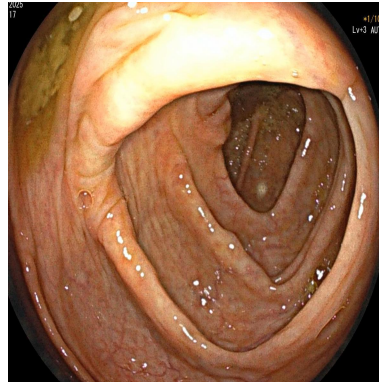

[3]



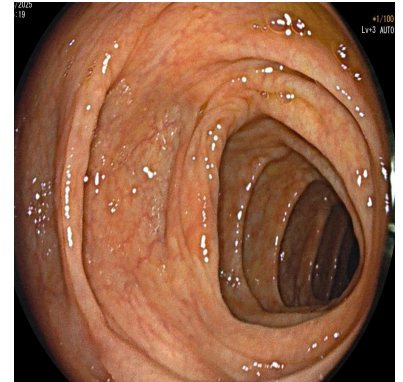

[4]



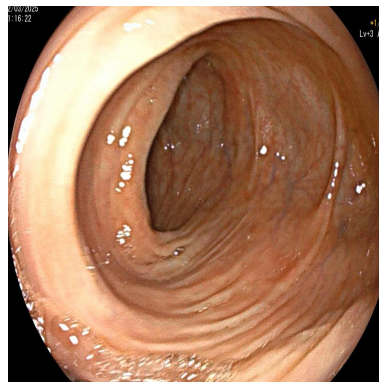

[5]



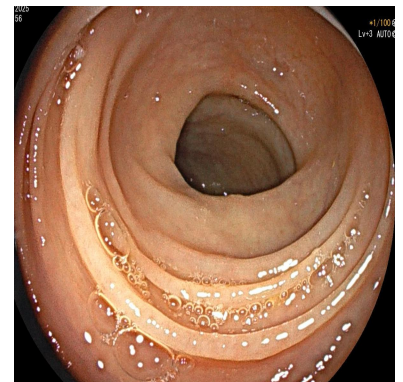

[6]



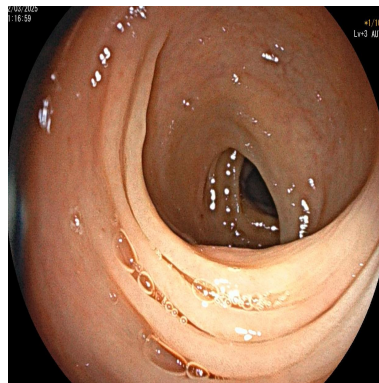

[7]



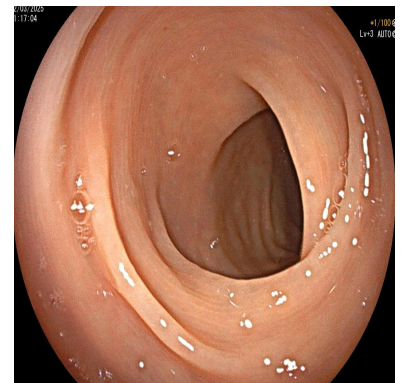

[8]

Signature

พญ.อุมาพร สีหะวงษ์

Reported by EndoCAPTURE



โรงพยาบาลเชียงคาน

427 หมู่ 2 ตำบล เชียงคาน อำเภอ  
เชียงคาน เลข 42110

HN : 5405793

Name : นางจินตนา สุทธิ  
Age : 01-01-1964 ( 61 ปี )

AN :

Gender: Female  
Location :

โครงการคัดกรองมะเร็งลำไส้  
(Colonoscopy Screening)

Operation Date : 22-03-2568 11:03:27

Treatment Coverage :

Screening Report (Colonoscopy)



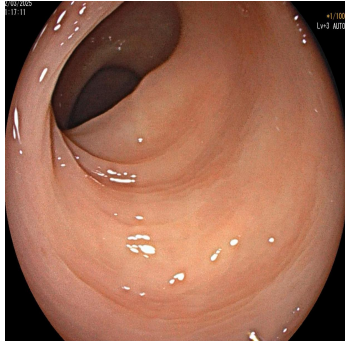

[9]



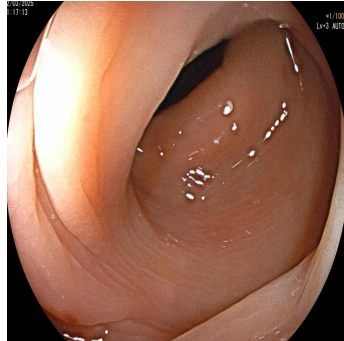

[10]



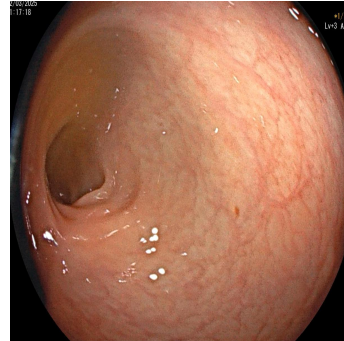

[11]



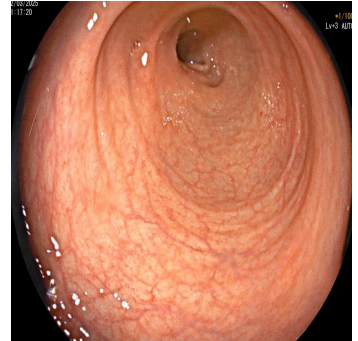

[12]

Signature

พญ.อุมาพร สีหะวงษ์

Reported by EndoCAPTURE