



โรงพยาบาลเชียงใหม่

427 หมู่ 2 ตำบล เชียงคาน อำเภอ
เชียงคาน เลย 42110

HN : 5406570

Name : นายชาติชาย พุนศรีวัฒน์

Age : 01-01-1972 (53 ปี)

Operation Date : 21-03-2568 11:23:19

Treatment Coverage :

AN :

Gender: Male

Location :

โครงการคัดกรองมะเร็งลำไส้
(Colonoscopy Screening)
Screening Report (Colonoscopy)

ENDOSCOPIST

พญ.อุมาพร สีหะวงษ์

ASSISTANTS

N/A

ATTENDENT

พญ.อุมาพร สีหะวงษ์

PATIENT IN: 11:23:19

OPERATION TIME : 11:23:19 - 11:27:52 (4 Minutes)

WITHDRAWAL TIME : - 11:27:52 (687 Minutes)

INSERTION TIME : 11:23:19 - 00000000 (683 Minutes)

PLACE :

ENDOSCOPE USED : medica SN 00000 [medica]

BRIEF HISTORY :

INDICATION : CRC screening

ANESTHESIA : IV sedation

MEDICATION : N/A

BOWEL PREPARATION : Good

TECHNIQUE : None

FINDINGS:

Anal canal:

Normal

Rectum:

Normal

Sigmoid Colon:

Normal

Descending Colon:

Normal

Splenic flexure:

Normal

Transverse Colon:

Normal

Hepatic flexure:

Normal

Ascending Colon:

Normal

Appendiceal Orifice:

Normal

Cecum:

Normal

Terminal ileum:

N/A

POST-DIAGNOSTIC

Normal Colonoscopy

PROCEDURE

4523 Colonoscopy

COMPLICATION : None Complication

ESTIMATED BLOOD LOSS : N/A

BLOOD TRANSFUSION : N/A

PLAN : N/A



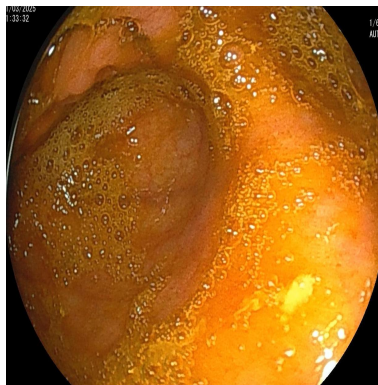

[1]



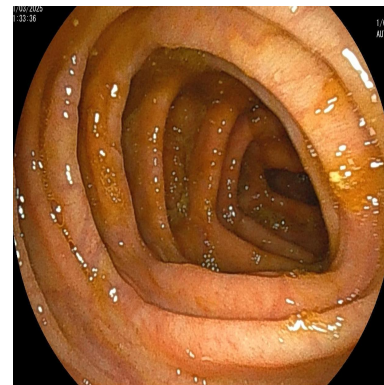

[2]



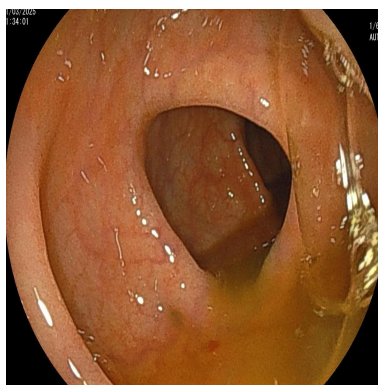

[3]



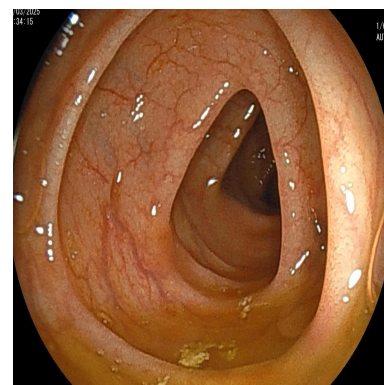

[4]



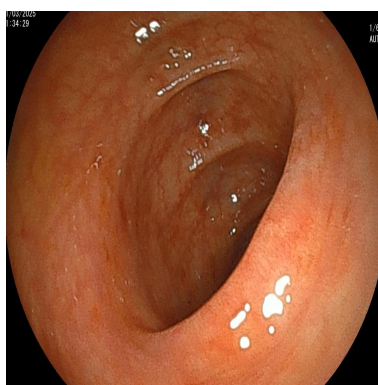

[5]



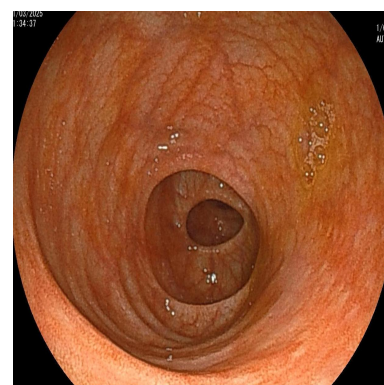

[6]



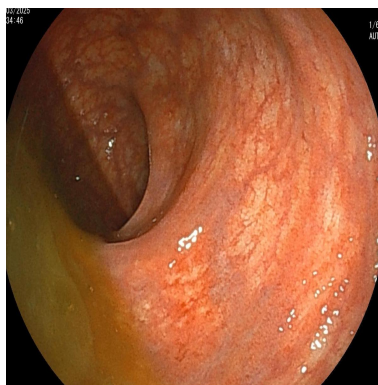

[7]



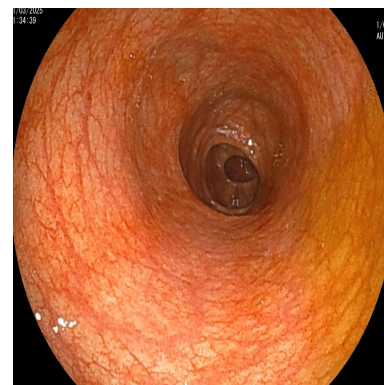

[8]

Signature

พญ.อุมาพร สีหะวงษ์

Reported by EndoCAPTURE