



โรงพยาบาลเชียงใหม่

427 หมู่ 2 ตำบล เชียงคาน อำเภอ
เชียงคาน เลย 42110

HN : 5409744

Name : นายวีระ ประทุมสิทธิ์

Age : 01-01-1968 (57 ปี)

Operation Date : 22-03-2568 11:43:38

Treatment Coverage :

AN :

Gender: Male

Location :

โครงการคัดกรองมะเร็งลำไส้

(Colonoscopy Screening)

Screening Report (Colonoscopy)

ENDOSCOPIST

พญ.อุมพร สีหะวงษ์

ASSISTANTS

N/A

ATTENDENT

พญ.อุมพร สีหะวงษ์

PATIENT IN: 11:43:38

OPERATION TIME : 11:43:38 - 11:55:26 (11
Minutes)

WITHDRAWAL TIME : - 11:55:26 (715 Minutes)

INSERTION TIME : 11:43:38 - 00000000 (703
Minutes)

PLACE : Station 1

ENDOSCOPE USED : medica SN 00000 [medica]

BRIEF HISTORY :

INDICATION : CRC screening

ANESTHESIA : IV sedation

MEDICATION : N/A

BOWEL PREPARATION : Excellent

TECHNIQUE : None

FINDINGS:

Anal canal:	Normal
Rectum:	Normal
Sigmoid Colon:	polyp3mm, polypectomy-->specimen loss
Descending Colon:	Normal
Splenic flexure:	Normal
Transverse Colon:	Normal
Hepatic flexure:	Normal
Ascending Colon:	Polyp8mm, NICE2
Appendiceal Orifice:	Normal
Cecum:	Normal
Terminal ileum:	Normal

POST-DIAGNOSTIC

K635 Colonic polyp

PROCEDURE

4542 Polypectomy

Hot snare

SPECIMEN : Rt side colon 1 Bottle

COMPLICATION : No Immediate Complication

ESTIMATED BLOOD LOSS : N/A

BLOOD TRANSFUSION : N/A

PLAN : N/A



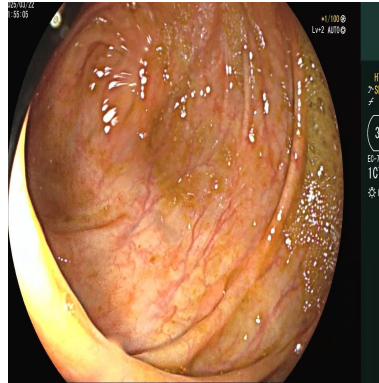

[1]



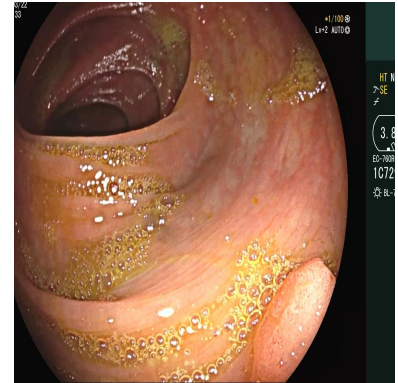

[2]



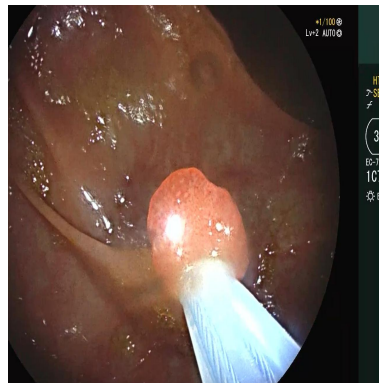

[3]



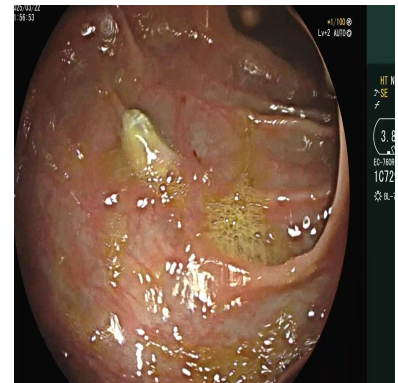

[4]



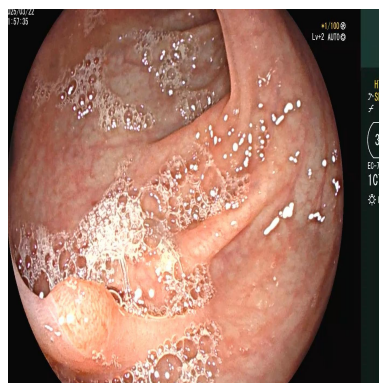

[5]



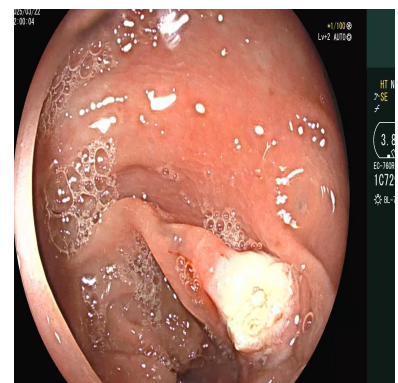

[6]



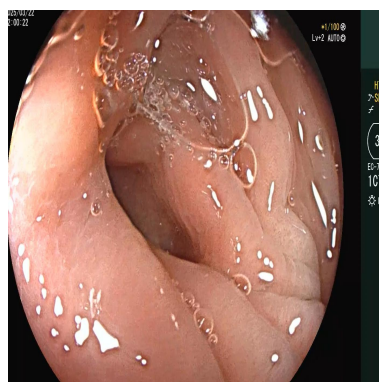

[7]



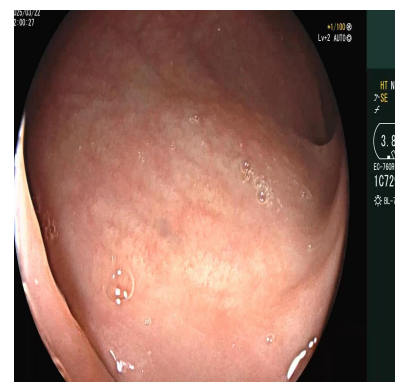

[8]

Signature

พญ.อุมพร สีหะวงษ์

Reported by EndoCAPTURE