



โรงพยาบาลเชียงใหม่

427 หมู่ 2 ตำบล เชียงคาน อำเภอ
เชียงคาน เลย 42110

HN : 5504797

Name : นายแสวง ไสภาพ
Age : 01-01-1962 (63 ปี)

AN :

Gender: Male
Location :

โครงการคัดกรองมะเร็งลำไส้
(Colonoscopy Screening)

Operation Date : 21-03-2568 16:37:32
Treatment Coverage :

Screening Report (Colonoscopy)

ENDOSCOPIST

นพ.ชอศักดิ์ เสาโรส

ASSISTANTS

N/A

ATTENDENT

PATIENT IN: 16:37:32

OPERATION TIME : 16:37:32 - 16:49:17 (11
Minutes)

WITHDRAWAL TIME : - 16:49:17 (1009 Minutes)

INSERTION TIME : 16:37:32 - 00000000 (997
Minutes)

PLACE : Station02

ENDOSCOPE USED : medica SN 00000 [medica]

BRIEF HISTORY : Fit test positive

INDICATION : CRC screening

ANESTHESIA : IV sedation

MEDICATION : N/A

PRE-DIAGNOSTIC : Fit test positive

BOWEL PREPARATION : Good

TECHNIQUE : None

FINDINGS:

Anal canal:

Normal

Rectum:

Polyp 3 mm at upper
rectum colon 10 cm from
AV > polypectomy

Sigmoid Colon:

Pedunculated polyp 2 cm
at sigmoid colon 30 cm
from AV > polypectomy +
clipping*1

Descending Colon:

Normal

Splenic flexure:

Normal

Transverse Colon:

Normal

Hepatic flexure:

Normal

Ascending Colon:

Normal

Appendiceal Orifice:

Normal

Cecum:

Normal

Terminal ileum:

Normal

POST-DIAGNOSTIC

K635 Colonic polyp

K621 Rectal polyp

PROCEDURE

4523 Colonoscopy

4542 Polypectomy

Hemoclip 1 pcs.

COMPLICATION : None Complication

ESTIMATED BLOOD LOSS : N/A

BLOOD TRANSFUSION : N/A

PLAN : N/A



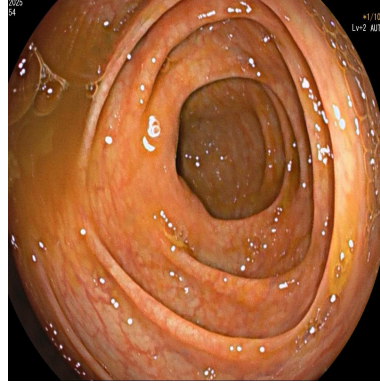

[1]



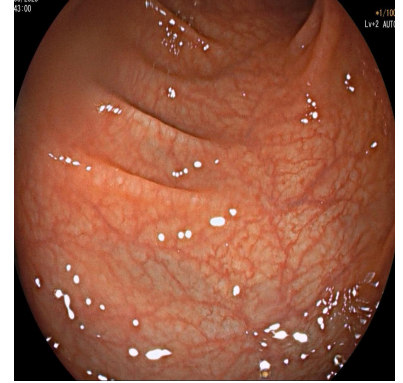

[2]



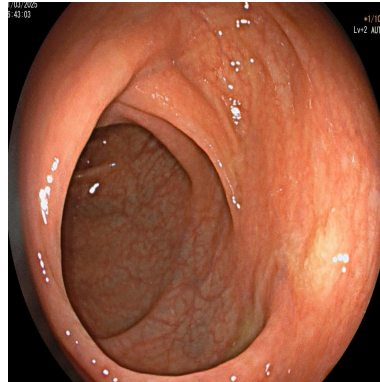

[3]



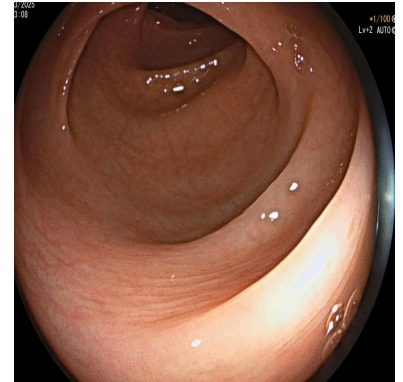

[4]



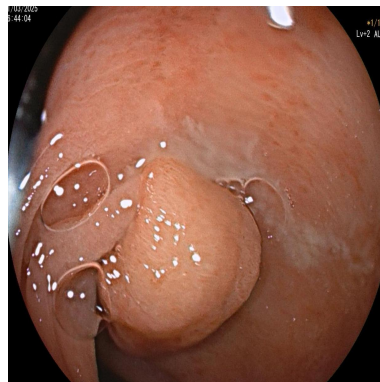

[5]



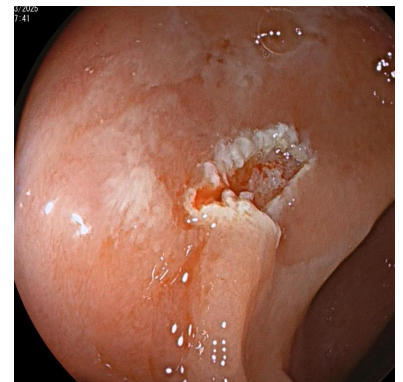

[6]



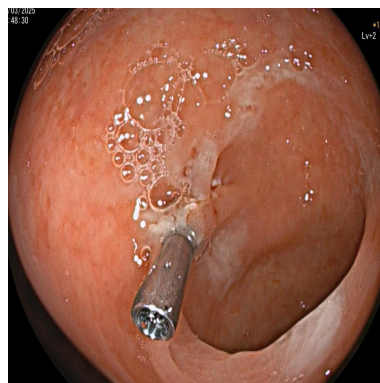

[7]



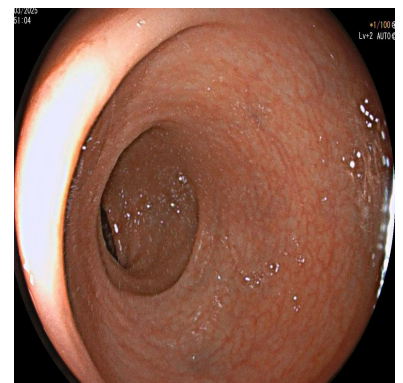

[8]

Signature _____ นพ.ชอศักดิ์ เสาโรส

Reported by EndoCAPTURE