



โรงพยาบาลเชียงคาน

427 หมู่ 2 ตำบล เชียงคาน อำเภอ เชียงคาน เลย 42110

HN : 5505302

Name : นางบุร พรมพันธ์

Gender : หญิง

Age : 61 ปี

Operation Date : 22-03-2568 (12:11:48)

โครงการคัดกรองมะเร็งลำไส้ (Colonoscopy Screening)

Screening Report (Colonoscopy)

ENDOSCOPIST

นพ.กิตติธัช เต็มรัมย์

ASSISTANTS

N/A

ATTENDENT

PATIENT IN: 12:11:48

OPERATION TIME : 12:11:48 - 12:39:03 (27 Minutes)

WITHDRAWAL TIME : 12:39:02 - 12:39:03 (0 Minutes)

INSERTION TIME : 12:11:48 - 12:39:02 (27 Minutes)

PLACE :

ENDOSCOPE USED : medica SN 00000 [medica]

BRIEF HISTORY : FIT+

INDICATION : CRC screening

ANESTHESIA : IV sedation

MEDICATION : N/A

PRE-DIAGNOSTIC : FIT+

BOWEL PREPARATION : Good

TECHNIQUE : None

FINDINGS:

Anal canal:	Normal
Rectum:	Normal
Sigmoid Colon:	Normal
Descending Colon:	Normal
Splenic flexure:	Normal
Transverse Colon:	Normal
Hepatic flexure:	Normal
Ascending Colon:	Normal
Appendiceal Orifice:	Normal
Cecum:	Normal
Terminal ileum:	N/A

POST-DIAGNOSTIC

Normal Colonoscopy

PROCEDURE

4523 Colonoscopy

COMPLICATION : None Complication

ESTIMATED BLOOD LOSS : N/A

BLOOD TRANSFUSION : N/A

PLAN : N/A



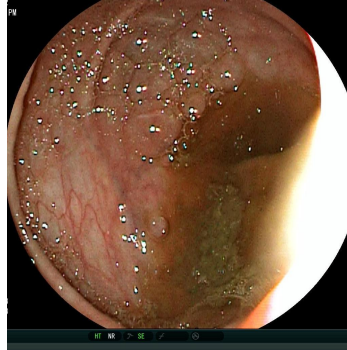

[1]



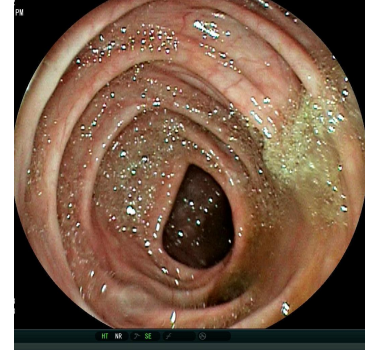

[2]



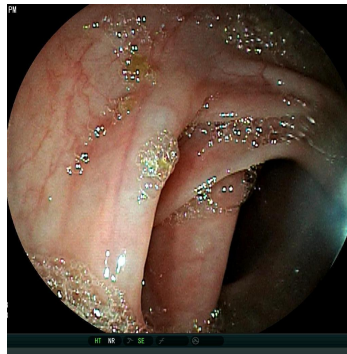

[3]



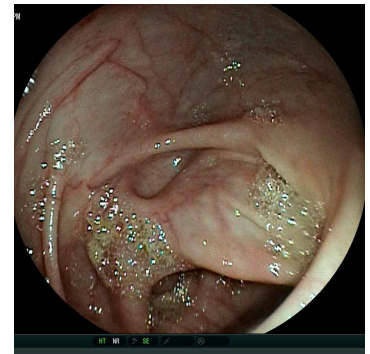

[4]



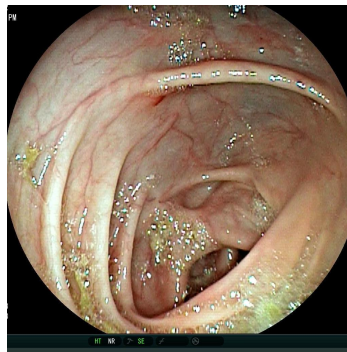

[5]



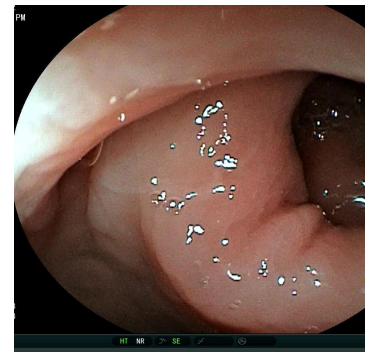

[6]



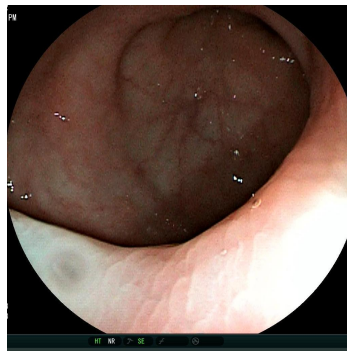

[7]



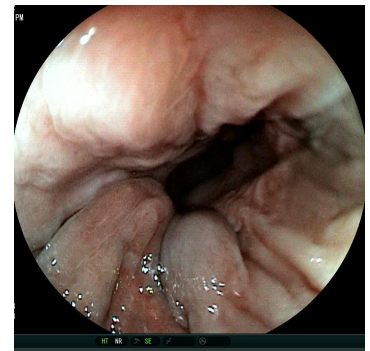

[8]

Signature

กิตติธัช เต็มรัมย์

นพ.กิตติธัช เต็มรัมย์

Reported by EndoCAPTURE