



โรงพยาบาลเชียงใหม่

427 หมู่ 2 ตำบล เชียงคาน อำเภอ
เชียงคาน เลย 42110

HN : 5603903

Name : นายอินทร์ทอง มูลหล้า

Age : 01-01-1961 (64 ปี)

Operation Date : 21-03-2568 10:37:44

Treatment Coverage :

AN :

Gender: Male

Location :

โครงการคัดกรองมะเร็งลำไส้

(Colonoscopy Screening)

Screening Report (Colonoscopy)

ENDOSCOPIST

พว.ชอรรถศักดิ์ เสาร์โสง

ASSISTANTS

N/A

ATTENDENT

PATIENT IN: 10:37:44

OPERATION TIME : 10:37:44 - 10:55:01 (17
Minutes)

WITHDRAWAL TIME : - 10:55:01 (655 Minutes)

INSERTION TIME : 10:37:44 - 00000000 (637
Minutes)

PLACE :

ENDOSCOPE USED : medica SN 00000 [medica]

BRIEF HISTORY : Fit test positive

INDICATION : CRC screening

ANESTHESIA : IV sedation

MEDICATION : N/A

PRE-DIAGNOSTIC : Fit test positive

BOWEL PREPARATION : Good

TECHNIQUE : None

FINDINGS:

Anal canal:

Normal

Rectum:

Normal

Sigmoid Colon:

Normal

Descending Colon:

Polyp at 40 cm from AV
,NICE2 , size 3 mm

Splenic flexure:

Normal

Transverse Colon:

Normal

Hepatic flexure:

Normal

Ascending Colon:

Normal

Appendiceal Orifice:

Normal

Cecum:

Normal

Terminal ileum:

Normal

POST-DIAGNOSTIC

K635 Colonic polyp

PROCEDURE

4523 Colonoscopy

4542 Polypectomy

COMPLICATION : None Complication

ESTIMATED BLOOD LOSS : N/A

BLOOD TRANSFUSION : N/A

PLAN : N/A



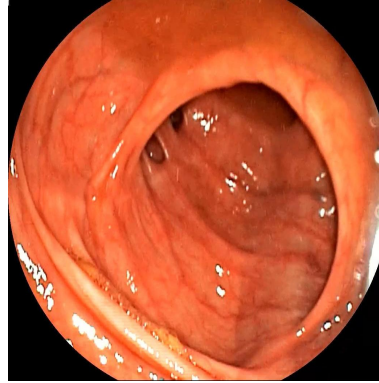

[1]



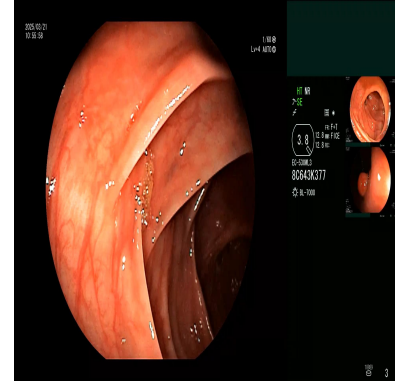

[2]



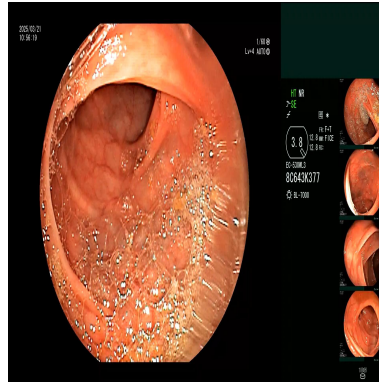

[3]



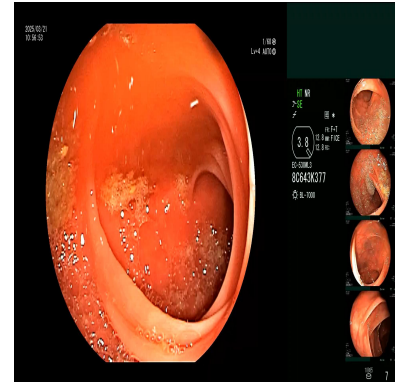

[4]



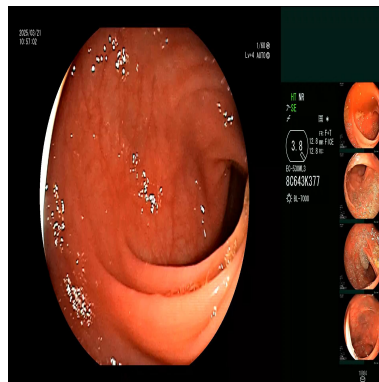

[5]



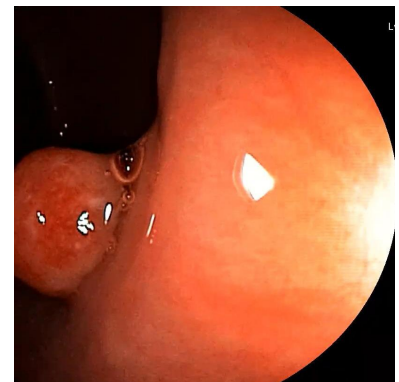

[6]



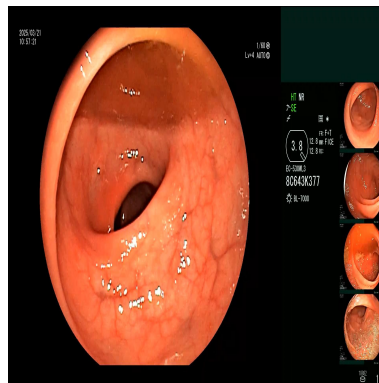

[7]



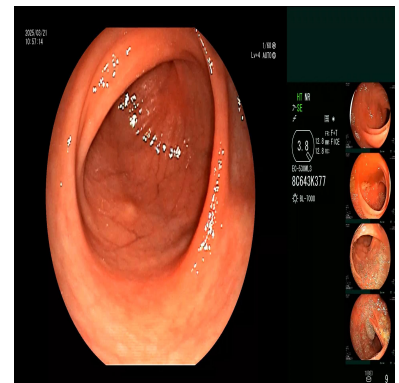

[8]

Signature

พว.ชอรรถศักดิ์ เสาร์โสง

Reported by EndoCAPTURE