



โรงพยาบาลเชียงใหม่

427 หมู่ 2 ตำบล เชียงคาน อำเภอ
เชียงคาน เลข 42110

HN : 5607373

Name : นายทินพว ไสคำ
Age : 01-01-1965 (60 ปี)

AN :

Gender: Male
Location :

โครงการคัดกรองมะเร็งลำไส้
(Colonoscopy Screening)

Operation Date : 22-03-2568 10:27:16
Treatment Coverage :

Screening Report (Colonoscopy)

ENDOSCOPIST

นพ.ชอศศักดิ์ เสาร์โส

ASSISTANTS

N/A

ATTENDENT

PATIENT IN: 10:27:16

OPERATION TIME : 10:27:16 - 10:41:40 (14
Minutes)

WITHDRAWAL TIME : - 10:41:40 (641 Minutes)

INSERTION TIME : 10:27:16 - 00000000 (627
Minutes)

PLACE : Station 1

ENDOSCOPE USED : medica SN 00000 [medica]

BRIEF HISTORY : Fit test positive

INDICATION : CRC screening

ANESTHESIA : IV sedation

MEDICATION : N/A

PRE-DIAGNOSTIC : Fit test positive

BOWEL PREPARATION : Good

TECHNIQUE : None

FINDINGS:

Anal canal:

Normal

Rectum:

Normal

Sigmoid Colon:

Normal

Descending Colon:

Normal

Splenic flexure:

Normal

Transverse Colon:

Sessile polyp 50 cm from
AV, size 3 mm, NICE2 >
polypectomy > tissue loss

Hepatic flexure:

Normal

Ascending Colon:

Sessile polyp 60 cm from
AV, size 5 mm, NICE2 >
polypectomy > tissue loss

Appendiceal Orifice:

Normal

Cecum:

Normal

Terminal ileum:

Normal

POST-DIAGNOSTIC

K635 Colonic polyp

PROCEDURE

4523 Colonoscopy

4542 Polypectomy

COMPLICATION : None Complication

ESTIMATED BLOOD LOSS : N/A

BLOOD TRANSFUSION : N/A

PLAN : N/A



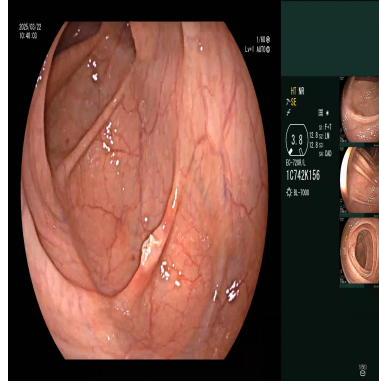

[1]



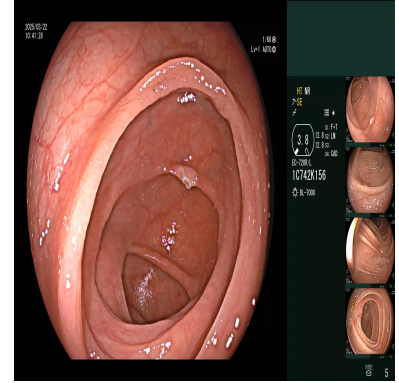

[2]



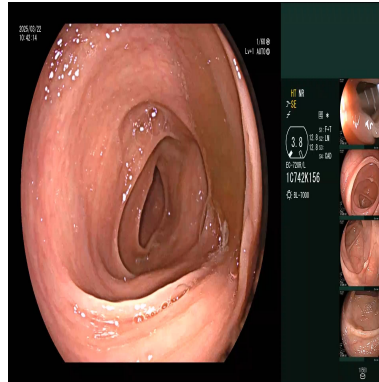

[3]



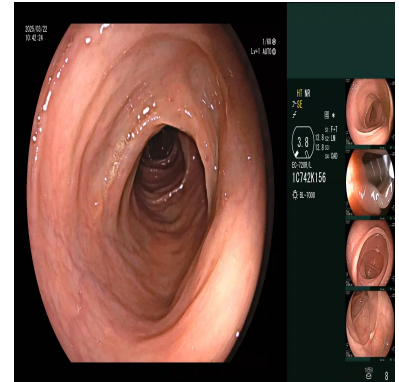

[4]



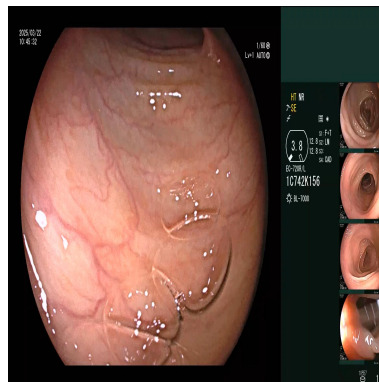

[5]



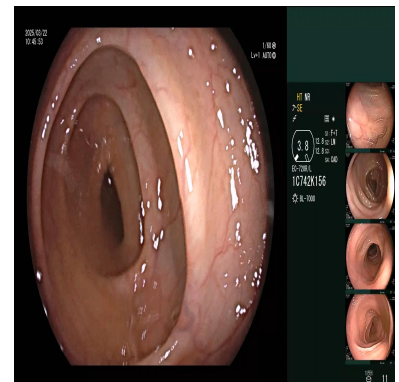

[6]



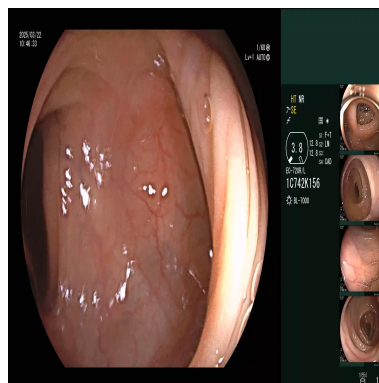

[7]



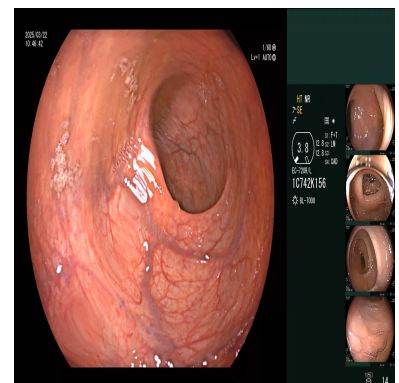

[8]

Signature

นพ.ชอศศักดิ์ เสาร์โส

Reported by EndoCAPTURE