



โรงพยาบาลเชียงใหม่

427 หมู่ 2 ตำบล เชียงคาน อำเภอ
เชียงคาน เลข 42110

HN : 5701824

Name : นางวิสาร พิวศิริ
Age : 01-01-1957 (68 ปี)

AN :

Gender: Female
Location :

โครงการคัดกรองมะเร็งลำไส้
(Colonoscopy Screening)

Operation Date : 21-03-2568 09:25:47
Treatment Coverage :

Screening Report (Colonoscopy)

ENDOSCOPIST

นพ.กิตติธิ์ เต็มรัมย์

ASSISTANTS

N/A

ATTENDENT

PATIENT IN: 09:25:47

OPERATION TIME : 09:25:47 - 09:34:59 (9 Minutes)

WITHDRAWAL TIME : - 09:34:59 (574 Minutes)

INSERTION TIME : 09:25:47 - 00000000 (565 Minutes)

PLACE :

ENDOSCOPE USED : medica SN 00000 [medica]

BRIEF HISTORY : FIT+

INDICATION : CRC screening

ANESTHESIA : IV sedation

MEDICATION : N/A

PRE-DIAGNOSTIC : FIT+

BOWEL PREPARATION : Good

TECHNIQUE : None

FINDINGS:

Anal canal:	Normal
Rectum:	Normal
Sigmoid Colon:	Normal
Descending Colon:	Normal
Splenic flexure:	Normal
Transverse Colon:	Normal
Hepatic flexure:	Normal
Ascending Colon:	Normal
Appendiceal Orifice:	Normal
Cecum:	Normal
Terminal ileum:	N/A

POST-DIAGNOSTIC

Normal

PROCEDURE

4523 Colonoscopy

COMPLICATION : None Complication

ESTIMATED BLOOD LOSS : N/A

BLOOD TRANSFUSION : N/A

PLAN : N/A



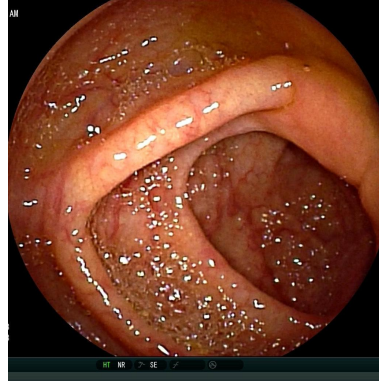

[1]



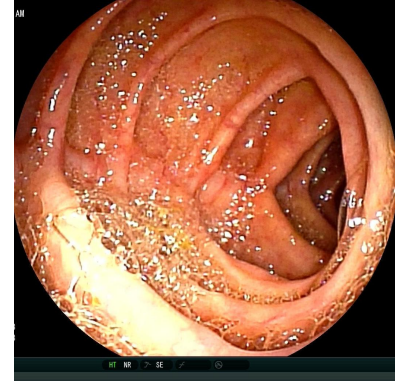

[2]



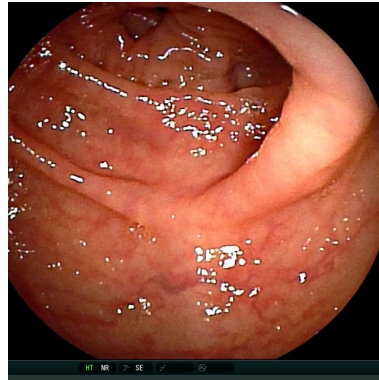

[3]



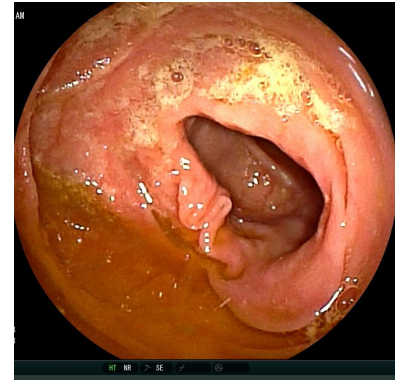

[4]



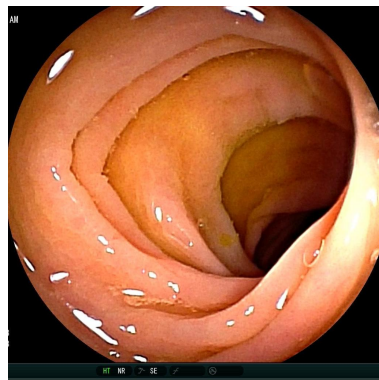

[5]



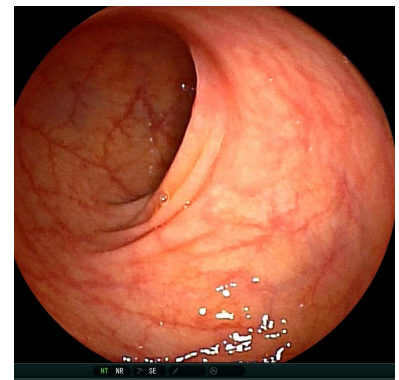

[6]



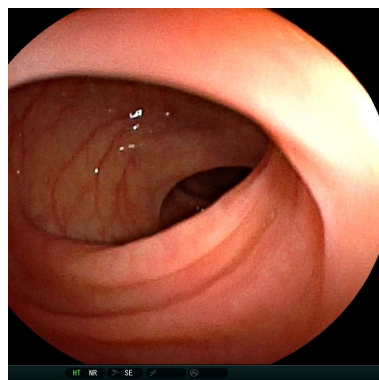

[7]



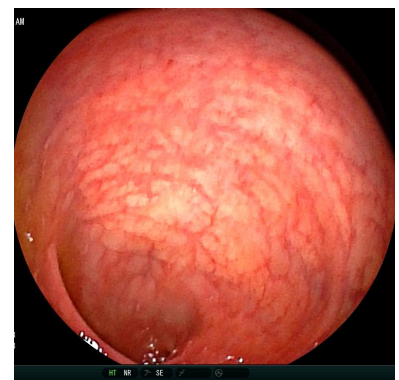

[8]

Signature _____ นพ.กิตติธิ์ เต็มรัมย์

Reported by EndoCAPTURE