



โรงพยาบาลเชียงใหม่

427 หมู่ 2 ตำบล เชียงคาน อำเภอ
เชียงคาน เลย 42110

HN : 5901357

Name : นายสิริโชค อุตโท
Age : 01-01-1971 (54 ปี)

Operation Date : 21-03-2568 09:17:51

Treatment Coverage :

AN :

Gender: Male
Location :

โครงการคัดกรองมะเร็งลำไส้
(Colonoscopy Screening)

Screening Report (Colonoscopy)

ENDOSCOPIST

นพ.กิตติรัช เต็มรัมย์

ASSISTANTS

N/A

ATTENDENT

นพ.กิตติรัช เต็มรัมย์

PATIENT IN: 09:17:51

OPERATION TIME : 09:17:51 - 09:20:53 (3 Minutes)

WITHDRAWAL TIME : - 09:20:53 (560 Minutes)

INSERTION TIME : 09:17:51 - 00000000 (557 Minutes)

PLACE :

ENDOSCOPE USED : medica SN 00000 [medica]

BRIEF HISTORY : FIT+

INDICATION : CRC screening

ANESTHESIA : IV sedation

MEDICATION : N/A

PRE-DIAGNOSTIC : FIT+

BOWEL PREPARATION : Good

TECHNIQUE : None

FINDINGS:

Anal canal:

Normal

Rectum:

Normal

Sigmoid Colon:

Normal

Descending Colon:

Normal

Splenic flexure:

Normal

Transverse Colon:

Normal

Hepatic flexure:

Normal

Ascending Colon:

Normal

Appendiceal Orifice:

Normal

Cecum:

Normal

Terminal ileum:

N/A

POST-DIAGNOSTIC

Normal

PROCEDURE

4523 Colonoscopy

COMPLICATION : None Complication

ESTIMATED BLOOD LOSS : N/A

BLOOD TRANSFUSION : N/A

PLAN : N/A



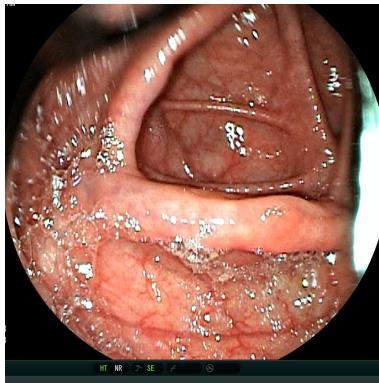

[1]



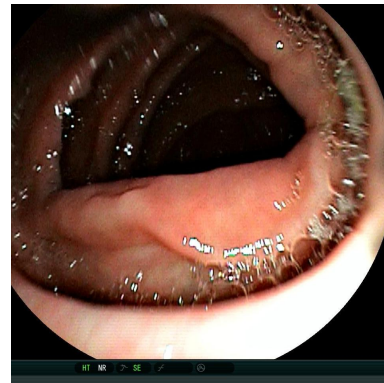

[2]



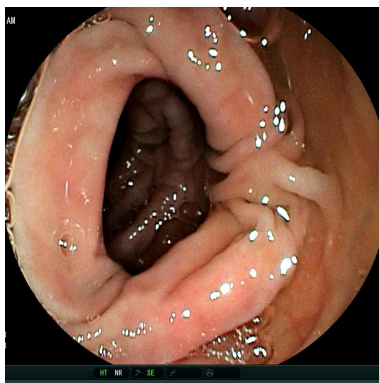

[3]



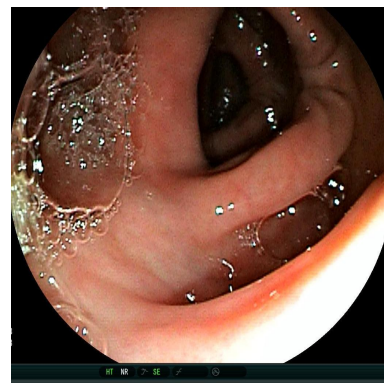

[4]



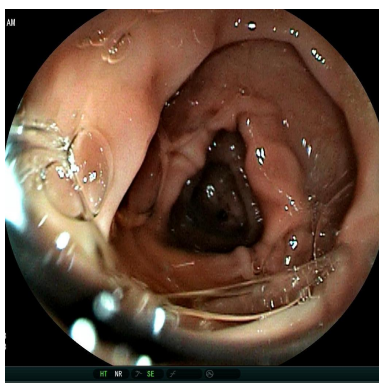

[5]



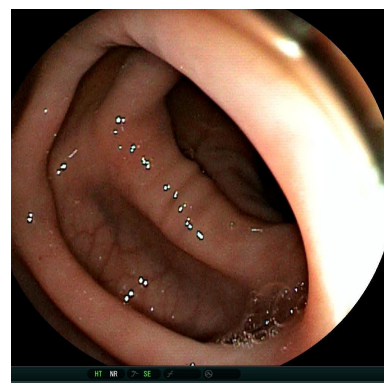

[6]



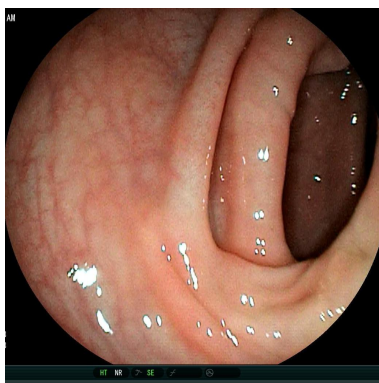

[7]



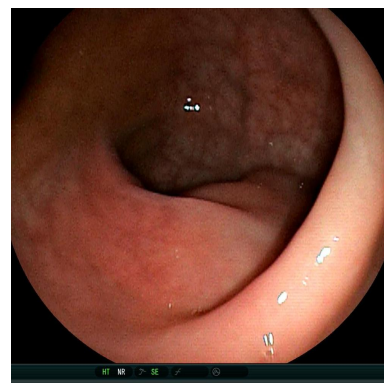

[8]

Signature _____ นพ.กิตติรัช เต็มรัมย์

Reported by EndoCAPTURE