



โรงพยาบาลเชียงใหม่

427 หมู่ 2 ตำบล เชียงคาน อำเภอ
เชียงคาน เลย 42110

HN : 6100122

Name : นายสุพจน์ อองภา

Age : 01-01-1961 (64 ปี)

Operation Date : 21-03-2568 16:06:33

Treatment Coverage :

AN :

Gender: Male

Location :

โครงการคัดกรองมะเร็งลำไส้
(Colonoscopy Screening)

Screening Report (Colonoscopy)

ENDOSCOPIST

พญ.อุมาพร สีหะวงษ์

ASSISTANTS

N/A

ATTENDENT

PATIENT IN: 16:06:33

OPERATION TIME : 16:06:33 - 16:24:02 (17
Minutes)

WITHDRAWAL TIME : 16:24:02 - 16:24:02 (0
Minutes)

INSERTION TIME : 16:06:33 - 16:24:02 (17
Minutes)

PLACE :

ENDOSCOPE USED : medica SN 00000 [medica]

BRIEF HISTORY : FIT+

INDICATION : CRC screening

ANESTHESIA : IV sedation

MEDICATION : N/A

PRE-DIAGNOSTIC : FIT+

BOWEL PREPARATION : Good

TECHNIQUE : None

FINDINGS:

Anal canal:

Normal

Rectum:

Normal

Sigmoid Colon:

Sessile polyp NICE 2, size
1 cm at sigmoid colon (20
cm from anal verge)

Descending Colon:

Normal

Splenic flexure:

Normal

Transverse Colon:

Normal

Hepatic flexure:

Normal

Ascending Colon:

Normal

Appendiceal Orifice:

Normal

Cecum:

Normal

Terminal ileum:

N/A

POST-DIAGNOSTIC

Colonic polyp at Sigmoid colon

PROCEDURE

4523 Colonoscopy

Adrenalin injection 1 ml. 4542 Polypectomy

COMPLICATION : None Complication

ESTIMATED BLOOD LOSS : N/A

BLOOD TRANSFUSION : N/A

PLAN : N/A



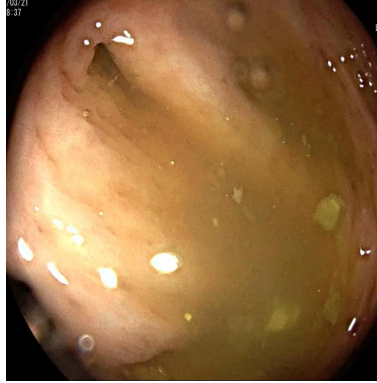

[1]



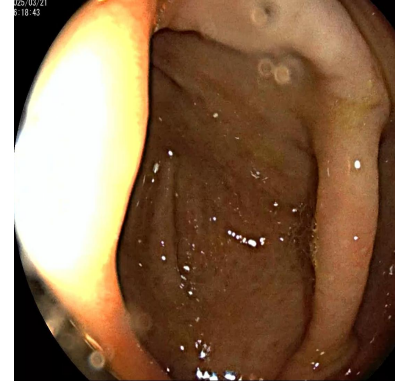

[2]



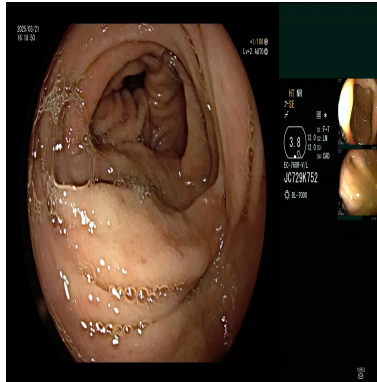

[3]



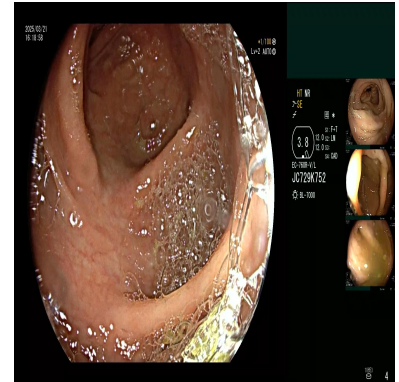

[4]



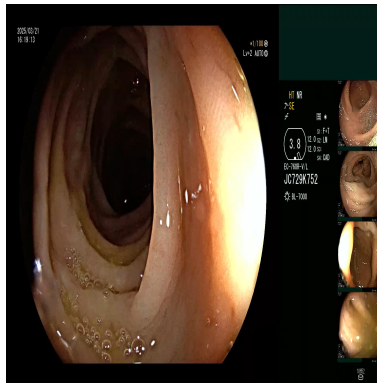

[5]



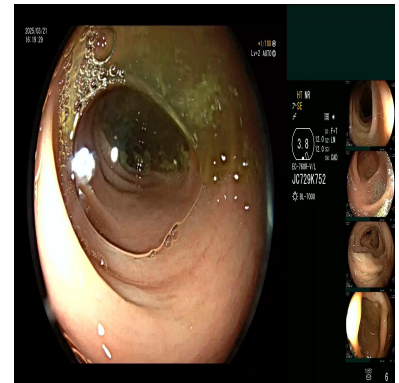

[6]

Signature _____ พญ.อุมาพร สีหะวงษ์

Reported by EndoCAPTURE