



โรงพยาบาลเชียงใหม่

427 หมู่ 2 ตำบล เชียงคาน อำเภอ  
เชียงคาน เลข 42110

HN : 6402741

Name : นางนภาพร ชัยวาลัย

Age : 01-01-1968 ( 57 ปี )

Operation Date : 22-03-2568 12:15:27

Treatment Coverage :

AN :

Gender: Female

Location :

โครงการคัดกรองมะเร็งลำไส้

(Colonoscopy Screening)

Screening Report (Colonoscopy)

#### ENDOSCOPIST

นพ.ชอศักดิ์ เสาโรส

#### ASSISTANTS

N/A

#### ATTENDENT

PATIENT IN: 12:15:27

OPERATION TIME : 12:15:27 - 12:37:40 ( 22  
Minutes )

WITHDRAWAL TIME : - 12:37:40 (757 Minutes)

INSERTION TIME : 12:15:27 - 00000000 ( 735  
Minutes )

PLACE :

ENDOSCOPE USED : medica SN 00000 [medica]

BRIEF HISTORY : Fit test +

INDICATION : CRC screening

ANESTHESIA : IV sedation

MEDICATION : N/A

PRE-DIAGNOSTIC : Fit test +

BOWEL PREPARATION : Good

TECHNIQUE : None

FINDINGS:

Anal canal:

Normal

Rectum:

Normal

Sigmoid Colon:

Large peducated polyp  
size 2.5 cm 30 cm from AV  
> polypectomy

Descending Colon:

Normal

Splenic flexure:

Normal

Transverse Colon:

Normal

Hepatic flexure:

Normal

Ascending Colon:

Normal

Appendiceal Orifice:

Normal

Cecum:

Normal

Terminal ileum:

Normal

POST-DIAGNOSTIC

K635 Colonic polyp

PROCEDURE

4523 Colonoscopy

4542 Polypectomy

COMPLICATION : None Complication

ESTIMATED BLOOD LOSS : N/A

BLOOD TRANSFUSION : N/A

PLAN : N/A



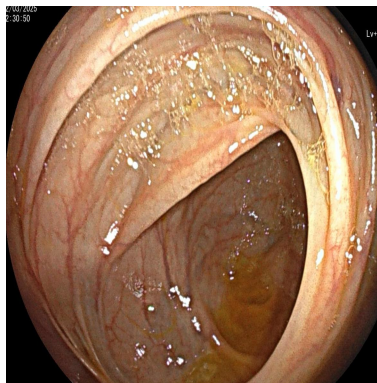

[1]



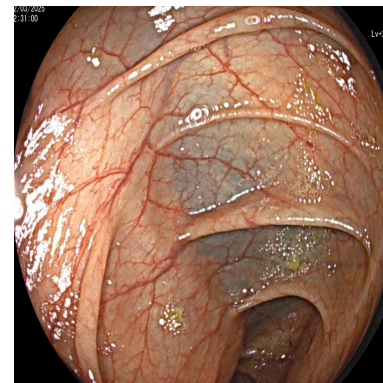

[2]



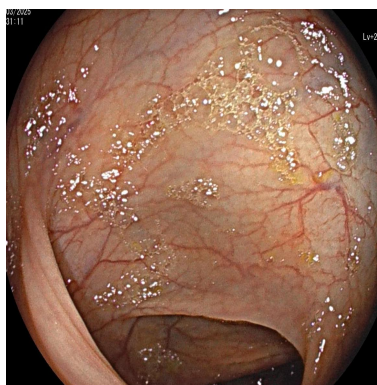

[3]



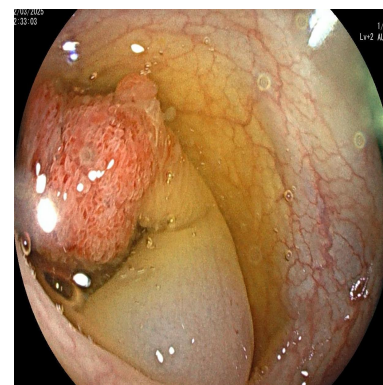

[4]



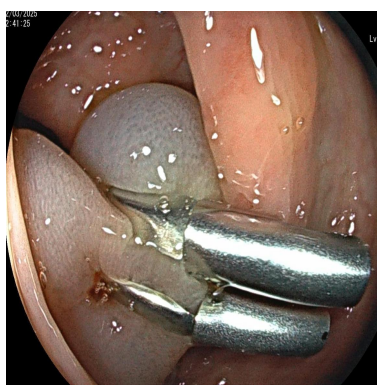

[5]



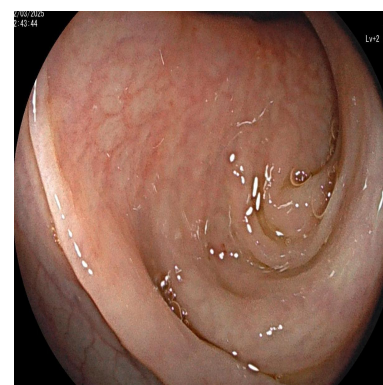

[6]



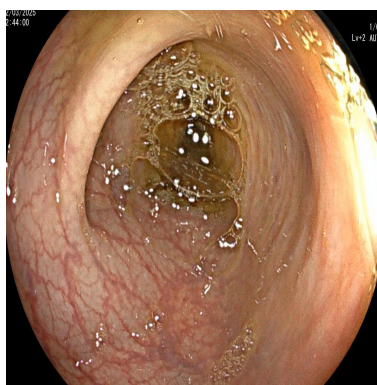

[7]



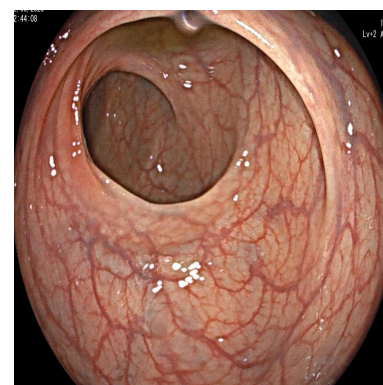

[8]

Signature

นพ.ชอศักดิ์ เสาโรส

Reported by EndoCAPTURE