



โรงพยาบาลเชียงใหม่

427 หมู่ 2 ตำบล เชียงคาน อำเภอ  
เชียงคาน เลข 42110

HN : 6403075

Name : นางอศราพร มูลหล้า

Age : 01-01-1969 ( 56 ปี )

Operation Date : 21-03-2568 14:46:42

Treatment Coverage :

AN :

Gender: Female

Location :

โครงการคัดกรองมะเร็งลำไส้

(Colonoscopy Screening)

Screening Report (Colonoscopy)

#### ENDOSCOPIST

พญ.อุมพร สีหะวงษ์

#### ASSISTANTS

N/A

#### ATTENDENT

พญ.อุมพร สีหะวงษ์

PATIENT IN: 14:46:42

OPERATION TIME : 14:46:42 - 14:58:22 ( 11  
Minutes )

WITHDRAWAL TIME : - 14:58:22 (898 Minutes)

INSERTION TIME : 14:46:42 - 00000000 ( 886  
Minutes )

PLACE : Station02

ENDOSCOPE USED : medica SN 00000 [medica]

#### BRIEF HISTORY :

INDICATION : CRC screening

ANESTHESIA : IV sedation

MEDICATION : N/A

BOWEL PREPARATION : Excellent

TECHNIQUE : None

#### FINDINGS:

|                      |          |
|----------------------|----------|
| Anal canal:          | Normal   |
| Rectum:              | Normal   |
| Sigmoid Colon:       | Normal   |
| Descending Colon:    | Normal   |
| Splenic flexure:     | Normal   |
| Transverse Colon:    | Normal   |
| Hepatic flexure:     | Normal   |
| Ascending Colon:     | Normal   |
| Appendiceal Orifice: | Normal   |
| Cecum:               | polyp5mm |
| Terminal ileum:      | Normal   |

#### POST-DIAGNOSTIC

K635 Colonic polyp

#### PROCEDURE

4542 Polypectomy

cold snare

1 Bottle

COMPLICATION : None Complication

ESTIMATED BLOOD LOSS : N/A

BLOOD TRANSFUSION : N/A

PLAN : N/A



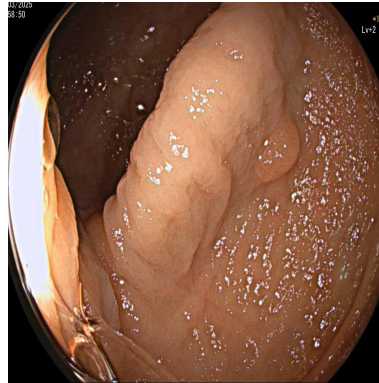

[1]



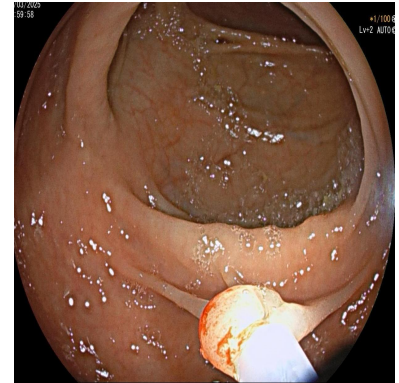

[2]



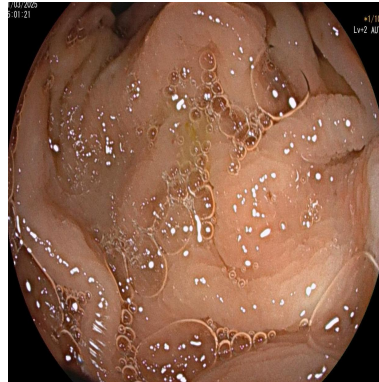

[3]



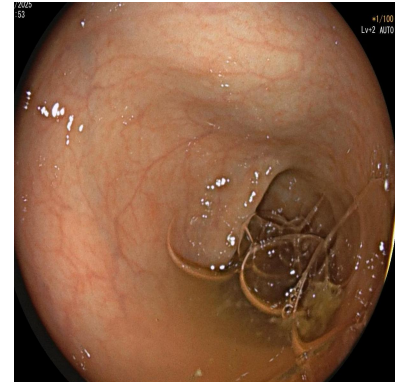

[4]



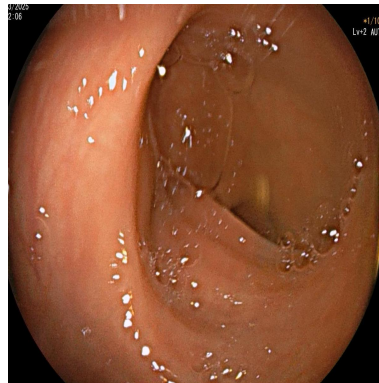

[5]



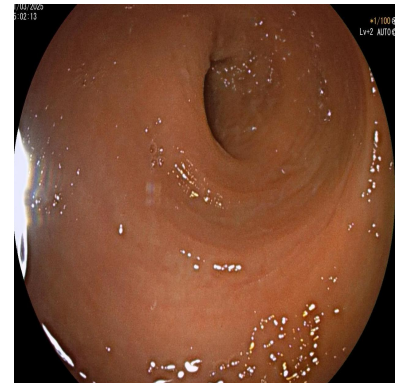

[6]



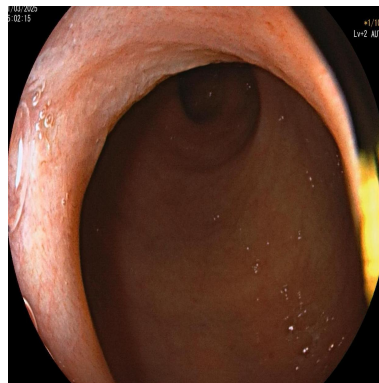

[7]

Signature \_\_\_\_\_ พญ.อุมพร สีหะวงษ์

Reported by EndoCAPTURE