



โรงพยาบาลเชียงใหม่

427 หมู่ 2 ตำบล เชียงคาน อำเภอ
เชียงคาน เลข 42110

HN : 6800954

Name : นางสาวทองหล่อ คำมะณี

Age : 01-01-1973 (52 ปี)

Operation Date : 21-03-2568 11:05:43

Treatment Coverage :

AN :

Gender: Female

Location :

โครงการคัดกรองมะเร็งลำไส้
(Colonoscopy Screening)

Screening Report (Colonoscopy)

ENDOSCOPIST

พญ.อุมาพร สีหะวงษ์

ASSISTANTS

N/A

ATTENDENT

พญ.อุมาพร สีหะวงษ์

PATIENT IN: 11:05:43

OPERATION TIME : 11:05:43 - 11:16:58 (11
Minutes)

WITHDRAWAL TIME : - 11:16:58 (676 Minutes)

INSERTION TIME : 11:05:43 - 00000000 (665
Minutes)

PLACE :

ENDOSCOPE USED : medica SN 00000 [medica]

BRIEF HISTORY :

INDICATION : CRC screening

ANESTHESIA : IV sedation

MEDICATION : N/A

BOWEL PREPARATION : Good

TECHNIQUE : None

FINDINGS:

Anal canal:	Normal
Rectum:	Normal
Sigmoid Colon:	sessile polyp1cm,NICE2
Descending Colon:	Normal
Splenic flexure:	Normal
Transverse Colon:	Normal
Hepatic flexure:	Normal
Ascending Colon:	Normal
Appendiceal Orifice:	Normal
Cecum:	Normal
Terminal ileum:	N/A

POST-DIAGNOSTIC

K635 Colonic polyp

PROCEDURE

Adrenalin injection 1 ml. Hemoclip 1 pcs. 4542

Polypectomy

SPECIMEN : sigmoid polyp 1 Bottle

COMPLICATION : None Complication

ESTIMATED BLOOD LOSS : N/A

BLOOD TRANSFUSION : N/A

PLAN : N/A



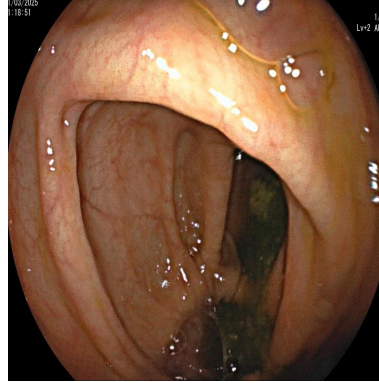

[1]



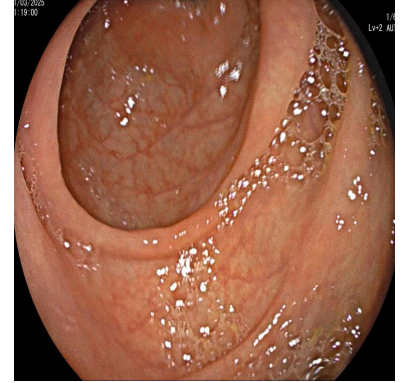

[2]



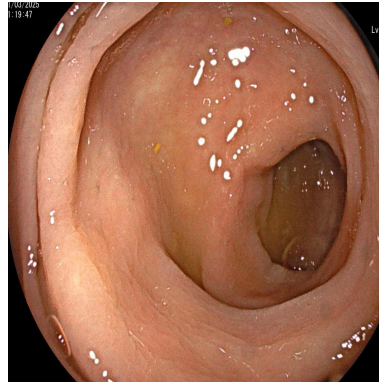

[3]



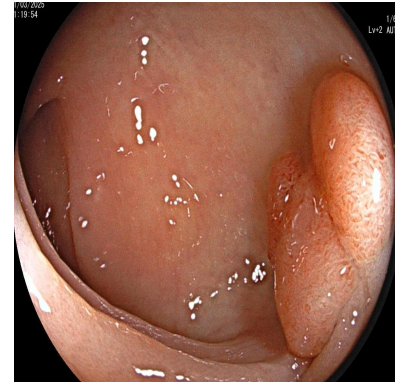

[4]



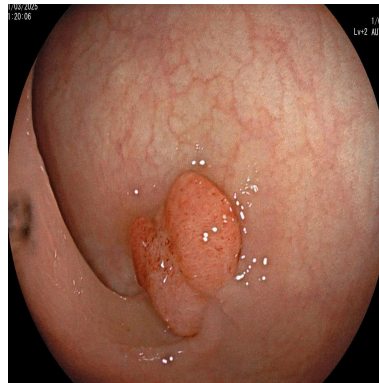

[5]



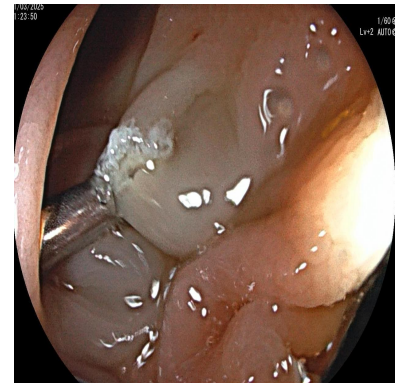

[6]



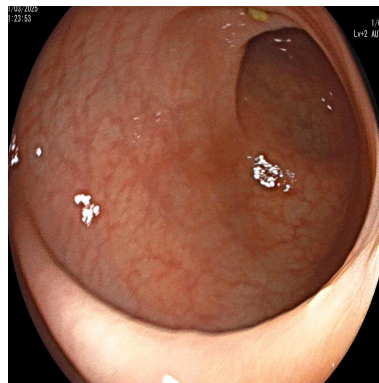

[7]

Signature

พญ.อุมาพร สีหะวงษ์

Reported by EndoCAPTURE