



โรงพยาบาลเชียงใหม่

427 หมู่ 2 ตำบล เชียงคาน อำเภอ
เชียงคาน เลย 42110

HN : 6800955

Name : นายสามารถ วันทองสงค์

Age : 01-01-1964 (61 ปี)

Operation Date : 21-03-2568 10:09:41

Treatment Coverage :

AN :

Gender: Male

Location :

โครงการคัดกรองมะเร็งลำไส้

(Colonoscopy Screening)

Screening Report (Colonoscopy)

ENDOSCOPIST

นพ.กิตติธิษ เต็มรัญญ์

ASSISTANTS

N/A

ATTENDENT

PATIENT IN: 10:09:41

OPERATION TIME : 10:09:41 - 10:20:43 (11
Minutes)

WITHDRAWAL TIME : 10:20:44 - 10:20:43 (0
Minutes)

INSERTION TIME : 10:09:41 - 10:20:44 (11
Minutes)

PLACE :

ENDOSCOPE USED : medica SN 00000 [medica]

BRIEF HISTORY : FIT+

INDICATION : CRC screening

ANESTHESIA : IV sedation

MEDICATION : N/A

PRE-DIAGNOSTIC : FIT+

BOWEL PREPARATION : Good

TECHNIQUE : None

FINDINGS:

Anal canal:	Normal
Rectum:	Normal
Sigmoid Colon:	Normal
Descending Colon:	Normal
Splenic flexure:	Normal
Transverse Colon:	N/A
Hepatic flexure:	N/A
Ascending Colon:	N/A
Appendiceal Orifice:	N/A
Cecum:	N/A
Terminal ileum:	N/A

Incomplete colonoscopy due to difficult
angulation

POST-DIAGNOSTIC

Colonic polyp at Rectosigmoid colon

PROCEDURE

4523 Colonoscopy

Adrenalin injection 1 ml. 4542 Polypectomy

COMPLICATION : None Complication

ESTIMATED BLOOD LOSS : N/A

BLOOD TRANSFUSION : N/A

PLAN : N/A



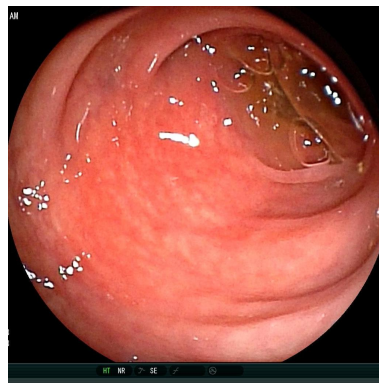

[1]



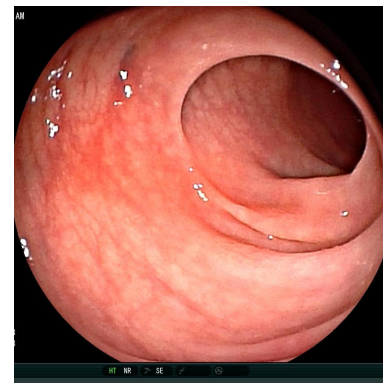

[2]



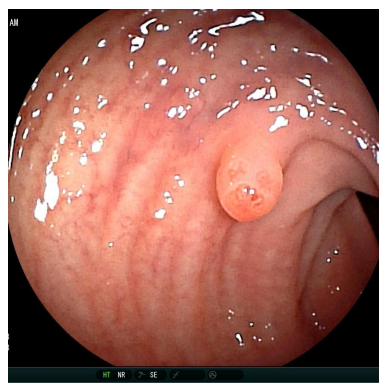

[3]



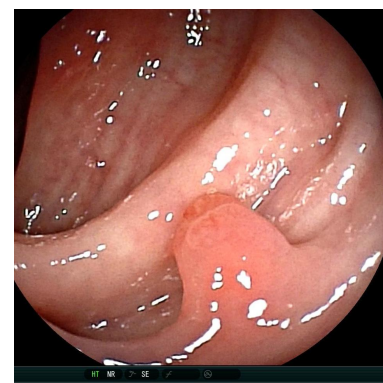

[4]



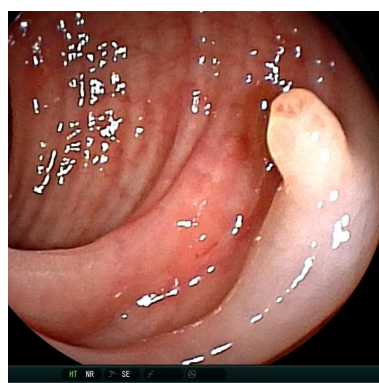

[5]



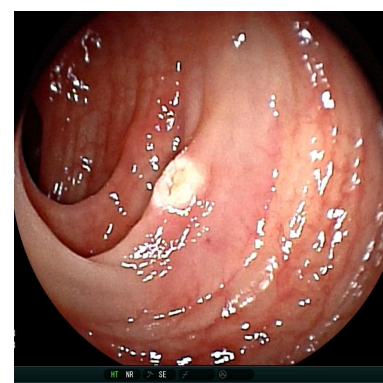

[6]



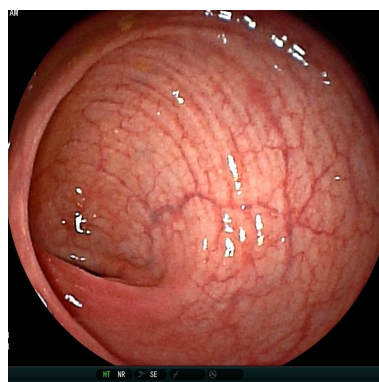

[7]



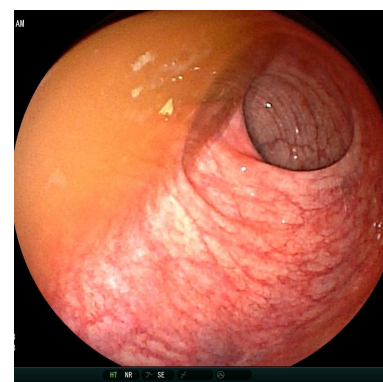

[8]

Signature

กิตติธิษ เต็มรัญญ์

นพ.กิตติธิษ เต็มรัญญ์

Reported by EndoCAPTURE