



โรงพยาบาลเชียงใหม่

427 หมู่ 2 ตำบล เชียงคาน อำเภอ
เชียงคาน เลข 42110

HN : 6800957

Name : นางบุญชู ไสภวัฒน์

Age : 01-01-1974 (51 ปี)

Operation Date : 21-03-2568 10:51:21

Treatment Coverage :

AN :

Gender: Female

Location :

โครงการคัดกรองมะเร็งลำไส้
(Colonoscopy Screening)

Screening Report (Colonoscopy)

ENDOSCOPIST

นพ.จักรวาล วิชาจารย์

ASSISTANTS

N/A

ATTENDENT

PATIENT IN: 10:51:21

OPERATION TIME : 10:51:21 - 10:55:38 (4 Minutes)

WITHDRAWAL TIME : - 10:55:38 (655 Minutes)

INSERTION TIME : 10:51:21 - 00000000 (651 Minutes)

PLACE : Station02

ENDOSCOPE USED : medica SN 00000 [medica]

BRIEF HISTORY : FIT +

INDICATION : CRC screening

ANESTHESIA : IV sedation

MEDICATION : N/A

PRE-DIAGNOSTIC :

BOWEL PREPARATION : Good

TECHNIQUE : None

FINDINGS:

Anal canal:	Normal
Rectum:	Normal
Sigmoid Colon:	Normal
Descending Colon:	Normal
Splenic flexure:	Normal
Transverse Colon:	Normal
Hepatic flexure:	Normal
Ascending Colon:	Normal
Appendiceal Orifice:	Normal
Cecum:	Normal
Terminal ileum:	Normal

POST-DIAGNOSTIC

Normal Colonoscopy

PROCEDURE

None Other Procedure

COMPLICATION : None Complication

ESTIMATED BLOOD LOSS : N/A

BLOOD TRANSFUSION : N/A

PLAN : N/A



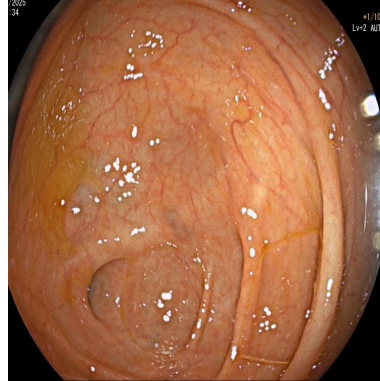

[1]



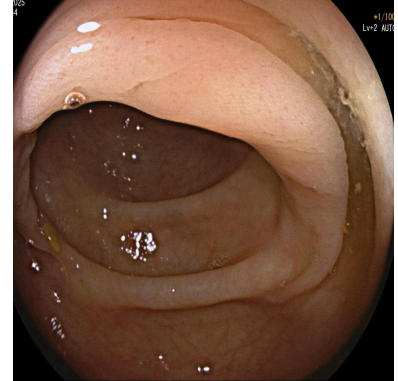

[2]



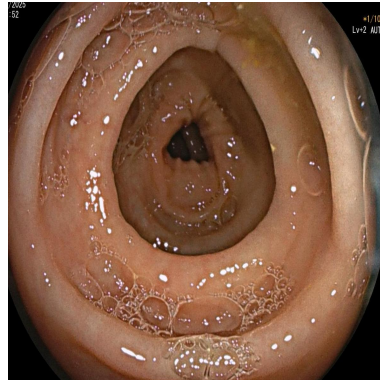

[3]



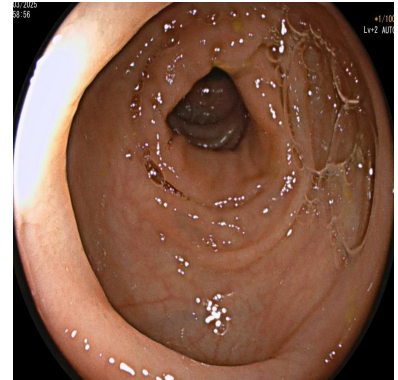

[4]



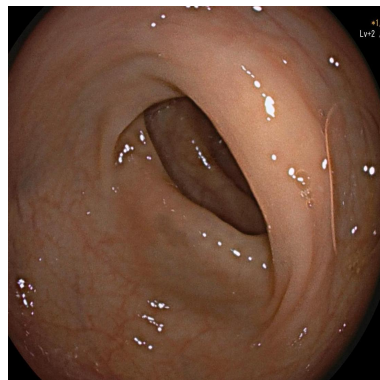

[5]



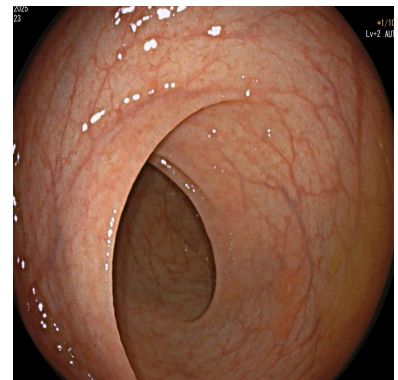

[6]

Signature _____ นพ.จักรวาล วิชาจารย์

Reported by EndoCAPTURE