



โรงพยาบาลเชียงใหม่

427 หมู่ 2 ตำบล เชียงคาน อำเภอ  
เชียงคาน เลข 42110

HN : 6800957

Name : นางบุญชู ไสภวัฒน์

Age : 01-01-1974 ( 51 ปี )

Operation Date : 21-03-2568 10:51:21

Treatment Coverage :

AN :

Gender: Female

Location :

โครงการคัดกรองมะเร็งลำไส้  
(Colonoscopy Screening)

Screening Report (Colonoscopy)

#### ENDOSCOPIST

นพ.จักรวาล วิชาจารย์

#### ASSISTANTS

N/A

#### ATTENDENT

PATIENT IN: 10:51:21

OPERATION TIME : 10:51:21 - 10:55:38 ( 4 Minutes )

WITHDRAWAL TIME : - 10:55:38 (655 Minutes)

INSERTION TIME : 10:51:21 - 00000000 ( 651 Minutes )

PLACE : Station02

ENDOSCOPE USED : medica SN 00000 [medica]

BRIEF HISTORY : FIT +

INDICATION : CRC screening

ANESTHESIA : IV sedation

MEDICATION : N/A

PRE-DIAGNOSTIC :

BOWEL PREPARATION : Good

TECHNIQUE : None

#### FINDINGS:

|                      |        |
|----------------------|--------|
| Anal canal:          | Normal |
| Rectum:              | Normal |
| Sigmoid Colon:       | Normal |
| Descending Colon:    | Normal |
| Splenic flexure:     | Normal |
| Transverse Colon:    | Normal |
| Hepatic flexure:     | Normal |
| Ascending Colon:     | Normal |
| Appendiceal Orifice: | Normal |
| Cecum:               | Normal |
| Terminal ileum:      | Normal |

#### POST-DIAGNOSTIC

Normal Colonoscopy

#### PROCEDURE

None Other Procedure

COMPLICATION : None Complication

ESTIMATED BLOOD LOSS : N/A

BLOOD TRANSFUSION : N/A

PLAN : N/A



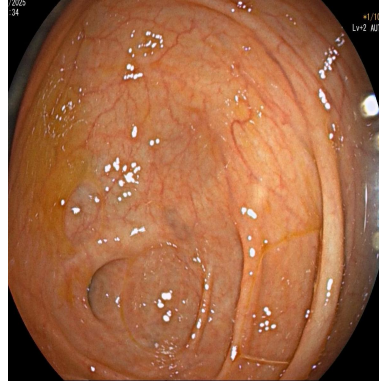

[1]



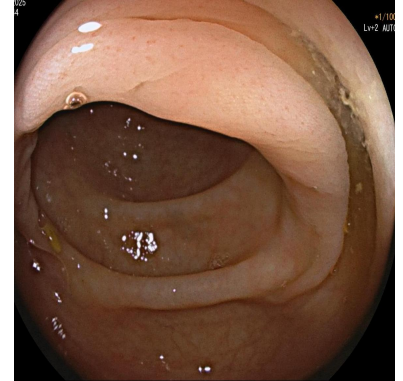

[2]



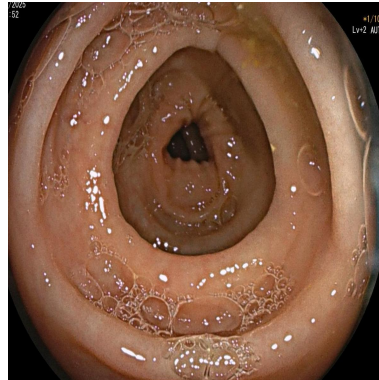

[3]



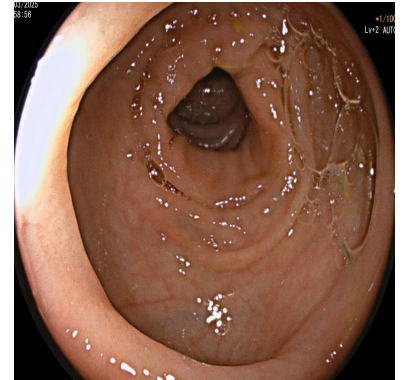

[4]



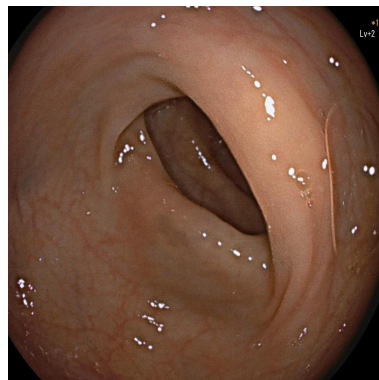

[5]



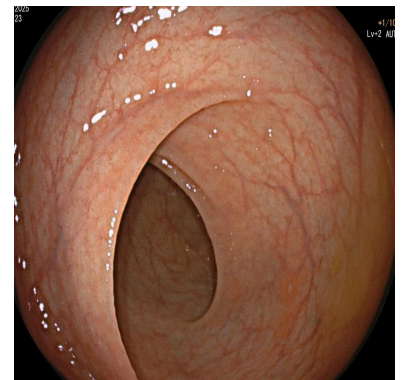

[6]

Signature

จักรวาล

นพ.จักรวาล วิชาจารย์

Reported by EndoCAPTURE