



โรงพยาบาลเชียงใหม่

427 หมู่ 2 ตำบล เชียงคน อำเภ  
เชียงคน เลข 42110

HN : 6800959

Name : นางคำแพง ไสประดิษฐ์

Age : 01-01-1961 ( 64 ปี )

Operation Date : 21-03-2568 10:01:51

Treatment Coverage :

AN :

Gender: Female

Location :

โครงการคัดกรองมะเร็งลำไส้

(Colonoscopy Screening)

Screening Report (Colonoscopy)

#### ENDOSCOPIST

พญ.อุมาพร สีหะวงษ์

#### ASSISTANTS

N/A

#### ATTENDENT

พญ.อุมาพร สีหะวงษ์

PATIENT IN: 10:01:51

OPERATION TIME : 10:01:51 - 10:05:18 ( 3 Minutes )

WITHDRAWAL TIME : - 10:05:18 (605 Minutes)

INSERTION TIME : 10:01:51 - 00000000 ( 601 Minutes )

PLACE :

ENDOSCOPE USED : medica SN 00000 [medica]

BRIEF HISTORY :

INDICATION : CRC screening

ANESTHESIA : IV sedation

MEDICATION : N/A

BOWEL PREPARATION : Good

TECHNIQUE : None

FINDINGS:

|                      |            |
|----------------------|------------|
| Anal canal:          | hemorrhoid |
| Rectum:              | Normal     |
| Sigmoid Colon:       | Normal     |
| Descending Colon:    | Normal     |
| Splenic flexure:     | Normal     |
| Transverse Colon:    | Normal     |
| Hepatic flexure:     | Normal     |
| Ascending Colon:     | Normal     |
| Appendiceal Orifice: | Normal     |
| Cecum:               | Normal     |
| Terminal ileum:      | N/A        |

POST-DIAGNOSTIC

I841 External hemorrhoids without complication

PROCEDURE

4523 Colonoscopy

COMPLICATION : None Complication

ESTIMATED BLOOD LOSS : N/A

BLOOD TRANSFUSION : N/A

PLAN : N/A



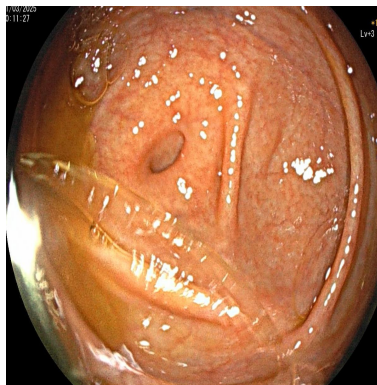

[1]



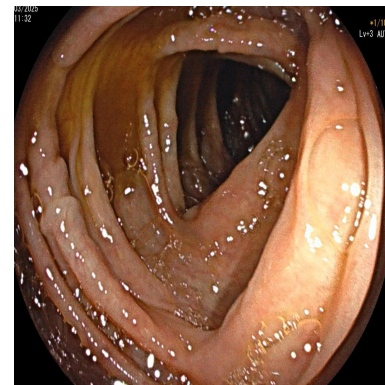

[2]



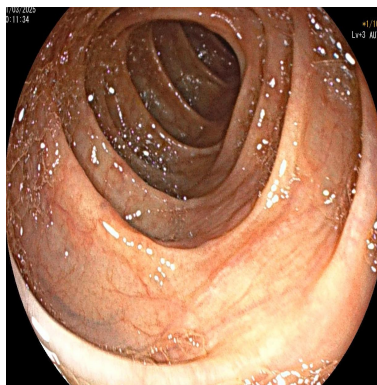

[3]



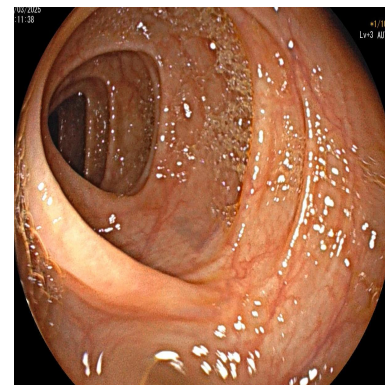

[4]



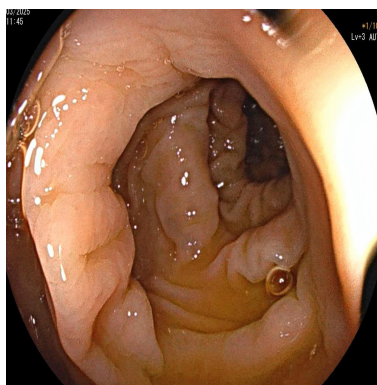

[5]



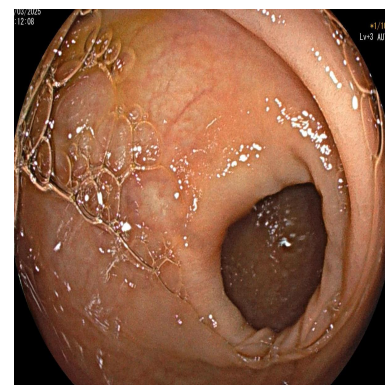

[6]



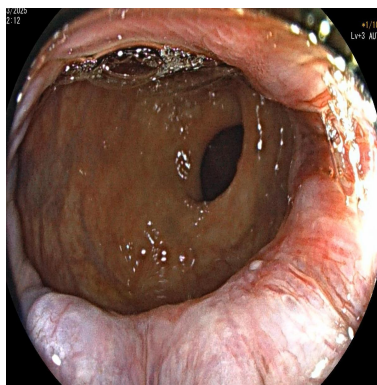

[7]

Signature \_\_\_\_\_ พญ.อุมาพร สีหะวงษ์

Reported by EndoCAPTURE