



โรงพยาบาลเชียงใหม่

427 หมู่ 2 ตำบล เชียงคาน อำเภอ  
เชียงคาน เลย 42110

HN : 6800961

Name : นายประมวน ยอดยิ่ง

Age : 01-01-1975 ( 50 ปี )

Operation Date : 21-03-2568 09:39:37

Treatment Coverage :

AN :

Gender: Male

Location :

โครงการคัดกรองมะเร็งลำไส้  
(Colonoscopy Screening)

Screening Report (Colonoscopy)

#### ENDOSCOPIST

พญ.อุมาพร สีหะวงษ์

#### ASSISTANTS

N/A

#### ATTENDENT

พญ.อุมาพร สีหะวงษ์

PATIENT IN: 09:39:37

OPERATION TIME : 09:39:37 - 09:54:41 ( 15  
Minutes )

WITHDRAWAL TIME : - 09:54:41 (594 Minutes)

INSERTION TIME : 09:39:37 - 00000000 ( 579  
Minutes )

PLACE :

ENDOSCOPE USED : medica SN 00000 [medica]

BRIEF HISTORY :

INDICATION : CRC screening

ANESTHESIA : IV sedation

MEDICATION : N/A

BOWEL PREPARATION : Excellent

TECHNIQUE : None

FINDINGS:

Anal canal: Normal

Rectum: Normal

Sigmoid Colon: Normal

Descending Colon: polyp1.5cm,NICE2

Splenic flexure: Normal

Transverse Colon: Normal

Hepatic flexure: Normal

Ascending Colon: Normal

Appendiceal Orifice: Normal

Cecum: Normal

Terminal ileum: N/A

POST-DIAGNOSTIC

K635 Colonic polyp

PROCEDURE

Hemoclip 1 pcs. 4542 Polypectomy

SPECIMEN : left side colon polyp 1 Bottle

COMPLICATION : None Complication

ESTIMATED BLOOD LOSS : N/A

BLOOD TRANSFUSION : N/A

PLAN : N/A



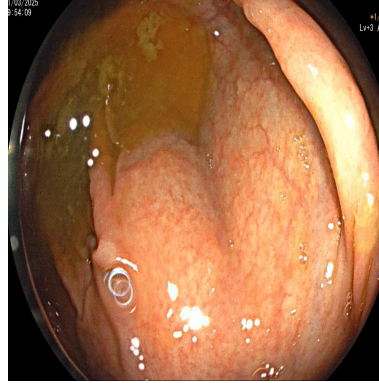

[1]



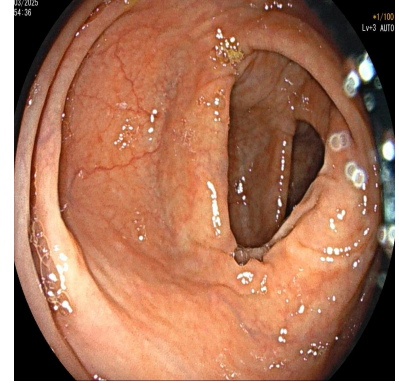

[2]



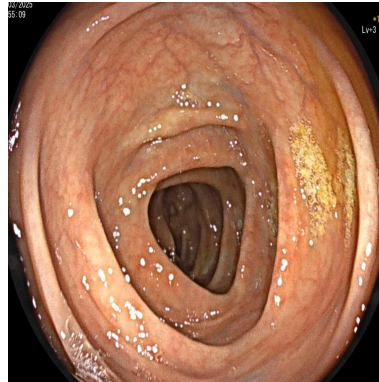

[3]



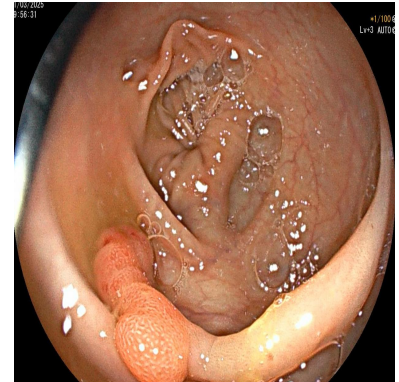

[4]



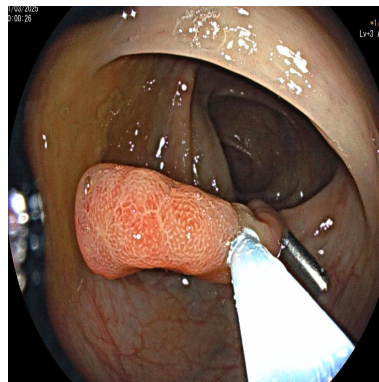

[5]



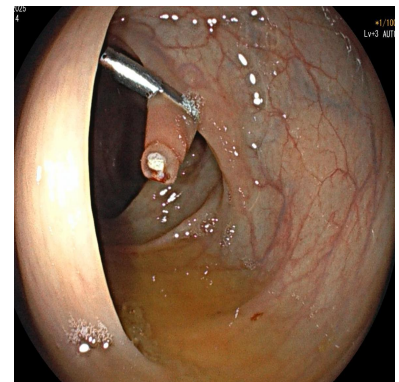

[6]

Signature

พญ.อุมาพร สีหะวงษ์

Reported by EndoCAPTURE