



โรงพยาบาลเชียงใหม่

427 หมู่ 2 ตำบล เชียงคาน อำเภอ
เชียงคาน เลย 42110

HN : 6800962

Name : นายคำเพย สุรษา

Age : 01-01-1959 (66 ปี)

Operation Date : 21-03-2568 11:10:04

Treatment Coverage :

AN :

Gender: Male

Location :

โครงการคัดกรองมะเร็งลำไส้

(Colonoscopy Screening)

Screening Report (Colonoscopy)

ENDOSCOPIST

พว.จักรวาล วิชาจารย์

ASSISTANTS

N/A

ATTENDENT

PATIENT IN: 11:10:04

OPERATION TIME : 11:10:04 - 11:17:42 (7 Minutes)

WITHDRAWAL TIME : - 11:17:42 (677 Minutes)

INSERTION TIME : 11:10:04 - 00000000 (670 Minutes)

PLACE : Station02

ENDOSCOPE USED : medica SN 00000 [medica]

BRIEF HISTORY : FIT +

INDICATION : CRC screening

ANESTHESIA : IV sedation

MEDICATION : N/A

PRE-DIAGNOSTIC :

BOWEL PREPARATION : Fair

TECHNIQUE : None

FINDINGS:

Anal canal:

Normal

Rectum:

Normal

Sigmoid Colon:

diverticulosis

Descending Colon:

diverticulosis

Splenic flexure:

diverticulosis

Transverse Colon:

diverticulosis

Hepatic flexure:

diverticulosis

Ascending Colon:

diverticulosis

Appendiceal Orifice:

Normal

Cecum:

Normal

Terminal ileum:

Normal

POST-DIAGNOSTIC

colonic diverticulosis

PROCEDURE

4523 Colonoscopy

COMPLICATION : None Complication

ESTIMATED BLOOD LOSS : N/A

BLOOD TRANSFUSION : N/A

PLAN : N/A



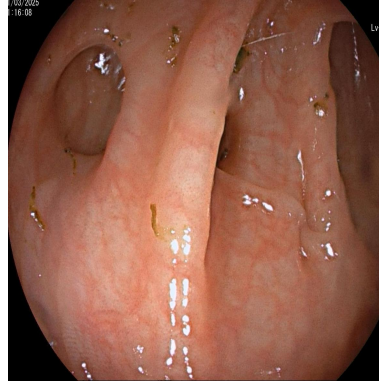

[1]



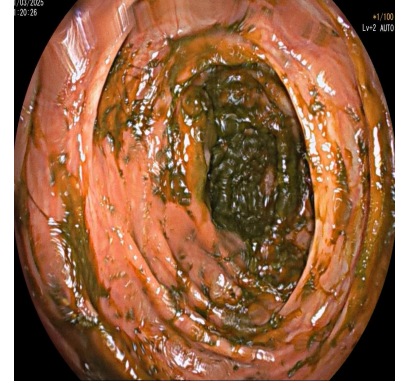

[2]



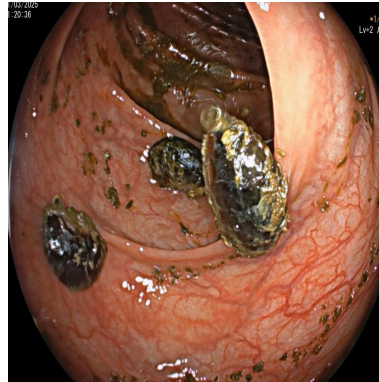

[3]



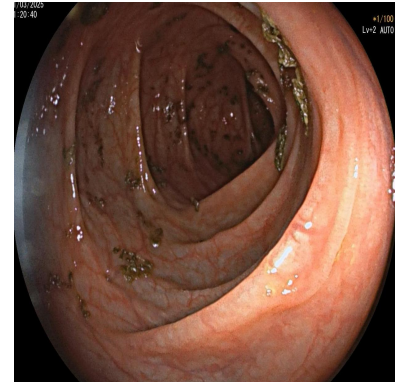

[4]



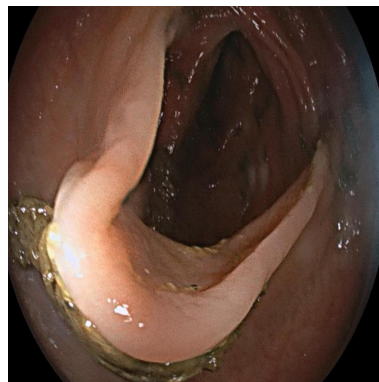

[5]



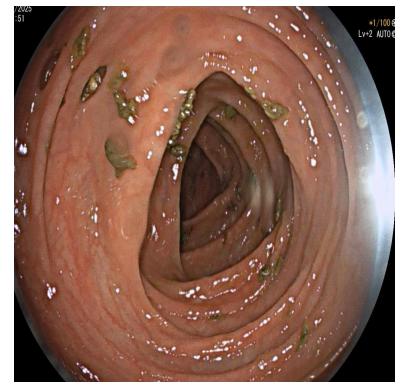

[6]



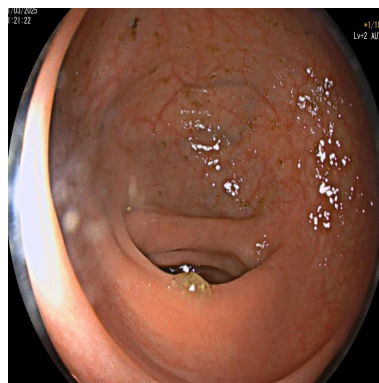

[7]



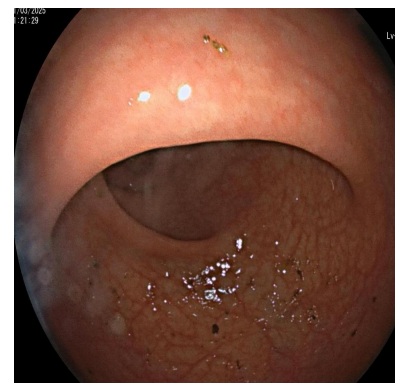

[8]

Signature

จักรวาล

พว.จักรวาล วิชาจารย์

Reported by EndoCAPTURE