



โรงพยาบาลเชียงใหม่

427 หมู่ 2 ตำบล เชียงคาน อำเภอ
เชียงคาน เลย 42110

HN : 6800963

Name : นายสนับ บรเทาญาติ

Age : 01-01-1957 (68 ปี)

Operation Date : 21-03-2568 14:12:16

Treatment Coverage :

AN :

Gender: Male

Location :

โครงการคัดกรองมะเร็งลำไส้

(Colonoscopy Screening)

Screening Report (Colonoscopy)

ENDOSCOPIST

นพ.ชอศักดิ์ เสาร์โส

ASSISTANTS

N/A

ATTENDENT

PATIENT IN: 14:12:16

OPERATION TIME : 14:12:16 - 14:45:13 (32
Minutes)

WITHDRAWAL TIME : - 14:45:13 (885 Minutes)

INSERTION TIME : 14:12:16 - 00000000 (852
Minutes)

PLACE :

ENDOSCOPE USED : medica SN 00000 [medica]

BRIEF HISTORY : Fit test positive

INDICATION : CRC screening

ANESTHESIA : IV sedation

MEDICATION : N/A

PRE-DIAGNOSTIC : Fit test positive

BOWEL PREPARATION : Good

TECHNIQUE : None

FINDINGS:

Anal canal:

Normal

Rectum:

Normal

Sigmoid Colon:

Polyp 5 mm at sigmoid
colon 15 cm from AV >
polypectomy > polyp loss

Descending Colon:

Normal

Splenic flexure:

Normal

Transverse Colon:

Polyp 3 mm at sigmoid
colon 50 cm from AV >
polypectomy

Hepatic flexure:

Normal

Ascending Colon:

Polyp 3 mm at sigmoid
colon 60 cm from AV >
polypectomy

Appendiceal Orifice:

Normal

Cecum:

Normal

Terminal ileum:

Normal

POST-DIAGNOSTIC

K635 Colonic polyp

PROCEDURE

4523 Colonoscopy

4542 Polypectomy

Hemoclip 1 pcs.

COMPLICATION : None Complication

ESTIMATED BLOOD LOSS : N/A

BLOOD TRANSFUSION : N/A

PLAN : N/A



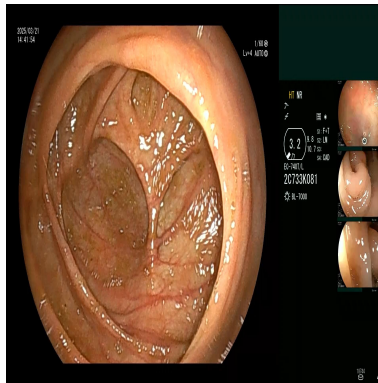

[1]



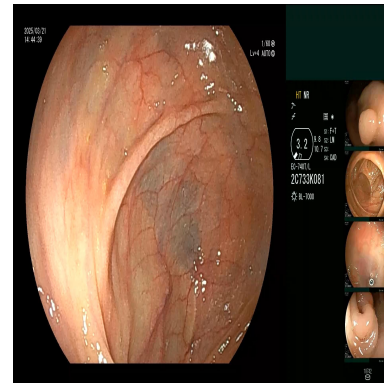

[2]



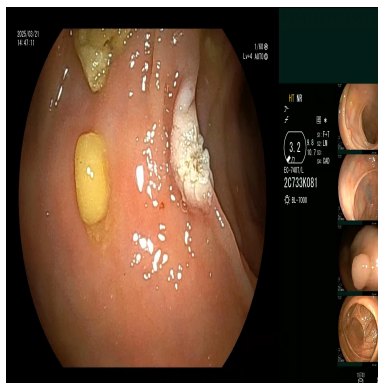

[3]



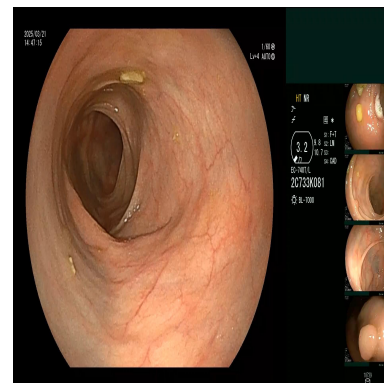

[4]



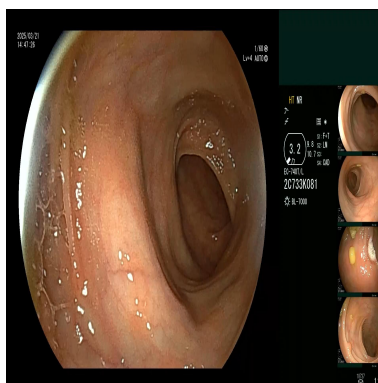

[5]



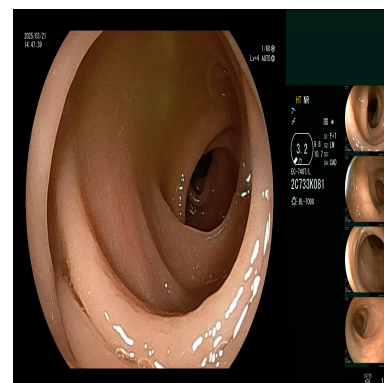

[6]



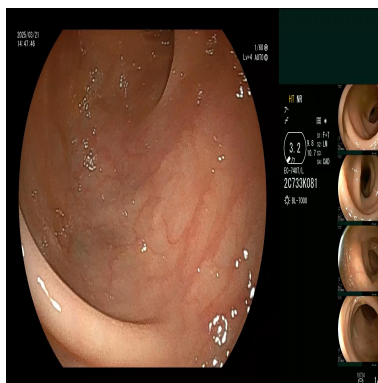

[7]



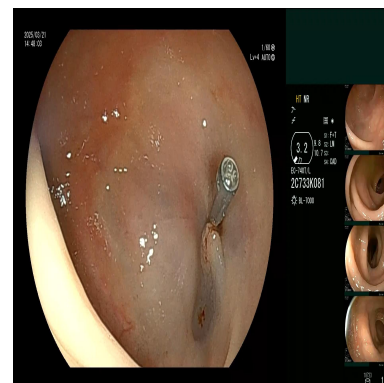

[8]

Signature _____ นพ.ชอศักดิ์ เสาร์โส

Reported by EndoCAPTURE