



โรงพยาบาลเชียงใหม่

427 หมู่ 2 ตำบล เชียงคาน อำเภอ
เชียงคาน เลย 42110

HN : 6800967

Name : นายล่อง แสนคำเอื้อง

Age : 01-01-1956 (69 ปี)

Operation Date : 21-03-2568 13:40:55

Treatment Coverage :

AN :

Gender: Male

Location :

โครงการคัดกรองมะเร็งลำไส้

(Colonoscopy Screening)

Screening Report (Colonoscopy)

ENDOSCOPIST

พญ.อุมาพร สีหะวงษ์

ASSISTANTS

N/A

ATTENDENT

PATIENT IN: 13:40:55

OPERATION TIME : 13:40:55 - 13:57:27 (16
Minutes)

WITHDRAWAL TIME : 13:57:27 - 13:57:27 (0
Minutes)

INSERTION TIME : 13:40:55 - 13:57:27 (16
Minutes)

PLACE :

ENDOSCOPE USED : medica SN 00000 [medica]

BRIEF HISTORY : FIT+

INDICATION : CRC screening

ANESTHESIA : IV sedation

MEDICATION : N/A

PRE-DIAGNOSTIC : FIT+

BOWEL PREPARATION : Excellent

TECHNIQUE : None

FINDINGS:

Anal canal:

Normal

Rectum:

Sessile polyps NICE 2, size
10 mm at upper rectum

Sigmoid Colon:

Normal

Descending Colon:

Normal

Splenic flexure:

Normal

Transverse Colon:

Normal

Hepatic flexure:

Normal

Ascending Colon:

Normal

Appendiceal Orifice:

Normal

Cecum:

Sessile polyps NICE 2, size
8 mm at cecum

Terminal ileum:

N/A

POST-DIAGNOSTIC

Colonic polyp at cecum

Rectal polyp at upper rectum

PROCEDURE

4523 Colonoscopy

Polypectomy at Cecum and Upper rectum

Hemoclip 1 pcs.

COMPLICATION : None Complication

ESTIMATED BLOOD LOSS : N/A

BLOOD TRANSFUSION : N/A

PLAN : N/A



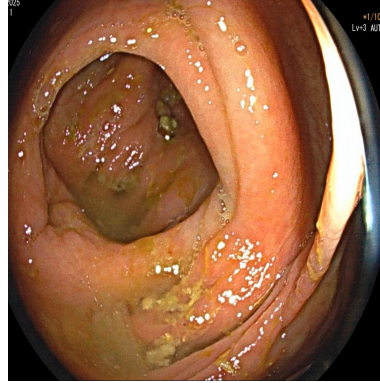

[1]



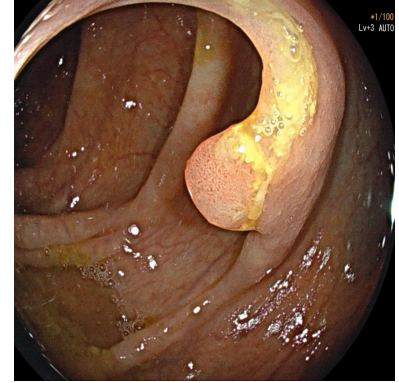

[2]



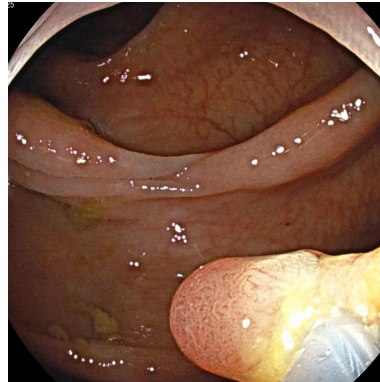

[3]



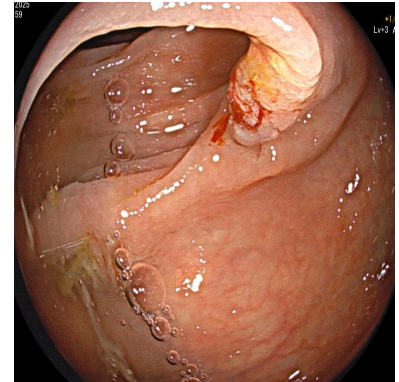

[4]



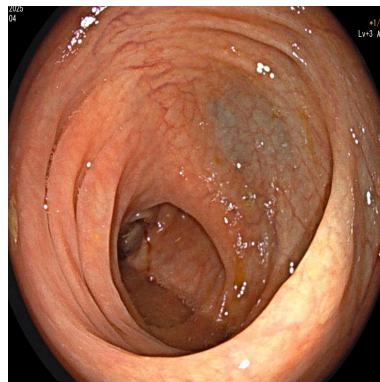

[5]



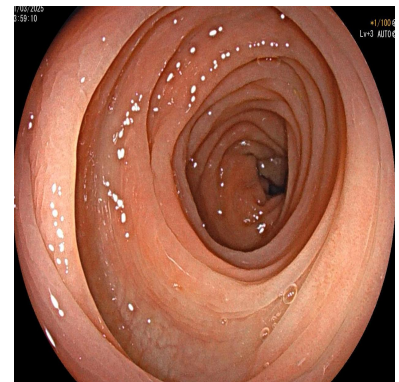

[6]



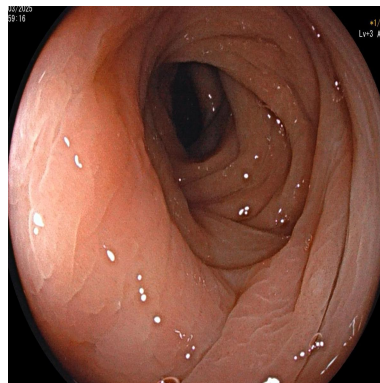

[7]



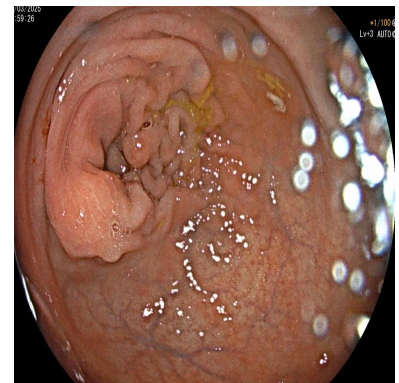

[8]

Signature

พญ.อุมาพร สีหะวงษ์

Reported by EndoCAPTURE



โรงพยาบาลเชียงใหม่

427 หมู่ 2 ตำบล เชียงคาน อำเภอ
เชียงคาน เลข 42110

HN : 6800967

Name : นายล่อง แสนคำเอื้อง

Age : 01-01-1956 (69 ปี)

Operation Date : 21-03-2568 13:40:55

Treatment Coverage :

AN :

Gender: Male

Location :

โครงการคัดกรองมะเร็งลำไส้
(Colonoscopy Screening)
Screening Report (Colonoscopy)



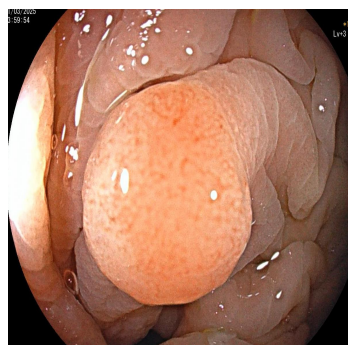

[9]



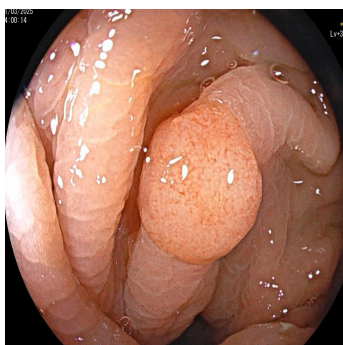

[10]



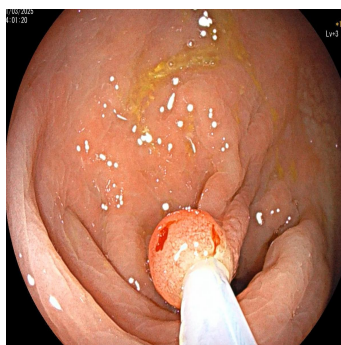

[11]



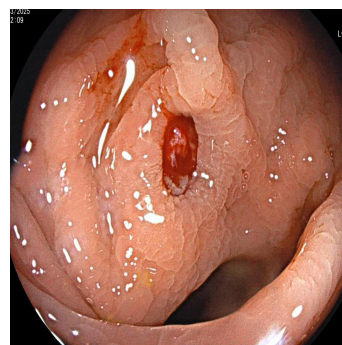

[12]



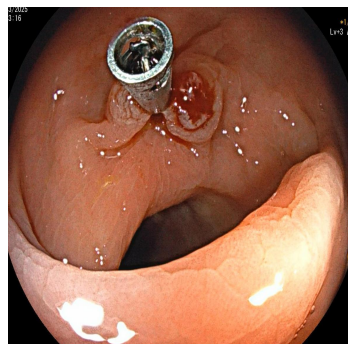

[13]



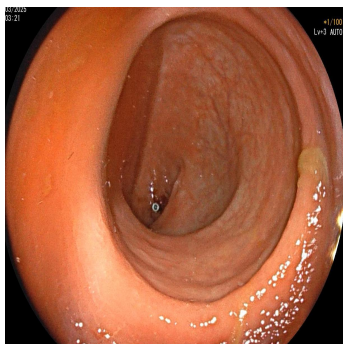

[14]

Signature

พญ.อุมาพร สืหะวงษ์

Reported by EndoCAPTURE