



โรงพยาบาลเชียงใหม่

427 หมู่ 2 ตำบล เชียงคาน อำเภอ
เชียงคาน เลข 42110

HN : 6800970

Name : นางสวิน อ่อนวาด

Age : 01-01-1956 (69 ปี)

Operation Date : 21-03-2568 14:29:00

Treatment Coverage :

AN :

Gender: Female

Location :

โครงการคัดกรองมะเร็งลำไส้
(Colonoscopy Screening)

Screening Report (Colonoscopy)

ENDOSCOPIST

พญ.อุมาพร สีหะวงษ์

ASSISTANTS

N/A

ATTENDENT

PATIENT IN: 14:29:00

OPERATION TIME : 14:29:00 - 14:43:56 (14
Minutes)

WITHDRAWAL TIME : 14:43:55 - 14:43:56 (0
Minutes)

INSERTION TIME : 14:29:00 - 14:43:55 (14
Minutes)

PLACE :

ENDOSCOPE USED : medica SN 00000 [medica]

BRIEF HISTORY : FIT+

INDICATION : CRC screening

ANESTHESIA : IV sedation

MEDICATION : N/A

PRE-DIAGNOSTIC : FIT+

BOWEL PREPARATION : Good

TECHNIQUE : None

FINDINGS:

Anal canal:	Normal
Rectum:	Normal
Sigmoid Colon:	Normal
Descending Colon:	Pedunculated polyp size 7 mm at Descending colon
Splenic flexure:	Normal
Transverse Colon:	Normal
Hepatic flexure:	Normal
Ascending Colon:	Normal
Appendiceal Orifice:	Normal
Cecum:	Normal
Terminal ileum:	N/A

POST-DIAGNOSTIC

Colonic polyp at Descending colon

PROCEDURE

4523 Colonoscopy

4542 Polypectomy

COMPLICATION : None Complication

ESTIMATED BLOOD LOSS : N/A

BLOOD TRANSFUSION : N/A

PLAN : N/A



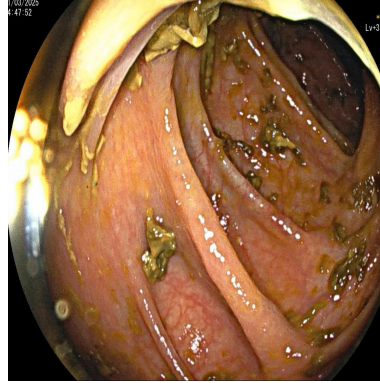

[1]



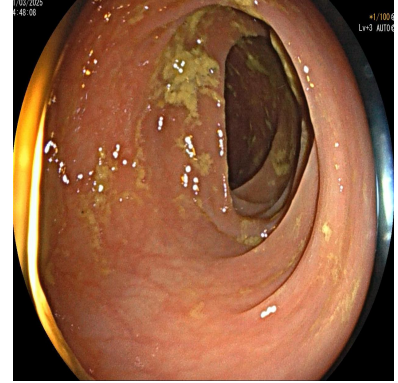

[2]



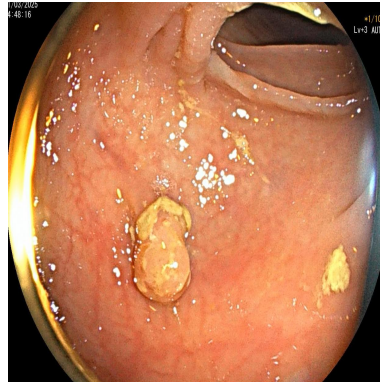

[3]



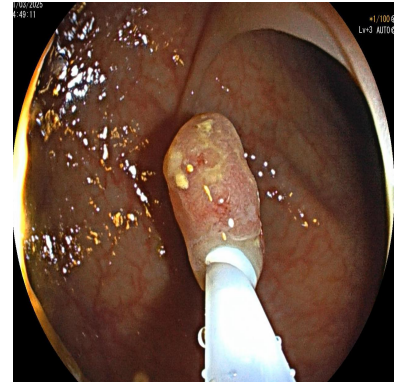

[4]



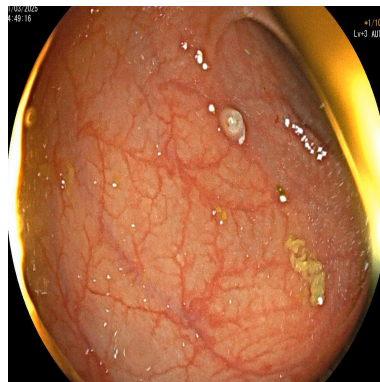

[5]



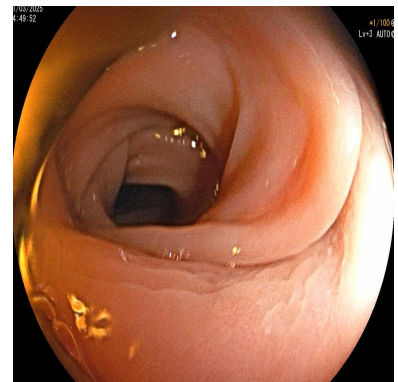

[6]



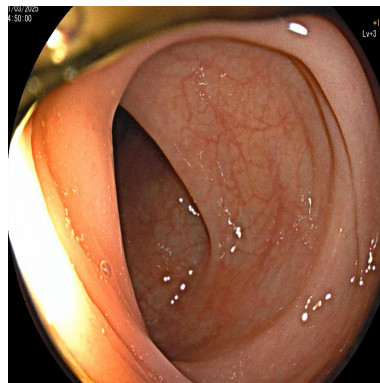

[7]



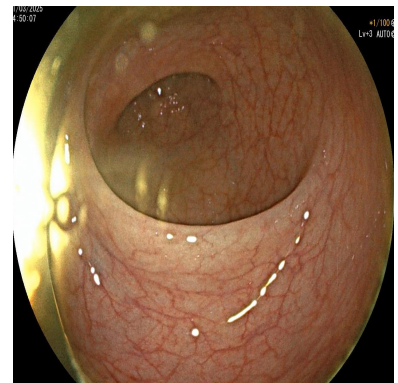

[8]

Signature _____ พญ.อุมาพร สีหะวงษ์

Reported by EndoCAPTURE