



โรงพยาบาลเชียงใหม่

427 หมู่ 2 ตำบล เชียงคาน อำเภอ
เชียงคาน เลย 42110

HN : 6800977

Name : นายแสงจันทร์ ไชยะปะ

Age : 01-01-1957 (68 ปี)

Operation Date : 21-03-2568 16:27:24

Treatment Coverage :

AN :

Gender: Male

Location :

โครงการคัดกรองมะเร็งลำไส้

(Colonoscopy Screening)

Screening Report (Colonoscopy)

ENDOSCOPIST

พญ.อุมาพร สีหะวงษ์

ASSISTANTS

N/A

ATTENDENT

PATIENT IN: 16:27:24

OPERATION TIME : 16:27:24 - 16:58:17 (30
Minutes)

WITHDRAWAL TIME : - 16:58:17 (1018 Minutes)

INSERTION TIME : 16:27:24 - 00000000 (987
Minutes)

PLACE : Station 1

ENDOSCOPE USED : medica SN 00000 [medica]

BRIEF HISTORY : FIT+

INDICATION : CRC screening

ANESTHESIA : IV sedation

MEDICATION : N/A

PRE-DIAGNOSTIC : FIT+

BOWEL PREPARATION : Good

TECHNIQUE : None

FINDINGS:

Anal canal:

Normal

Rectum:

Sessile polyp NICE 1, Size
7 mm at Middle rectum

Sigmoid Colon:

Sessile polyp x 2 NICE 1,
Size 15 mm and 10 mm at
Sigmoid colon (30 cm
from anal verge)

Descending Colon:

Normal

Splenic flexure:

Normal

Transverse Colon:

Normal

Hepatic flexure:

Normal

Ascending Colon:

Normal

Appendiceal Orifice:

Normal

Cecum:

Normal

Terminal ileum:

Normal

POST-DIAGNOSTIC

K635 Colonic polyp

PROCEDURE

4523 Colonoscopy

Adrenalin injection 2 ml. Polypectomy at
Sigmoid x II and Middle rectum x I

COMPLICATION : None Complication

ESTIMATED BLOOD LOSS : N/A

BLOOD TRANSFUSION : N/A

PLAN : N/A



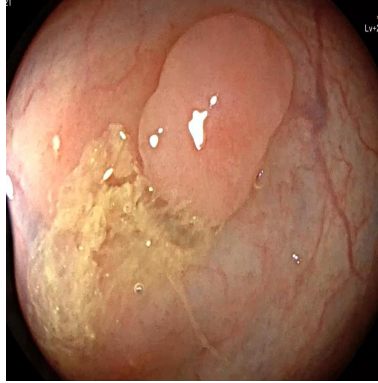

[1]



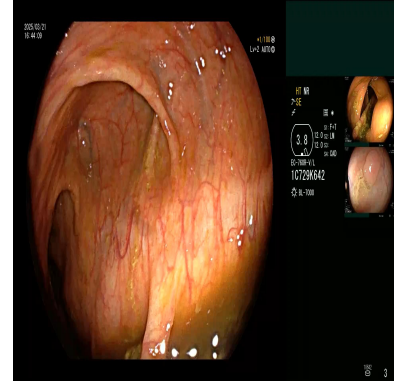

[2]



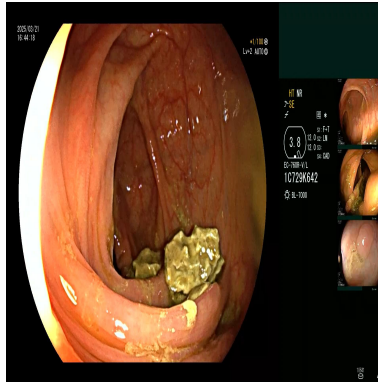

[3]



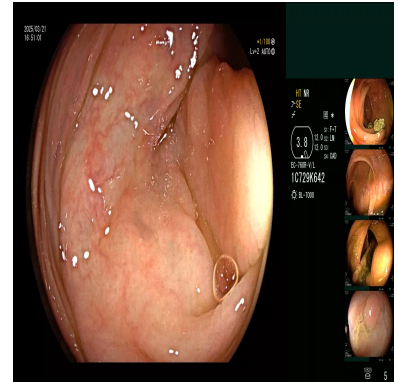

[4]



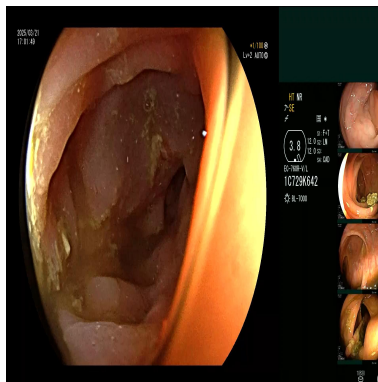

[5]



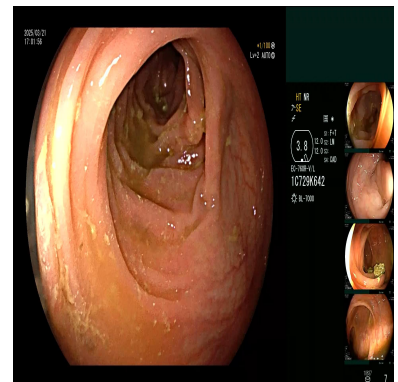

[6]



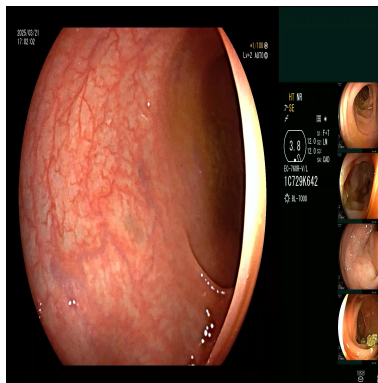

[7]



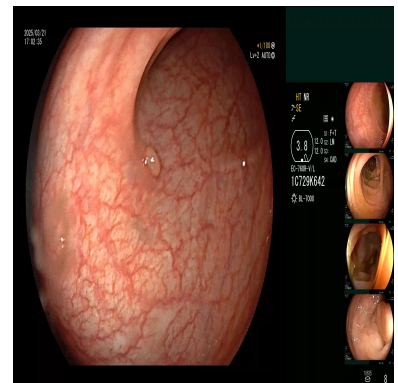

[8]

Signature _____ พญ.อุมาพร สีหะวงษ์

Reported by EndoCAPTURE



โรงพยาบาลเชียงใหม่

427 หมู่ 2 ตำบล เชียงคาน อำเภอ
เชียงคาน เลข 42110

HN : 6800977

Name : นายแสงจันทร์ โชยะปะ

Age : 01-01-1957 (68 ปี)

Operation Date : 21-03-2568 16:27:24

Treatment Coverage :

AN :

Gender: Male

Location :

โครงการคัดกรองมะเร็งลำไส้

(Colonoscopy Screening)

Screening Report (Colonoscopy)



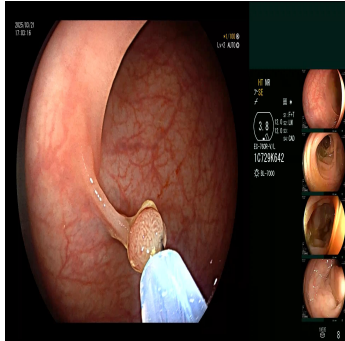

[9]



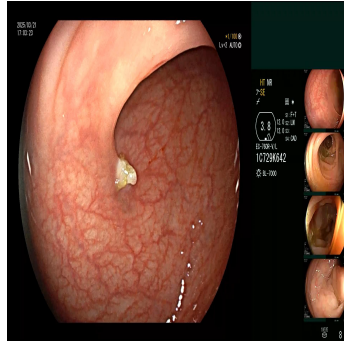

[10]



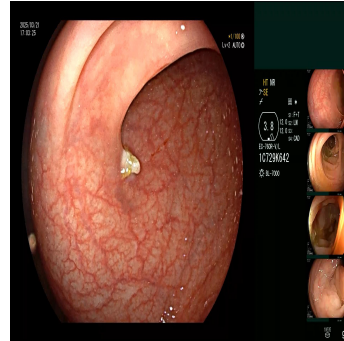

[11]



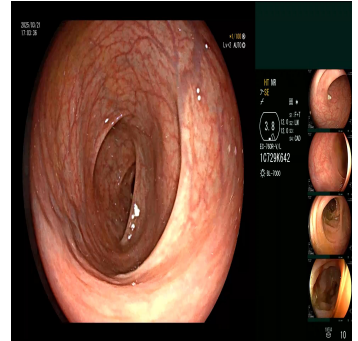

[12]



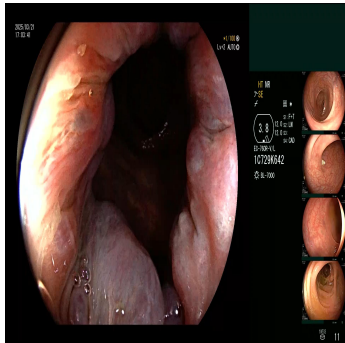

[13]

Signature _____ พญ.อนุพร สีหะวงษ์

Reported by EndoCAPTURE