



โรงพยาบาลเชียงใหม่

427 หมู่ 2 ตำบล เชียงคาน อำเภอ
เชียงคาน เลข 42110

HN : 6800982

Name : นายวิเชียร อองภา

Age : 01-01-1956 (69 ปี)

Operation Date : 21-03-2568 11:14:29

Treatment Coverage :

AN :

Gender: Male

Location :

โครงการคัดกรองมะเร็งลำไส้

(Colonoscopy Screening)

Screening Report (Colonoscopy)

ENDOSCOPIST

นพ.ชอศักดิ์ เสาร์โส

ASSISTANTS

N/A

ATTENDENT

PATIENT IN: 11:14:29

OPERATION TIME : 11:14:29 - 11:56:21 (41
Minutes)

WITHDRAWAL TIME : - 11:56:21 (716 Minutes)

INSERTION TIME : 11:14:29 - 00000000 (674
Minutes)

PLACE :

ENDOSCOPE USED : medica SN 00000 [medica]

BRIEF HISTORY : Fit test positive

INDICATION : CRC screening

ANESTHESIA : IV sedation

MEDICATION : N/A

PRE-DIAGNOSTIC : Fit test positive

BOWEL PREPARATION : Good

TECHNIQUE : None

FINDINGS:

Anal canal:

Normal

Rectum:

Normal

Sigmoid Colon:

Pedunculate polyp size 2.5
cm 30 cm from AV, NICE2
> polypectomy

Descending Colon:

Pedunculate polyp size 2
cm 40 cm from AV, NICE2
> polypectomy

Splenic flexure:

Normal

Transverse Colon:

Normal

Hepatic flexure:

Sessile polyp size 5 mm, 3
mm and 3 mm 70 cm
from AV NICE2 >
polypectomy

Ascending Colon:

Normal

Appendiceal Orifice:

Normal

Cecum:

Normal

Terminal ileum:

Normal

POST-DIAGNOSTIC

K635 Colonic polyp

PROCEDURE

4523 Colonoscopy

4542 Polypectomy

Hemoclip 1 pcs.

COMPLICATION : None Complication

ESTIMATED BLOOD LOSS : N/A

BLOOD TRANSFUSION : N/A

PLAN : N/A



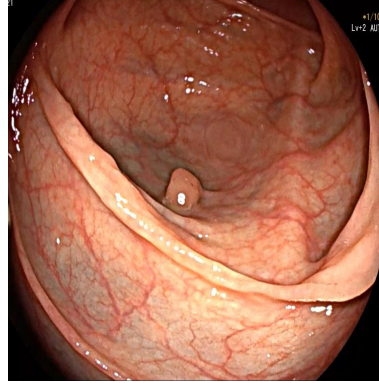

[1]



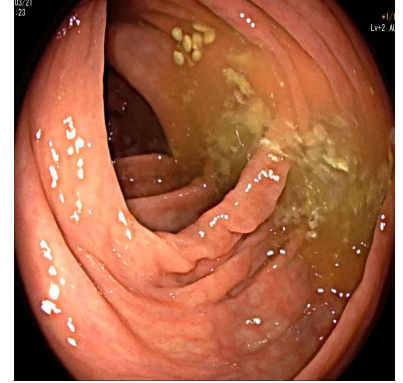

[2]



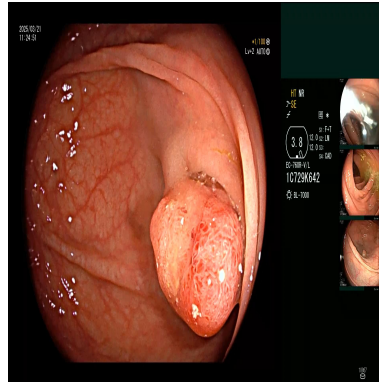

[3]



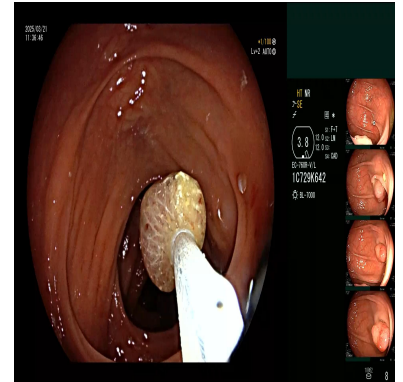

[4]



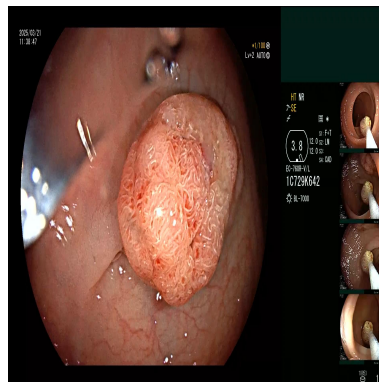

[5]



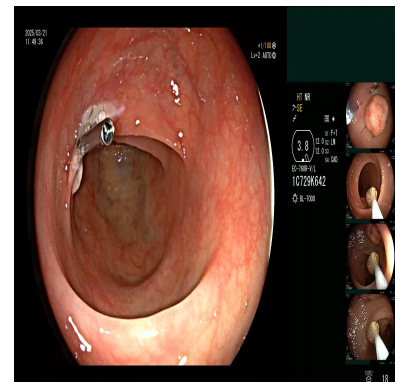

[6]



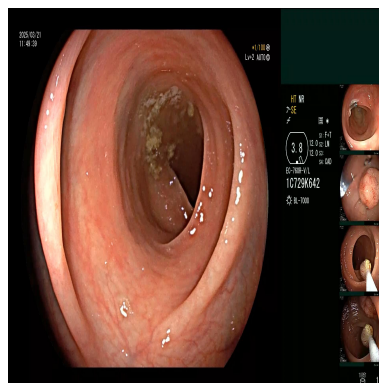

[7]



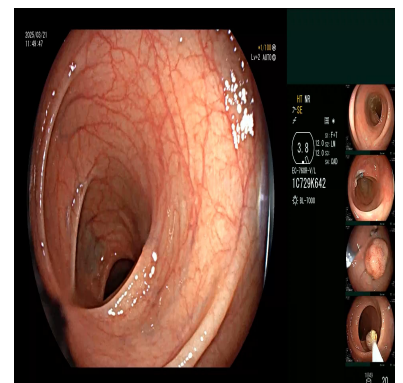

[8]

Signature

นพ.ชอศักดิ์ เสาร์โส

Reported by EndoCAPTURE