



โรงพยาบาลเชียงใหม่

427 หมู่ 2 ตำบล เชียงคน อำเภ
เชียงคน เลข 42110

HN : 6800988

Name : นางบุญมี ชนะภาลี

Age : 01-01-1959 (66 ปี)

Operation Date : 21-03-2568 13:56:46

Treatment Coverage :

AN :

Gender: Female

Location :

โครงการคัดกรองมะเร็งลำไส้
(Colonoscopy Screening)

Screening Report (Colonoscopy)

ENDOSCOPIST

นพ.ชอศักดิ์ เสาร์โส

ASSISTANTS

N/A

ATTENDENT

PATIENT IN: 13:56:46

OPERATION TIME : 13:56:46 - 14:08:55 (12
Minutes)

WITHDRAWAL TIME : - 14:08:55 (848 Minutes)

INSERTION TIME : 13:56:46 - 00000000 (836
Minutes)

PLACE :

ENDOSCOPE USED : medica SN 00000 [medica]

BRIEF HISTORY : Fit test positive

INDICATION : CRC screening

ANESTHESIA : IV sedation

MEDICATION : N/A

PRE-DIAGNOSTIC : Fit test positive

BOWEL PREPARATION : Good

TECHNIQUE : None

FINDINGS:

Anal canal:

Normal

Rectum:

Normal

Sigmoid Colon:

Normal

Descending Colon:

Normal

Splenic flexure:

Normal

Transverse Colon:

Normal

Hepatic flexure:

Normal

Ascending Colon:

Normal

Appendiceal Orifice:

Normal

Cecum:

Normal

Terminal ileum:

Normal

POST-DIAGNOSTIC

Normal Colonoscopy

PROCEDURE

4523 Colonoscopy

COMPLICATION : None Complication

ESTIMATED BLOOD LOSS : N/A

BLOOD TRANSFUSION : N/A

PLAN : N/A



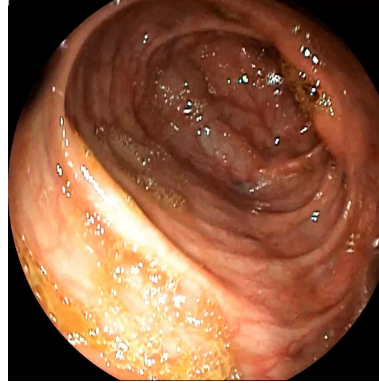

[1]



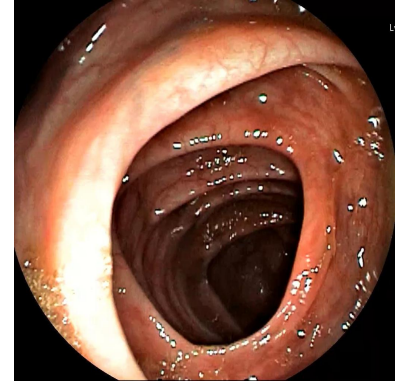

[2]



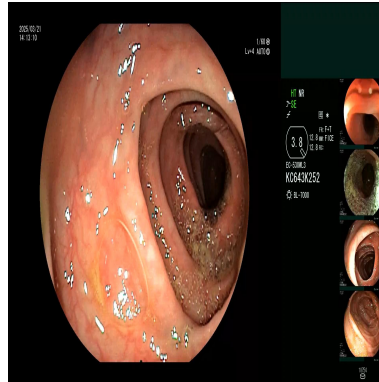

[3]



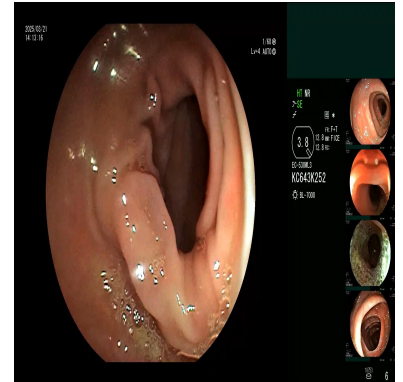

[4]



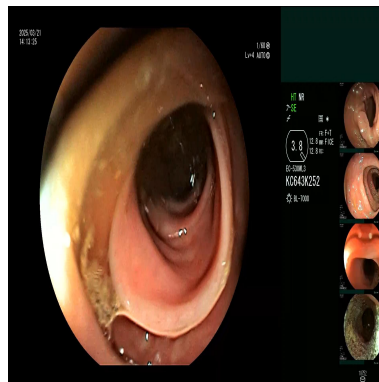

[5]



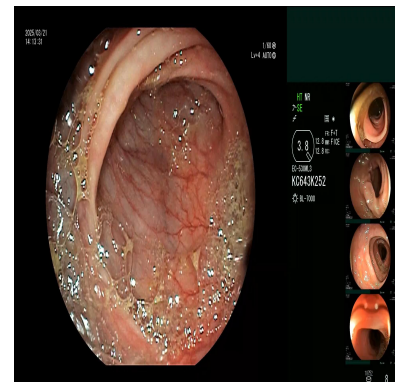

[6]



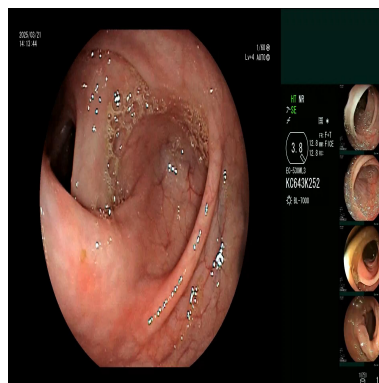

[7]



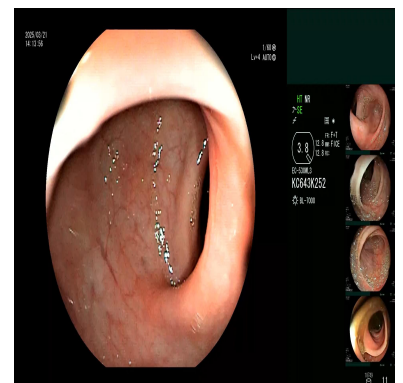

[8]

Signature _____ นพ.ชอศักดิ์ เสาร์โส

Reported by EndoCAPTURE