



โรงพยาบาลกมลไสย

111 ตำบล กมลไสย อำเภอ ตำบล กมลไสย อำเภอ กมลไสย ภาพสินธุ์
46130

HN : 0027521

Name : นางรุ่งลาวัลย์ อสุรา

Gender : หญิง

Age : 53 ปี

Operation Date : 16-05-2568 (09:44:32)

โครงการคัดกรองมะเร็งลำไส้ (Colonoscopy Screening)

Screening Report (Colonoscopy)

ENDOSCOPIST

นพ.บัญชา ปัทธารัตน์

ASSISTANTS

N/A

ATTENDENT

PATIENT IN: 09:44:24

OPERATION TIME : 09:44:32 - 09:57:25 (12
Minutes)

WITHDRAWAL TIME : 09:50:48 - 09:57:25 (6
Minutes)

INSERTION TIME : 09:44:32 - 09:50:48 (6 Minutes
)

PLACE :

ENDOSCOPE USED :

BRIEF HISTORY :

INDICATION : Fit Positive

ANESTHESIA : IV sedation

MEDICATION : N/A

BOWEL PREPARATION : Good

TECHNIQUE : None

FINDINGS:

Anal canal:

Normal

Rectum:

sessile polyp 4 mm

Sigmoid Colon:

sessile polyp 5 mm

Descending Colon:

Normal

Splenic flexure:

Normal

Transverse Colon:

sessile polyp 4 mm

Hepatic flexure:

Normal

Ascending Colon:

Normal

Appendiceal Orifice:

Normal

Cecum:

Normal

Terminal ileum:

N/A

POST-DIAGNOSTIC

K635 Colonic polyp

K621 Rectal polyp

PROCEDURE

4523 Colonoscopy

4542 Polypectomy

SPECIMEN : polyp colon and rectum Bottle

COMPLICATION : None Complication

ESTIMATED BLOOD LOSS : N/A

BLOOD TRANSFUSION : N/A

PLAN : N/A



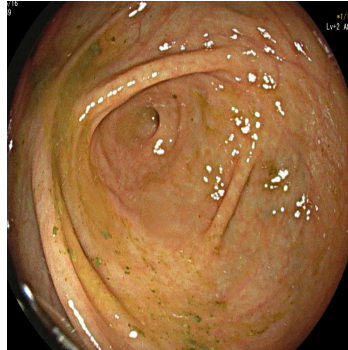

[1]Cecum



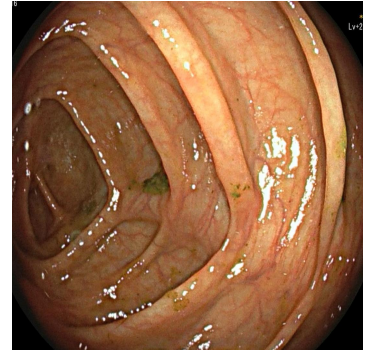

[2]Ascending Colon



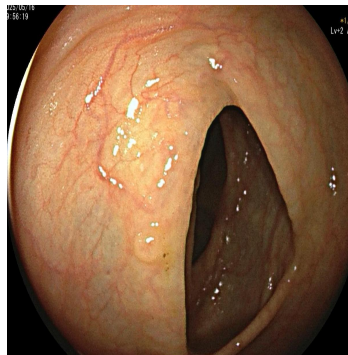

[3]Transverse Colon



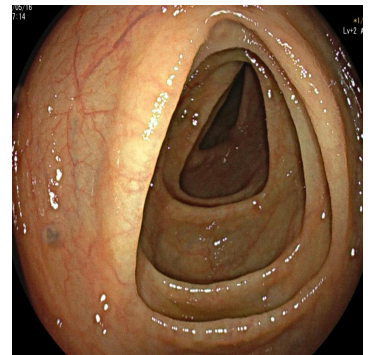

[4]Transverse Colon



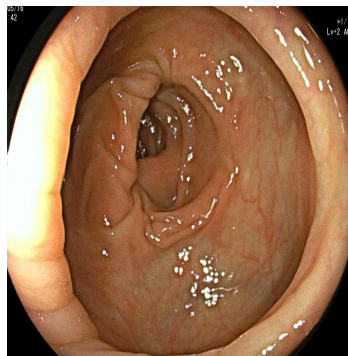

[5]Descending Colon



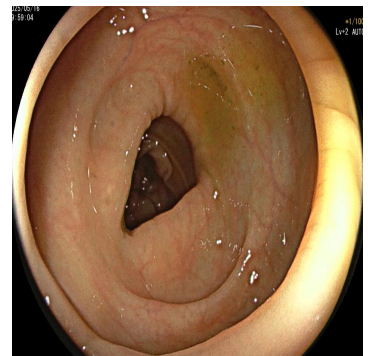

[6]Sigmoid Colon



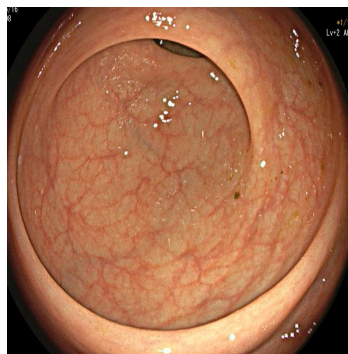

[7]Rectum

Signature

25 Dr.

นพ.บัญชา ปัทธารัตน์

Reported by EndoCAPTURE