



โรงพยาบาลกมลาไสย

111 ตำบล กมลาไสย อำเภอ ตำบล กมลาไสย อำเภอ กมลาไสย ภาพสันธุ์  
46130

HN : 0032010

Name : นางบุญโฮม ดอนสินพูล

Gender : หญิง

Age : 53 ปี

Operation Date : 15-05-2568 (13:48:18)

## โครงการคัดกรองมะเร็งลำไส้ (Colonoscopy Screening)

### Screening Report (Colonoscopy)

#### ENDOSCOPIST

พญ.จิตตราพร นิธิพรเดชะ

#### ASSISTANTS

N/A

#### ATTENDENT

PATIENT IN: 13:44:30

OPERATION TIME : 13:48:18 - 14:00:15 ( 11  
Minutes )

WITHDRAWAL TIME : 13:57:13 - 14:00:15 (3  
Minutes)

INSERTION TIME : 13:48:18 - 13:57:13 ( 8 Minutes  
)

PLACE :

ENDOSCOPE USED : medica SN 00000 [medica]

BRIEF HISTORY :

INDICATION : Fit Positive

ANESTHESIA : IV sedation

MEDICATION : N/A

BOWEL PREPARATION : Good

TECHNIQUE : None

FINDINGS:

Anal canal:

Normal

Rectum:

Normal

Sigmoid Colon:

Normal

Descending Colon:

Normal

Splenic flexure:

Normal

Transverse Colon:

Normal

Hepatic flexure:

Normal

Ascending Colon:

Normal

Appendiceal Orifice:

Normal

Cecum:

Normal

Terminal ileum:

-

POST-DIAGNOSTIC

Normal Colonoscopy

PROCEDURE

4523 Colonoscopy

COMPLICATION : None Complication

ESTIMATED BLOOD LOSS : N/A

BLOOD TRANSFUSION : N/A

PLAN : N/A



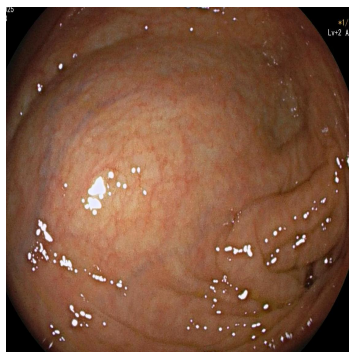

[1]Cecum



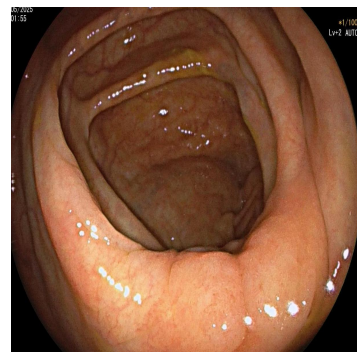

[2]Ascending Colon



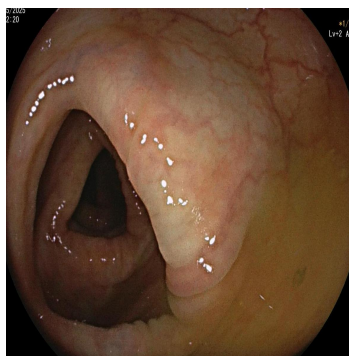

[3]Transverse Colon



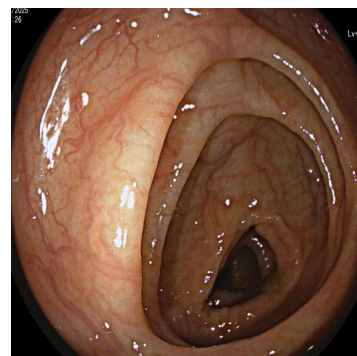

[4]Transverse Colon



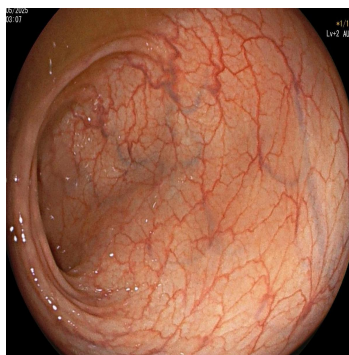

[5]Splenic flexure



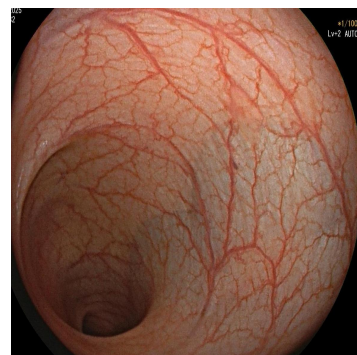

[6]Descending Colon



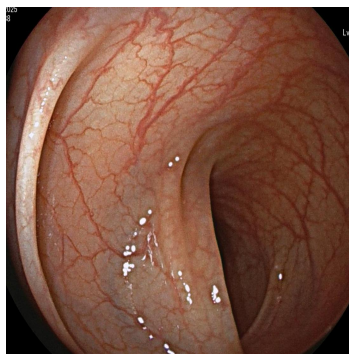

[7]Sigmoid Colon



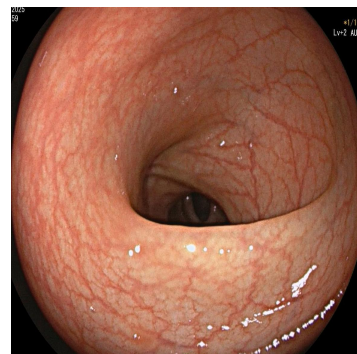

[8]Rectum

Signature \_\_\_\_\_ พญ.จิตตราพร นิธิพรเดชะ

Reported by EndoCAPTURE