



โรงพยาบาลกมลาไสย

111 ตำบล กมลาไสย อำเภอ ตำบล กมลาไสย อำเภอ กมลาไสย ภาพสินธุ์
46130

HN : 0032010

Name : นางบุญโฮม ดอนสินพูล

Gender : หญิง

Age : 53 ปี

Operation Date : 15-05-2568 (13:48:18)

โครงการคัดกรองมะเร็งลำไส้ (Colonoscopy Screening)

Screening Report (Colonoscopy)

ENDOSCOPIST

พญ.จิตตราพร นิธิพรเดชะ

ASSISTANTS

N/A

ATTENDENT

PATIENT IN: 13:44:30

OPERATION TIME : 13:48:18 - 14:00:15 (11
Minutes)

WITHDRAWAL TIME : 13:57:13 - 14:00:15 (3
Minutes)

INSERTION TIME : 13:48:18 - 13:57:13 (8 Minutes
)

PLACE :

ENDOSCOPE USED : medica SN 00000 [medica]

BRIEF HISTORY :

INDICATION : Fit Positive

ANESTHESIA : IV sedation

MEDICATION : N/A

BOWEL PREPARATION : Good

TECHNIQUE : None

FINDINGS:

Anal canal:	Normal
Rectum:	Normal
Sigmoid Colon:	Normal
Descending Colon:	Normal
Splenic flexure:	Normal
Transverse Colon:	Normal
Hepatic flexure:	Normal
Ascending Colon:	Normal
Appendiceal Orifice:	Normal
Cecum:	Normal
Terminal ileum:	-

POST-DIAGNOSTIC

Normal Colonoscopy

PROCEDURE

4523 Colonoscopy

COMPLICATION : None Complication

ESTIMATED BLOOD LOSS : N/A

BLOOD TRANSFUSION : N/A

PLAN : N/A



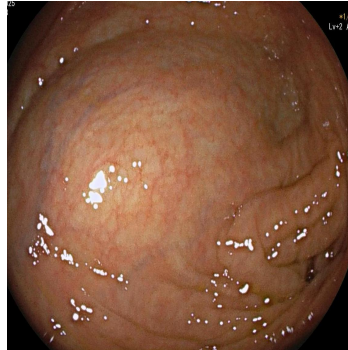

[1]Cecum



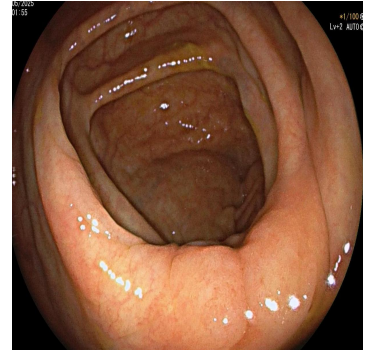

[2]Ascending Colon



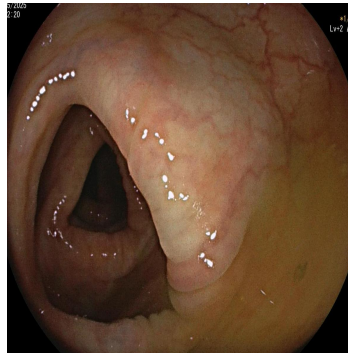

[3]Transverse Colon



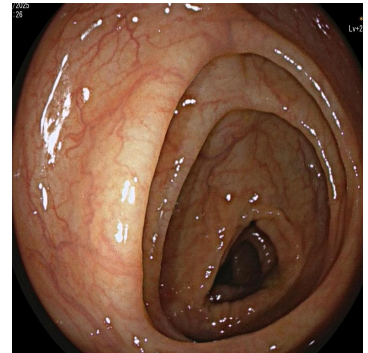

[4]Transverse Colon



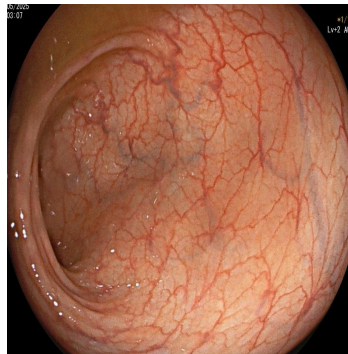

[5]Splenic flexure



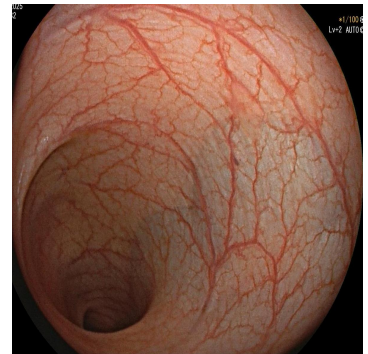

[6]Descending Colon



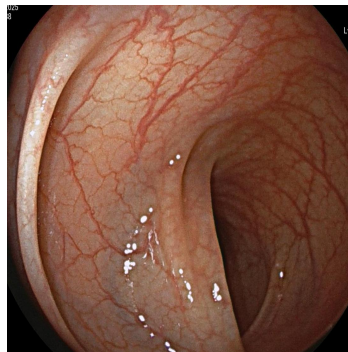

[7]Sigmoid Colon



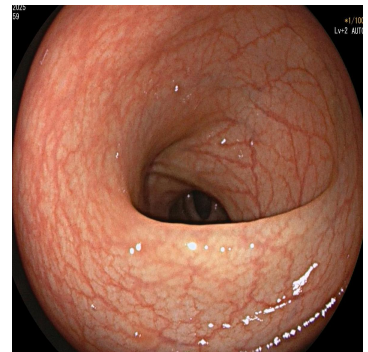

[8]Rectum

Signature

พญ.จิตตราพร นิธิพรเดชะ

Reported by EndoCAPTURE