



โรงพยาบาลกมลาไสย

111 ตำบล กมลาไสย อำเภอบ้านดุง จังหวัดกาฬสินธุ์ 46130

HN : 0033081

Name : นายบุญชู ภูสีลิว

Gender : ชาย

Age : 60 ปี

Operation Date : 15-05-2568 (16:05:56)

โครงการคัดกรองมะเร็งลำไส้ (Colonoscopy Screening)

Screening Report (Colonoscopy)

ENDOSCOPIST

นพ.บัญชา ปัทธารัตน์

ASSISTANTS

N/A

ATTENDENT

PATIENT IN: 16:05:56

OPERATION TIME : 16:05:56 - 16:18:37 (12 Minutes)

WITHDRAWAL TIME : 16:13:33 - 16:18:37 (5 Minutes)

INSERTION TIME : 16:05:56 - 16:13:33 (7 Minutes)

PLACE :

ENDOSCOPE USED : medica SN 00000 [medica]

BRIEF HISTORY :

INDICATION : Fit Positive

ANESTHESIA : IV sedation

MEDICATION : N/A

BOWEL PREPARATION : Excellent

TECHNIQUE : None

FINDINGS:

Anal canal: Normal

Rectum: Normal

Sigmoid Colon: sessile polyp 5 mm at 35 cm from AV

Descending Colon: Normal

Splenic flexure: Normal

Transverse Colon: Normal

Hepatic flexure: Normal

Ascending Colon: Normal

Appendiceal Orifice: Normal

Cecum: Normal

Terminal ileum: N/A

POST-DIAGNOSTIC

K635 Colonic polyp

PROCEDURE

4523 Colonoscopy

4542 Polypectomy

SPECIMEN : polyp colon Bottle

COMPLICATION : None Complication

ESTIMATED BLOOD LOSS : N/A

BLOOD TRANSFUSION : N/A

PLAN : N/A



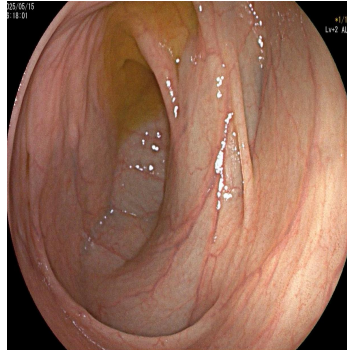

[1]Cecum



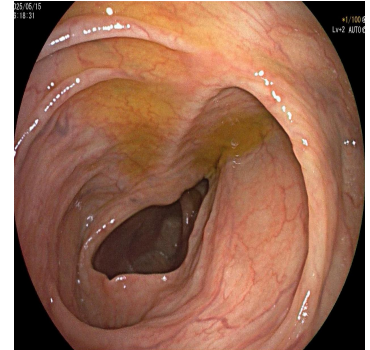

[2]Ascending Colon



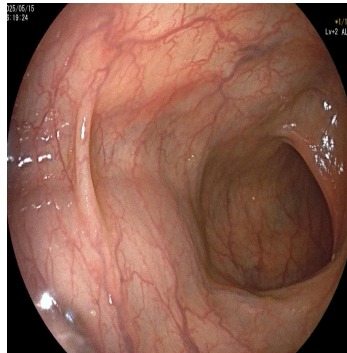

[3]Transverse Colon



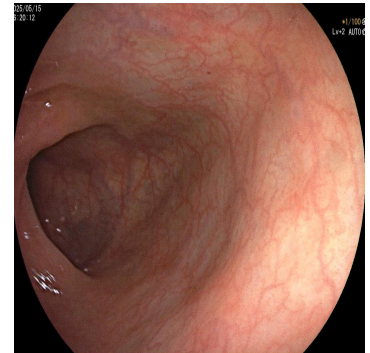

[4]Descending Colon



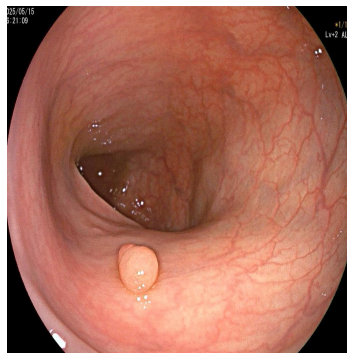

[5]Sigmoid Colon



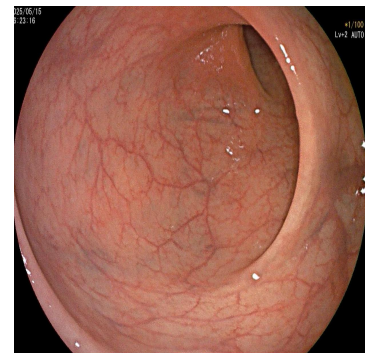

[6]Rectum

Signature

25/5/68

นพ.บัญชา ปัทธารัตน์

Reported by EndoCAPTURE