



โรงพยาบาลกมลาไสย

111 ตำบล กมลาไสย อำเภอบ้านดุง จังหวัดกาฬสินธุ์ 46130

HN : 0042661

Name : นางทิพย์ วงศ์ภักดิ์

Gender : หญิง

Age : 50 ปี

Operation Date : 15-05-2568 (10:46:01)

โครงการคัดกรองมะเร็งลำไส้ (Colonoscopy Screening)

Screening Report (Colonoscopy)

ENDOSCOPIST

นพ.บัญชา ปัทมรัตน์

ASSISTANTS

N/A

ATTENDENT

PATIENT IN: 10:44:17

OPERATION TIME : 10:46:01 - 10:54:45 (8 Minutes)

WITHDRAWAL TIME : 10:49:54 - 10:54:45 (4 Minutes)

INSERTION TIME : 10:46:01 - 10:49:54 (3 Minutes)

PLACE :

ENDOSCOPE USED : medica SN 00000 [medica]

BRIEF HISTORY :

INDICATION : Fit Positive

ANESTHESIA : IV sedation

MEDICATION : N/A

BOWEL PREPARATION : Good

TECHNIQUE : None

FINDINGS:

Anal canal: Normal

Rectum: Normal

Sigmoid Colon: Normal

Descending Colon: Normal

Splenic flexure: Normal

Transverse Colon: Normal

Hepatic flexure: Normal

Ascending Colon: Normal

Appendiceal Orifice: Normal

Cecum: sessile polyp 4 mm

Terminal ileum: N/A

POST-DIAGNOSTIC

K635 Colonic polyp

PROCEDURE

4542 Polypectomy

SPECIMEN : colon polyp Bottle

COMPLICATION : None Complication

ESTIMATED BLOOD LOSS : N/A

BLOOD TRANSFUSION : N/A

PLAN : N/A



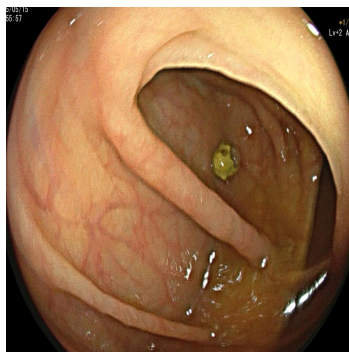

[1]Cecum



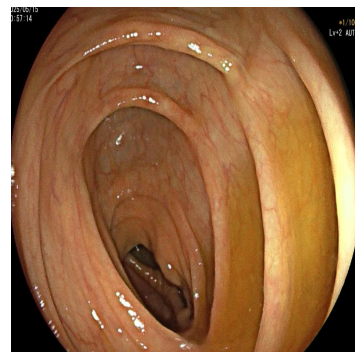

[2]Ascending Colon



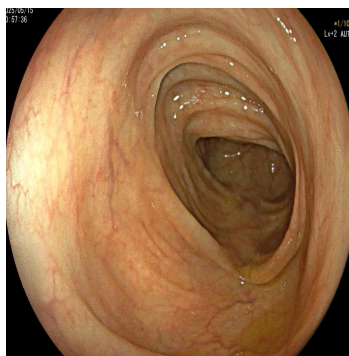

[3]Transverse Colon



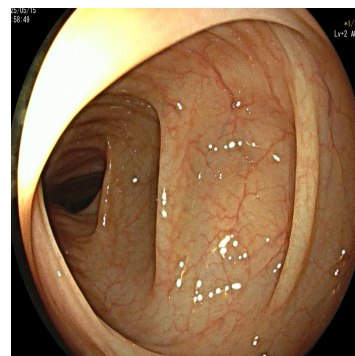

[4]Descending Colon



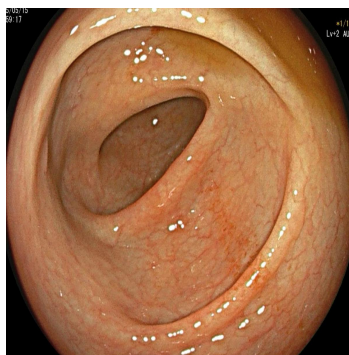

[5]Sigmoid Colon



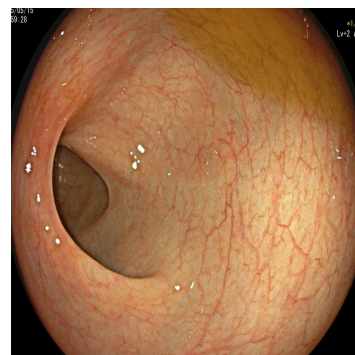

[6]Rectum

Signature _____ นพ.บัญชา ปัทมรัตน์

Reported by EndoCAPTURE