



โรงพยาบาลกมลาไสย

111 ตำบล กมลาไสย อำเภอ ตำบล กมลาไสย อำเภอ กมลาไสย ภาพสันธุ์  
46130

HN : 0043595

Name : นายหนูกัน นาสินเพิ่ม

Gender : ชาย

Age : 59 ปี

Operation Date : 15-05-2568 (09:36:22)

## โครงการคัดกรองมะเร็งลำไส้ (Colonoscopy Screening)

### Screening Report (Colonoscopy)

#### ENDOSCOPIST

นพ.บัญชา ปัทธารัตน์

#### ASSISTANTS

N/A

#### ATTENDENT

PATIENT IN: 09:36:29

OPERATION TIME : 09:36:22 - 10:09:22 ( 33  
Minutes )

WITHDRAWAL TIME : 09:40:12 - 10:09:22 (29  
Minutes)

INSERTION TIME : 09:36:22 - 09:40:12 ( 3 Minutes  
)

PLACE :

ENDOSCOPE USED : medica SN 00000 [medica]

BRIEF HISTORY :

INDICATION : Fit Positive

ANESTHESIA : IV sedation

MEDICATION : N/A

BOWEL PREPARATION : Good

TECHNIQUE : None

FINDINGS:

Anal canal: Normal  
Rectum: Normal  
Sigmoid Colon: pedunculate polyp 20 cm  
from AV  
Descending Colon: Normal  
Splenic flexure: Normal  
Transverse Colon: Normal  
Hepatic flexure: Normal  
Ascending Colon: sessile polyp  
Appendiceal Orifice: Normal  
Cecum: Normal  
Terminal ileum: Normal

POST-DIAGNOSTIC

K635 Colonic polyp

PROCEDURE

4542 Polypectomy

45432 Hemoclip

SPECIMEN : colonic polyp 2 Bottle

COMPLICATION : None Complication

ESTIMATED BLOOD LOSS : N/A

BLOOD TRANSFUSION : N/A

PLAN : N/A



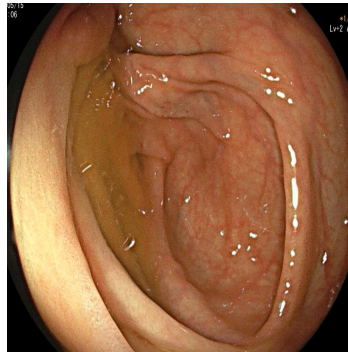

[1]Cecum



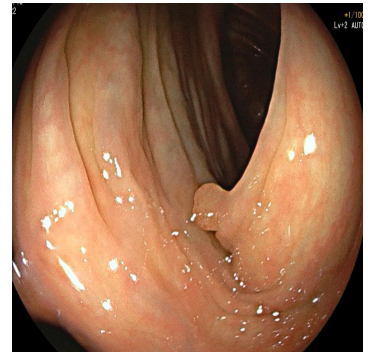

[2]Ascending Colon



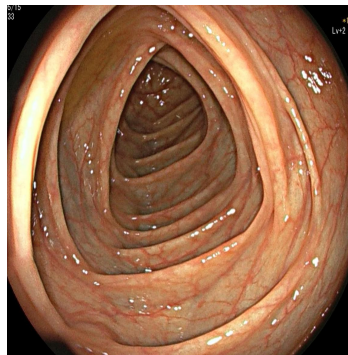

[3]Transverse Colon



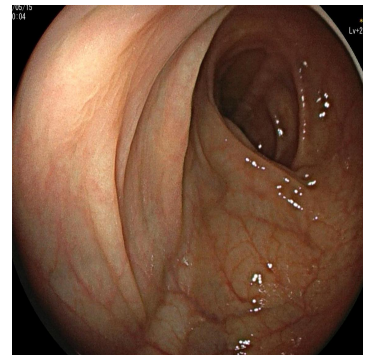

[4]Descending Colon



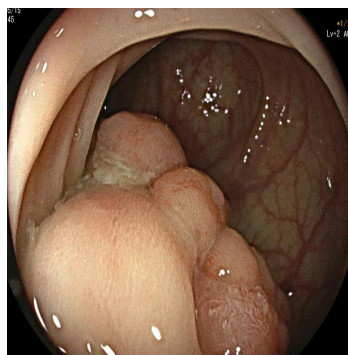

[5]Sigmoid Colon



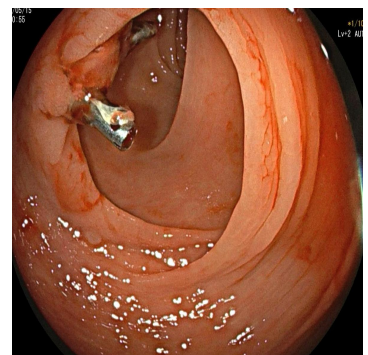

[6]Sigmoid Colon



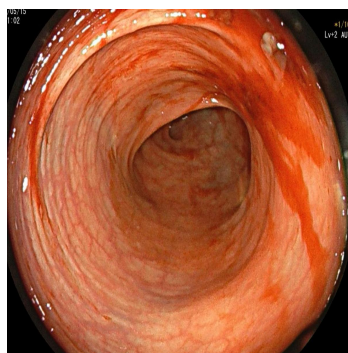

[7]Rectum

Signature

25 28

นพ.บัญชา ปัทธารัตน์

Reported by EndoCAPTURE