



โรงพยาบาลกมลาไสย

111 ตำบล กมลาไสย อำเภอ ตำบล กมลาไสย อำเภอ กมลาไสย ภาพสันธุ์
46130

HN : 0072539

Name : นายพ้อง ภูสาไสย

Gender : ชาย

Age : 66 ปี

Operation Date : 15-05-2568 (11:22:33)

โครงการคัดกรองมะเร็งลำไส้ (Colonoscopy Screening)

Screening Report (Colonoscopy)

ENDOSCOPIST

นพ.บัญชา ปัทถารัตน์

ASSISTANTS

N/A

ATTENDENT

PATIENT IN: 11:22:26

OPERATION TIME : 11:22:33 - 11:31:22 (8 Minutes)

WITHDRAWAL TIME : 11:25:22 - 11:31:22 (6 Minutes)

INSERTION TIME : 11:22:33 - 11:25:22 (2 Minutes)

PLACE :

ENDOSCOPE USED : medica SN 00000 [medica]

BRIEF HISTORY :

INDICATION : Fit Positive

ANESTHESIA : IV sedation

MEDICATION : N/A

BOWEL PREPARATION : Good

TECHNIQUE : None

FINDINGS:

Anal canal: Normal

Rectum: Normal

Sigmoid Colon: pedunculate polyp 9 mm at 40 cm from AV

Descending Colon: Normal

Splenic flexure: Normal

Transverse Colon: sessile polyp 3 mm at 80 cm from AV

Hepatic flexure: Normal

Ascending Colon: Normal

Appendiceal Orifice: Normal

Cecum: Normal

Terminal ileum: N/A

POST-DIAGNOSTIC

K635 Colonic polyp

PROCEDURE

4542 Polypectomy

SPECIMEN : colon polyp Bottle

COMPLICATION : None Complication

ESTIMATED BLOOD LOSS : N/A

BLOOD TRANSFUSION : N/A

PLAN : N/A



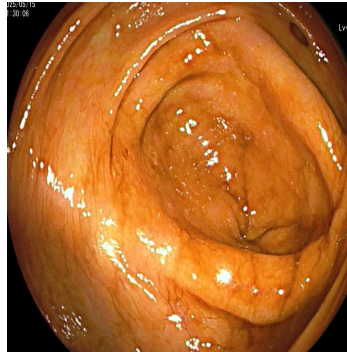

[1]Cecum



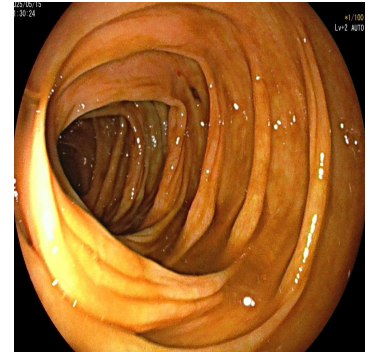

[2]Ascending Colon



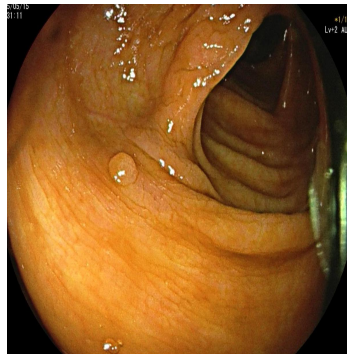

[3]Transverse Colon



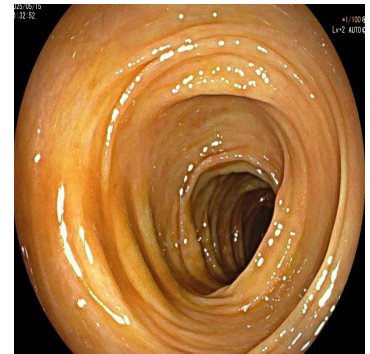

[4]Descending Colon



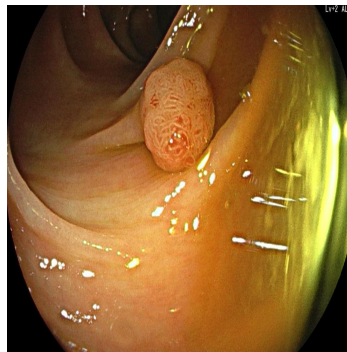

[5]Sigmoid Colon



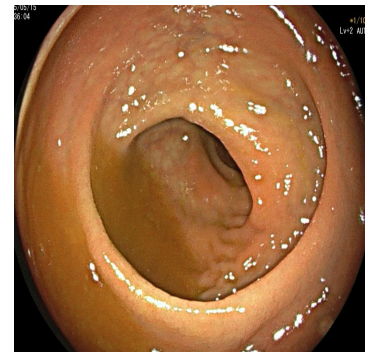

[6]Rectum

Signature

25 5

นพ.บัญชา ปัทถารัตน์

Reported by EndoCAPTURE