



โรงพยาบาลกมลาไสย

111 ตำบล กมลาไสย อำเภอ ตำบล กมลาไสย อำเภอ กมลาไสย ภาพสินธุ์
46130

HN : 0089740

Name : นายเพชร ศรีนรุต

Gender : ชาย

Age : 68 ปี

Operation Date : 16-05-2568 (11:38:11)

โครงการคัดกรองมะเร็งลำไส้ (Colonoscopy Screening) Screening Report (Colonoscopy)

ENDOSCOPIST

นพ.กิตติพร กลิ่นขจร

ASSISTANTS

N/A

ATTENDENT

PATIENT IN: 11:36:08

OPERATION TIME : 11:38:11 - 11:44:12 (6 Minutes)

WITHDRAWAL TIME : 11:42:29 - 11:44:12 (1 Minutes)

INSERTION TIME : 11:38:11 - 11:42:29 (4 Minutes)

PLACE :

ENDOSCOPE USED : medica SN 00000 [medica]

BRIEF HISTORY :

INDICATION : CRC screening

Fit Positive

ANESTHESIA : N/A

MEDICATION : N/A

BOWEL PREPARATION : None

TECHNIQUE : None

FINDINGS:

Anal canal: internal hemorrhoid grade 1

Rectum: Normal

Sigmoid Colon: Normal

Descending Colon: Normal

Splenic flexure: Normal

Transverse Colon: Normal

Hepatic flexure: Normal

Ascending Colon: Normal

Appendiceal Orifice: Normal

Cecum: Normal

Terminal ileum: N/A

POST-DIAGNOSTIC

I842 Internal hemorrhoids without complication

PROCEDURE

4523 Colonoscopy

COMPLICATION : None Complication

ESTIMATED BLOOD LOSS : N/A

BLOOD TRANSFUSION : N/A

PLAN : N/A



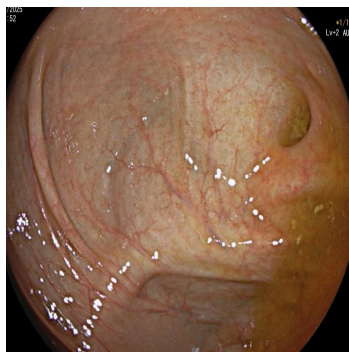

[1]Appendiceal Orifice



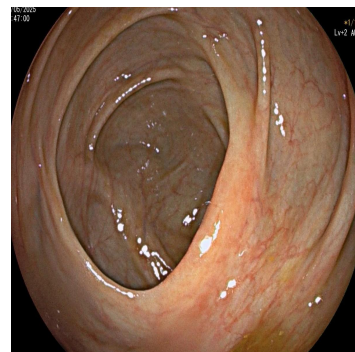

[2]Ascending Colon



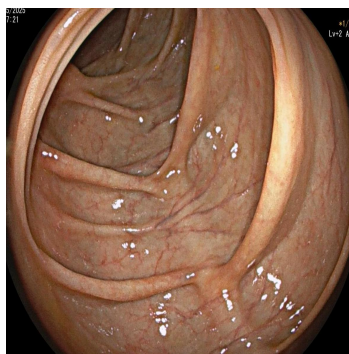

[3]Hepatic flexure



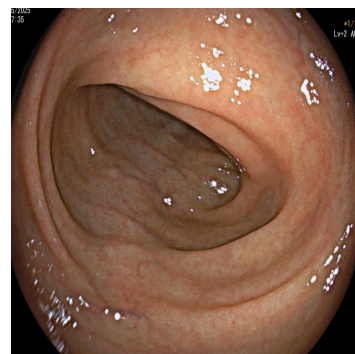

[4]Transverse Colon



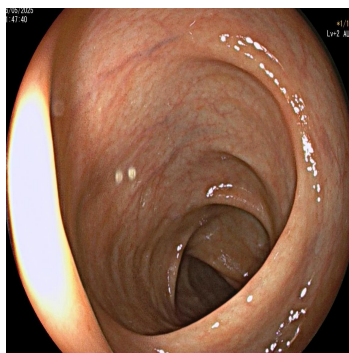

[5]Descending Colon



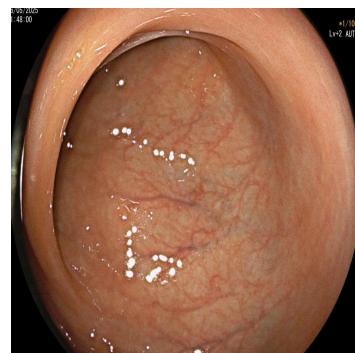

[6]Sigmoid Colon



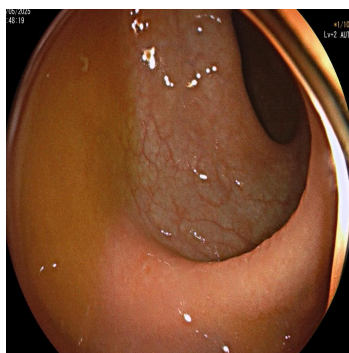

[7]Rectum



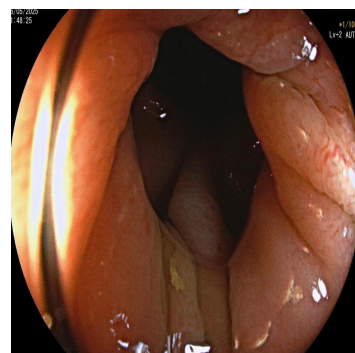

[8]Anal canal

Signature _____ นพ.กิตติพร กลิ่นขจร

Reported by EndoCAPTURE