



โรงพยาบาลกมลาไสย

111 ตำบล กมลาไสย อำเภอ ตำบล กมลาไสย อำเภอ กมลาไสย ภาพสันธุ์
46130

HN : 0091781

Name : นายชาญชัย แก้วชัยภูมิ

Gender : ชาย

Age : 64 ปี

Operation Date : 15-05-2568 (14:16:14)

โครงการคัดกรองมะเร็งลำไส้ (Colonoscopy Screening)

Screening Report (Colonoscopy)

ENDOSCOPIST

นพ.บัญชา ปัทธารัตน์

ASSISTANTS

N/A

ATTENDENT

PATIENT IN: 14:16:14

OPERATION TIME : 14:16:14 - 14:32:28 (16
Minutes)

WITHDRAWAL TIME : 14:24:32 - 14:32:28 (7
Minutes)

INSERTION TIME : 14:16:14 - 14:24:32 (8 Minutes
)

PLACE :

ENDOSCOPE USED : medica SN 00000 [medica]

BRIEF HISTORY :

INDICATION : Fit Positive

ANESTHESIA : IV sedation

MEDICATION : N/A

BOWEL PREPARATION : Excellent

TECHNIQUE : None

FINDINGS:

Anal canal: Normal

Rectum: Normal

Sigmoid Colon: pedunculate polyp 9 mm
and sessile polyp 4 mm at
20 cm from AV

Descending Colon: Normal

Splenic flexure: Normal

Transverse Colon: Normal

Hepatic flexure: Normal

Ascending Colon: Normal

Appendiceal Orifice: Normal

Cecum: Normal

Terminal ileum: N/A

POST-DIAGNOSTIC

K635 Colonic polyp

PROCEDURE

4523 Colonoscopy

4542 Polypectomy

Hemoclip 1 pcs.

SPECIMEN : polyp colon Bottle

COMPLICATION : None Complication

ESTIMATED BLOOD LOSS : N/A

BLOOD TRANSFUSION : N/A

PLAN : N/A



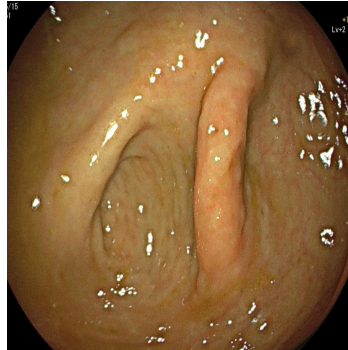

[1]Cecum



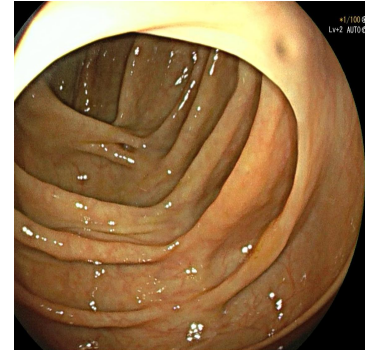

[2]Ascending Colon



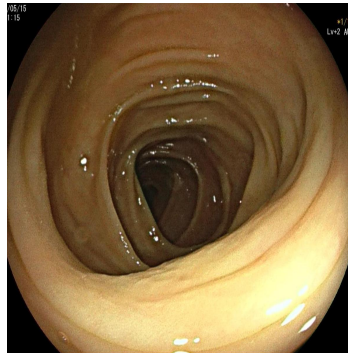

[3]Transverse Colon



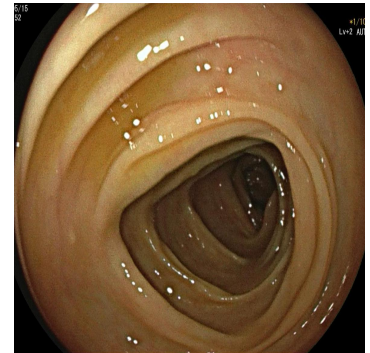

[4]Descending Colon



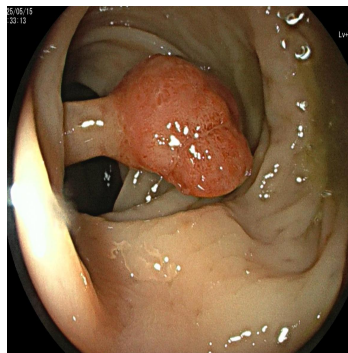

[5]Sigmoid Colon



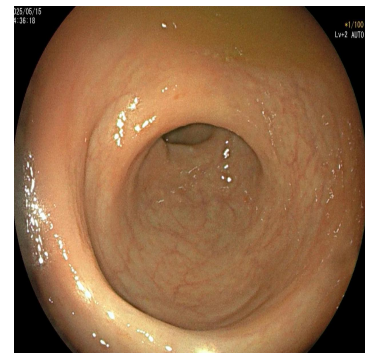

[6]Rectum

Signature

25 28

นพ.บัญชา ปัทธารัตน์

Reported by EndoCAPTURE