



โรงพยาบาลกมลาไสย

111 ตำบล กมลาไสย อำเภอบ้านดุง จังหวัดกาฬสินธุ์
46130

HN : 0100436

Name : นางอัมรา นาชัยเริ่ม

Gender : หญิง

Age : 65 ปี

Operation Date : 16-05-2568 (12:57:46)

โครงการคัดกรองมะเร็งลำไส้ (Colonoscopy Screening)

Screening Report (Colonoscopy)

ENDOSCOPIST

นพ.กิตติพร กลิ่นขจร

ASSISTANTS

N/A

ATTENDENT

PATIENT IN: 12:54:53

OPERATION TIME : 12:57:46 - 13:06:51 (9 Minutes)

WITHDRAWAL TIME : 13:05:05 - 13:06:51 (1 Minutes)

INSERTION TIME : 12:57:46 - 13:05:05 (7 Minutes)

PLACE :

ENDOSCOPE USED : medica SN 00000 [medica]

BRIEF HISTORY :

INDICATION :

ANESTHESIA : N/A

MEDICATION : N/A

BOWEL PREPARATION : Good

TECHNIQUE : None

FINDINGS:

Anal canal: internal hemorrhoid grade 1

Rectum: Normal

Sigmoid Colon: Normal

Descending Colon: Normal

Splenic flexure: Normal

Transverse Colon: Normal

Hepatic flexure: Normal

Ascending Colon: Normal

Appendiceal Orifice: Normal

Cecum: Normal

Terminal ileum: N/A

POST-DIAGNOSTIC

I842 Internal hemorrhoids without complication

PROCEDURE

4523 Colonoscopy

COMPLICATION : None Complication

ESTIMATED BLOOD LOSS : N/A

BLOOD TRANSFUSION : N/A

PLAN : N/A



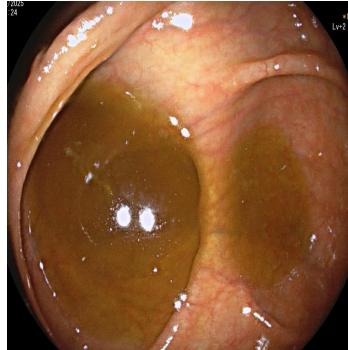

[1]Cecum



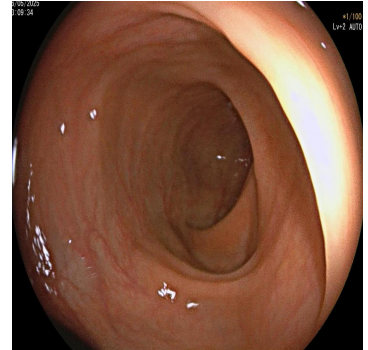

[2]Ascending Colon



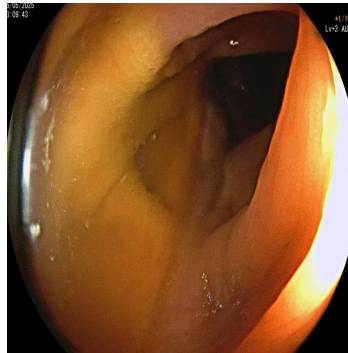

[3]Transverse Colon



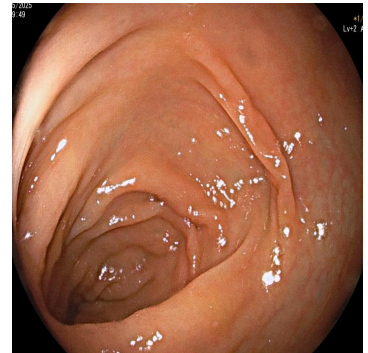

[4]Transverse Colon



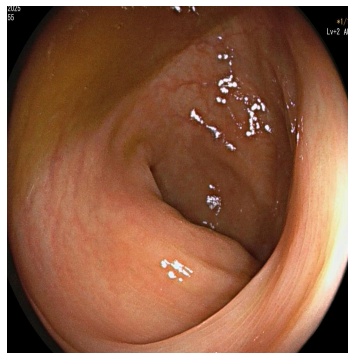

[5]Descending Colon



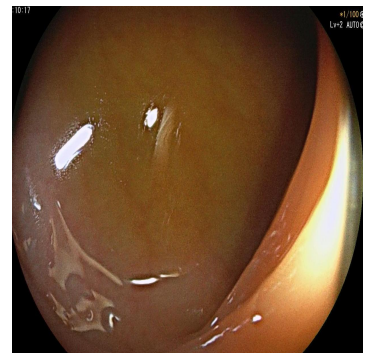

[6]Sigmoid Colon



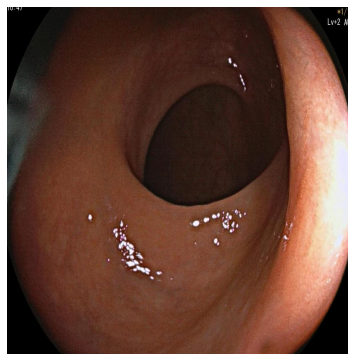

[7]Rectum



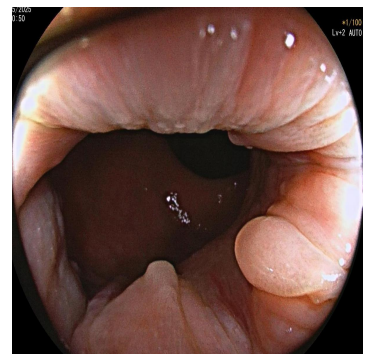

[8]Anal canal

Signature

นพ.กิตติพร กลิ่นขจร

Reported by EndoCAPTURE