



โรงพยาบาลกมลไสย

111 ตำบล กมลไสย อำเภอ ตำบล กมลไสย อำเภอ กมลไสย ภาพสินธุ์
46130

HN : 0107660

Name : นางคำปุ่น อนันทวรรณ

Gender : หญิง

Age : 65 ปี

Operation Date : 15-05-2568 (14:58:16)

โครงการคัดกรองมะเร็งลำไส้ (Colonoscopy Screening)

Screening Report (Colonoscopy)

ENDOSCOPIST

พญ.จิตตราพร นิธิพรเดชะ

ASSISTANTS

N/A

ATTENDENT

PATIENT IN: 14:56:27

OPERATION TIME : 14:58:16 - 15:09:12 (10
Minutes)

WITHDRAWAL TIME : 15:04:49 - 15:09:12 (4
Minutes)

INSERTION TIME : 14:58:16 - 15:04:49 (6 Minutes
)

PLACE :

ENDOSCOPE USED : medica SN 00000 [medica]

BRIEF HISTORY :

INDICATION : Fit Positive

ANESTHESIA : IV sedation

MEDICATION : N/A

BOWEL PREPARATION : Good

TECHNIQUE : None

FINDINGS:

Anal canal:

Normal

Rectum:

rectosigmoid polyp
sessile 2 mm NICE1

Sigmoid Colon:

Normal

Descending Colon:

Normal

Splenic flexure:

Normal

Transverse Colon:

Normal

Hepatic flexure:

Normal

Ascending Colon:

Normal

Appendiceal Orifice:

Normal

Cecum:

Normal

Terminal ileum:

-

POST-DIAGNOSTIC

K621 Rectal polyp

PROCEDURE

4525 Biopsy

COMPLICATION : None Complication

ESTIMATED BLOOD LOSS : N/A

BLOOD TRANSFUSION : N/A

PLAN : N/A



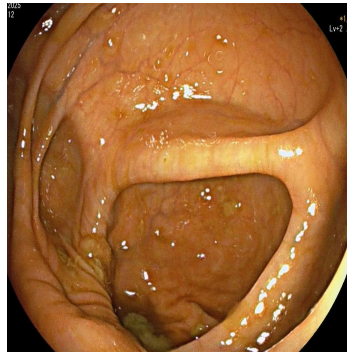

[1]



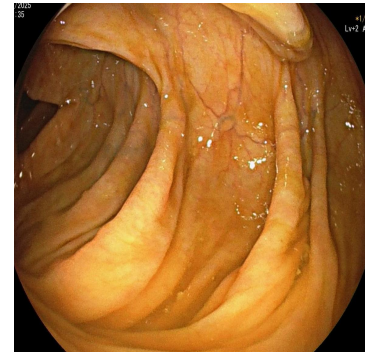

[2]



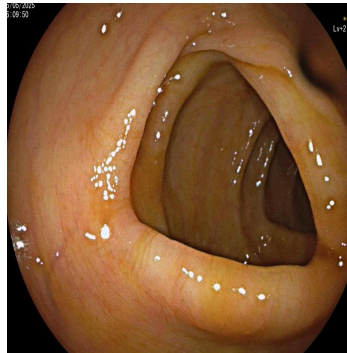

[3]



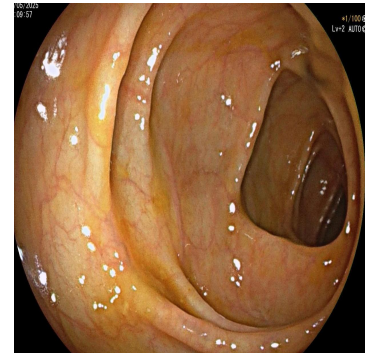

[4]



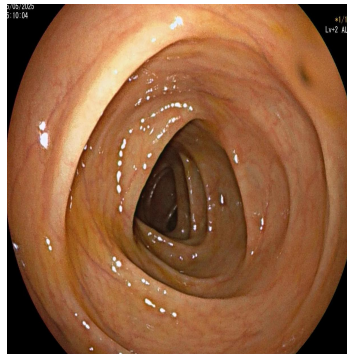

[5]



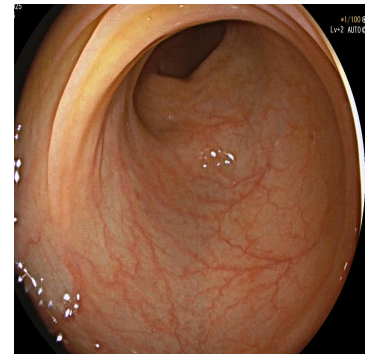

[6]



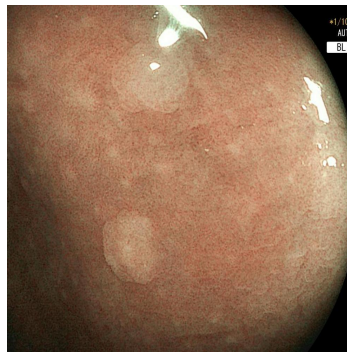

[7]



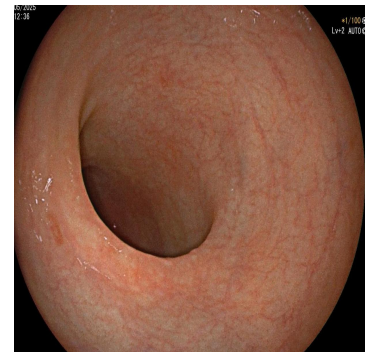

[8]

Signature _____ พญ.จิตตราพร นิธิพรเดชะ

Reported by EndoCAPTURE