



โรงพยาบาลกมลาไสย

111 ตำบล กมลาไสย อำเภอบ้านดุง จังหวัดกาฬสินธุ์ 46130

HN : 0107660

Name : นางคำปุ่น อนันทวรรณ

Gender : หญิง

Age : 65 ปี

Operation Date : 15-05-2568 (14:58:16)

โครงการคัดกรองมะเร็งลำไส้ (Colonoscopy Screening) Screening Report (Colonoscopy)

ENDOSCOPIST

พญ.จิตตราพร นิธิพรเดชะ

ASSISTANTS

N/A

ATTENDENT

PATIENT IN: 14:56:27

OPERATION TIME : 14:58:16 - 15:09:12 (10 Minutes)

WITHDRAWAL TIME : 15:04:49 - 15:09:12 (4 Minutes)

INSERTION TIME : 14:58:16 - 15:04:49 (6 Minutes)

PLACE :

ENDOSCOPE USED : medica SN 00000 [medica]

BRIEF HISTORY :

INDICATION : Fit Positive

ANESTHESIA : IV sedation

MEDICATION : N/A

BOWEL PREPARATION : Good

TECHNIQUE : None

FINDINGS:

Anal canal: Normal
Rectum: rectosigmoid polyp sessile 2 mm NICE1

Sigmoid Colon: Normal
Descending Colon: Normal
Splenic flexure: Normal
Transverse Colon: Normal
Hepatic flexure: Normal
Ascending Colon: Normal
Appendiceal Orifice: Normal
Cecum: Normal
Terminal ileum: -

POST-DIAGNOSTIC

K621 Rectal polyp

PROCEDURE

4525 Biopsy

COMPLICATION : None Complication

ESTIMATED BLOOD LOSS : N/A

BLOOD TRANSFUSION : N/A

PLAN : N/A



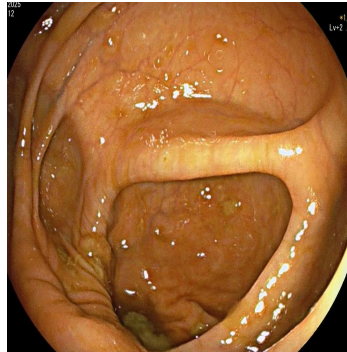

[1]



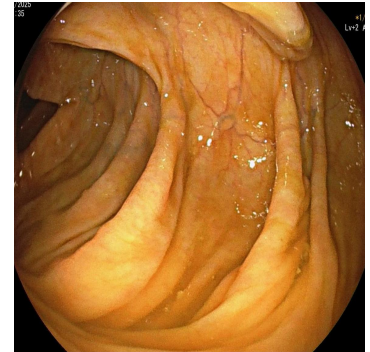

[2]



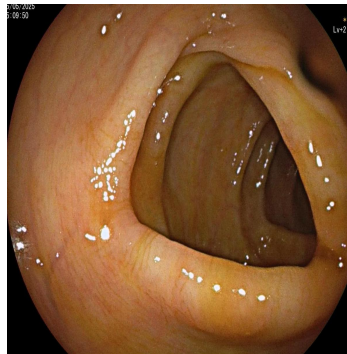

[3]



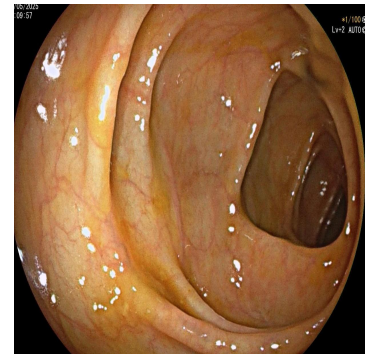

[4]



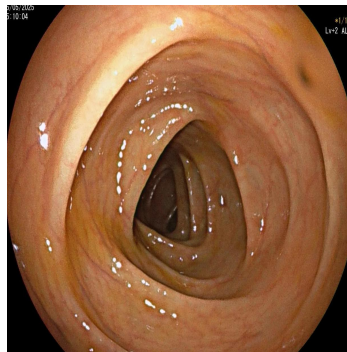

[5]



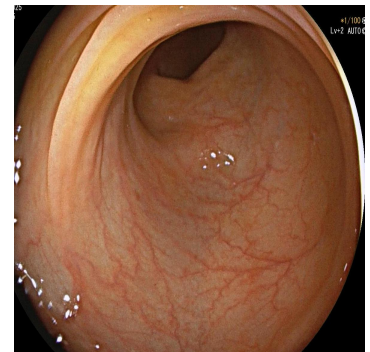

[6]



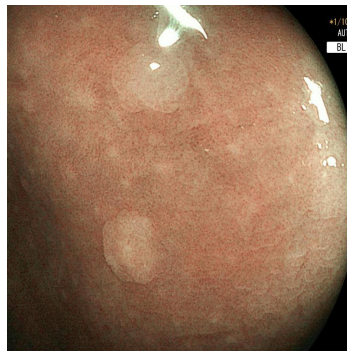

[7]



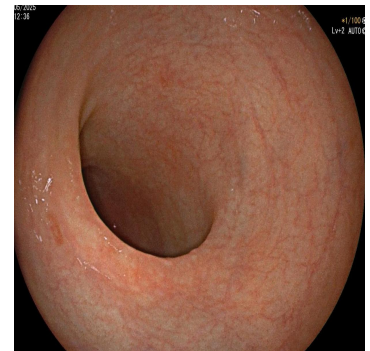

[8]

Signature

พญ.จิตตราพร นิธิพรเดชะ

Reported by EndoCAPTURE