



โรงพยาบาลกมลไสย

111 ตำบล กมลไสย อำเภอ ตำบล กมลไสย อำเภอ กมลไสย ภาพสินธุ์
46130

HN : 0125043

Name : นางอรรช จันทรเรืองรอง

Gender : หญิง

Age : 56 ปี

Operation Date : 15-05-2568 (13:50:48)

โครงการคัดกรองมะเร็งลำไส้ (Colonoscopy Screening) Screening Report (Colonoscopy)

ENDOSCOPIST

นพ.บัญชา ปัทถารัตน์

ASSISTANTS

N/A

ATTENDENT

PATIENT IN: 13:50:39

OPERATION TIME : 13:50:48 - 14:00:06 (9 Minutes)

WITHDRAWAL TIME : 13:57:23 - 14:00:06 (2 Minutes)

INSERTION TIME : 13:50:48 - 13:57:23 (6 Minutes)

PLACE :

ENDOSCOPE USED : medica SN 00000 [medica]

BRIEF HISTORY :

INDICATION : Fit Positive

ANESTHESIA : IV sedation

MEDICATION : N/A

BOWEL PREPARATION : Excellent

TECHNIQUE : None

FINDINGS:

Anal canal:	Normal
Rectum:	Normal
Sigmoid Colon:	Normal
Descending Colon:	Normal
Splenic flexure:	Normal
Transverse Colon:	Normal
Hepatic flexure:	Normal
Ascending Colon:	diverticulosis
Appendiceal Orifice:	Normal
Cecum:	Normal
Terminal ileum:	N/A

POST-DIAGNOSTIC

Diverticulosis/Diverticulum

PROCEDURE

4523 Colonoscopy

COMPLICATION : None Complication

ESTIMATED BLOOD LOSS : N/A

BLOOD TRANSFUSION : N/A

PLAN : N/A



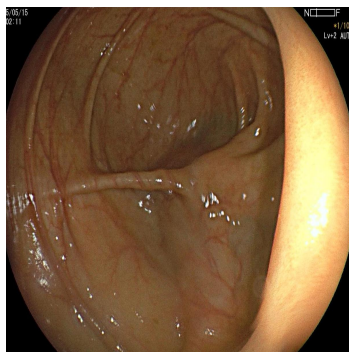

[1]Cecum



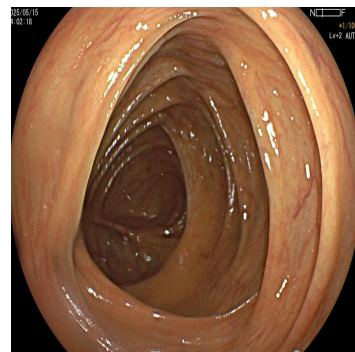

[2]Ascending Colon



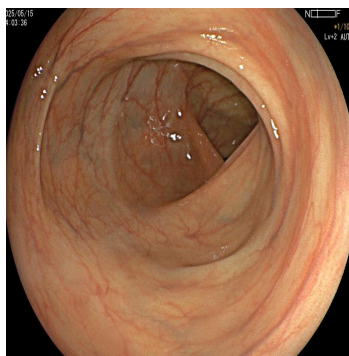

[3]Transverse Colon



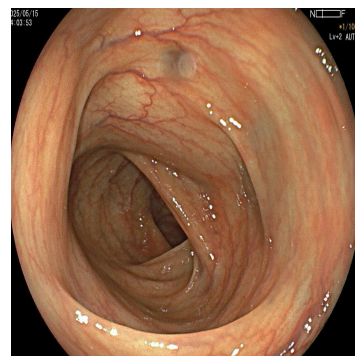

[4]Descending Colon



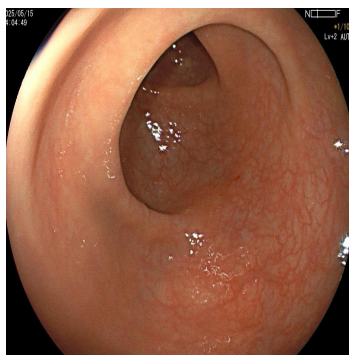

[5]Sigmoid Colon



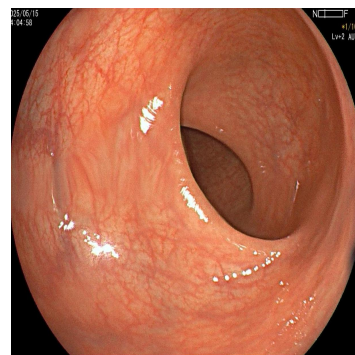

[6]Rectum

Signature

25 28

นพ.บัญชา ปัทถารัตน์

Reported by EndoCAPTURE