



โรงพยาบาลกมลาไสย

111 ตำบล กมลาไสย อำเภอ ตำบล กมลาไสย อำเภอ กมลาไสย ภาพสันธุ์
46130

HN : 0161508

Name : ดต.ยงยุทธ พันธไชย

Gender : ชาย

Age : 59 ปี

Operation Date : 15-05-2568 (10:14:44)

โครงการคัดกรองมะเร็งลำไส้ (Colonoscopy Screening) Screening Report (Colonoscopy)

ENDOSCOPIST

นพ.บัญชา ปัทมรัตน์

ASSISTANTS

N/A

ATTENDENT

PATIENT IN: 10:14:44

OPERATION TIME : 10:14:44 - 10:22:24 (7 Minutes)

WITHDRAWAL TIME : 10:18:23 - 10:22:24 (4 Minutes)

INSERTION TIME : 10:14:44 - 10:18:23 (3 Minutes)

PLACE :

ENDOSCOPE USED : medica SN 00000 [medica]

BRIEF HISTORY :

INDICATION : Fit Positive

ANESTHESIA : IV sedation

MEDICATION : N/A

BOWEL PREPARATION : Good

TECHNIQUE : None

FINDINGS:

Anal canal:	Normal
Rectum:	Normal
Sigmoid Colon:	diverticulosis
Descending Colon:	Normal
Splenic flexure:	Normal
Transverse Colon:	sessile polyp 3 mm at 90 cm from AV
Hepatic flexure:	Normal
Ascending Colon:	Normal
Appendiceal Orifice:	Normal
Cecum:	Normal
Terminal ileum:	N/A

POST-DIAGNOSTIC

K635 Colonic polyp

Diverticulosis/Diverticulum

PROCEDURE

4542 Polypectomy

SPECIMEN : polyp colon Bottle

COMPLICATION : None Complication

ESTIMATED BLOOD LOSS : N/A

BLOOD TRANSFUSION : N/A

PLAN : N/A



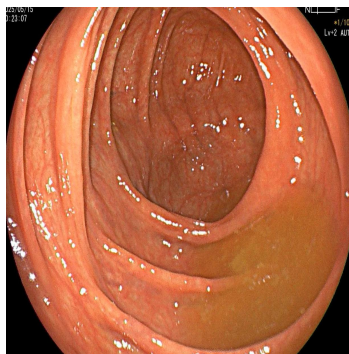

[1]Cecum



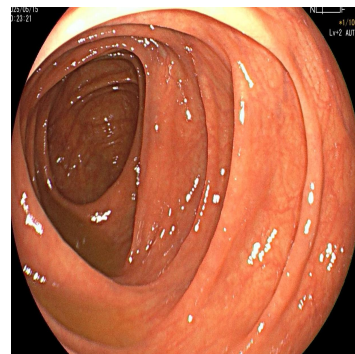

[2]Ascending Colon



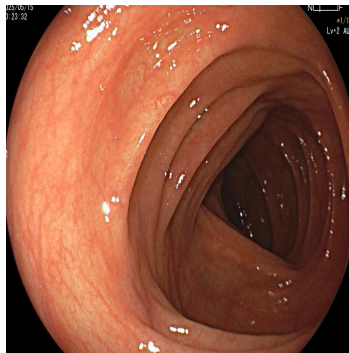

[3]Transverse Colon



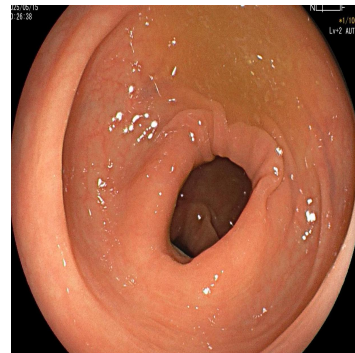

[4]Descending Colon



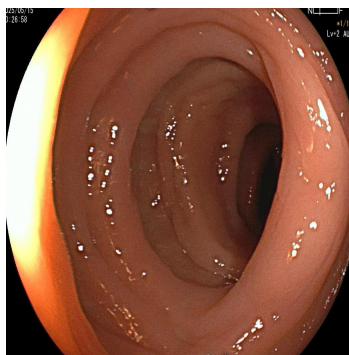

[5]Sigmoid Colon



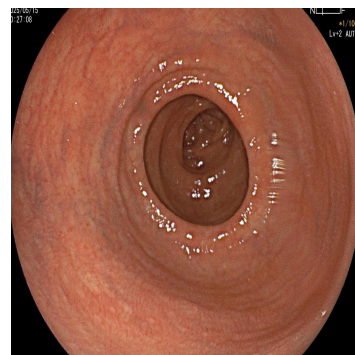

[6]Rectum

Signature _____ นพ.บัญชา ปัทมรัตน์

Reported by EndoCAPTURE