



โรงพยาบาลกรุงเทพ

111 ตำบล กมลาไสย อำเภอ ตำบล กมลาไสย อำเภอ กมลาไสย ภาพสันธุ์
46130

HN : 0163271

Name : นายหนูเดือน จุฑะนันท์

Gender : ชาย

Age : 65 ปี

Operation Date : 15-05-2568 (13:24:58)

โครงการคัดกรองมะเร็งลำไส้ (Colonoscopy Screening) Screening Report (Colonoscopy)

ENDOSCOPIST

นพ.บัญชา ปัทมรัตน์

ASSISTANTS

N/A

ATTENDENT

PATIENT IN: 13:22:42

OPERATION TIME : 13:24:58 - 13:33:30 (8 Minutes)

WITHDRAWAL TIME : 13:29:04 - 13:33:30 (4 Minutes)

INSERTION TIME : 13:24:58 - 13:29:04 (4 Minutes)

PLACE :

ENDOSCOPE USED : medica SN 00000 [medica]

BRIEF HISTORY :

INDICATION : Fit Positive

ANESTHESIA : IV sedation

MEDICATION : N/A

BOWEL PREPARATION : Excellent

TECHNIQUE : None

FINDINGS:

Anal canal:

Normal

Rectum:

Normal

Sigmoid Colon:

sessile polyp 5 mm at 22 cm from AV

Descending Colon:

Normal

Splenic flexure:

Normal

Transverse Colon:

Normal

Hepatic flexure:

Normal

Ascending Colon:

Normal

Appendiceal Orifice:

Normal

Cecum:

Normal

Terminal ileum:

N/A

POST-DIAGNOSTIC

K635 Colonic polyp

PROCEDURE

4523 Colonoscopy

4542 Polypectomy

SPECIMEN : polyp colon Bottle

COMPLICATION : None Complication

ESTIMATED BLOOD LOSS : N/A

BLOOD TRANSFUSION : N/A

PLAN : N/A



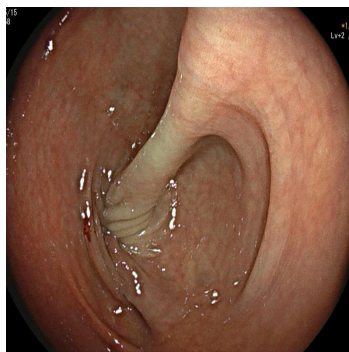

[1]Cecum



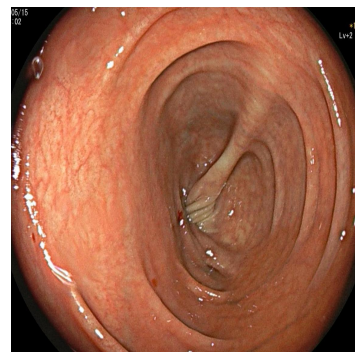

[2]Ascending Colon



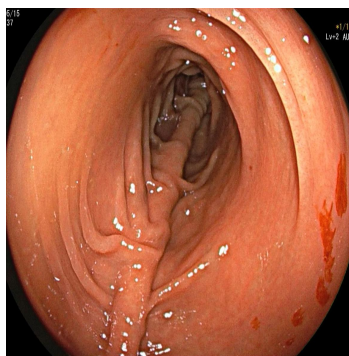

[3]Transverse Colon



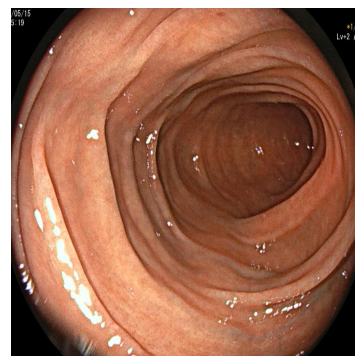

[4]Descending Colon



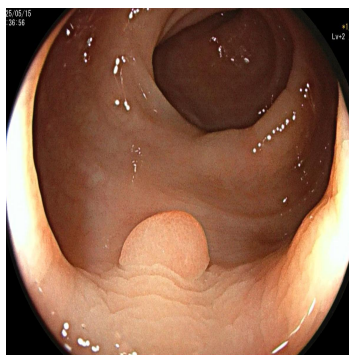

[5]Sigmoid Colon



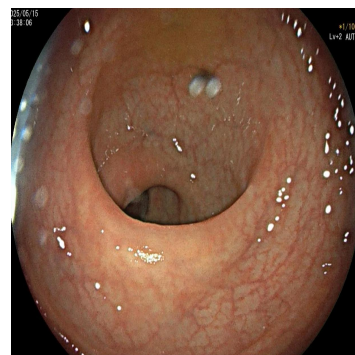

[6]Rectum

Signature _____ นพ.บัญชา ปัทมรัตน์

Reported by EndoCAPTURE