



โรงพยาบาลกมลาไสย

111 ตำบล กมลาไสย อำเภอบ้านดุง จังหวัดกาฬสินธุ์  
46130

HN : 0170324

Name : นายวราเทพ อยู่เกิด

Gender : ชาย

Age : 52 ปี

Operation Date : 16-05-2568 (11:49:07)

## โครงการคัดกรองมะเร็งลำไส้ (Colonoscopy Screening)

### Screening Report (Colonoscopy)

#### ENDOSCOPIST

นพ.กิตติพร กลิ่นขจร

#### ASSISTANTS

N/A

#### ATTENDENT

PATIENT IN: 11:47:17

OPERATION TIME : 11:49:07 - 11:56:31 ( 7 Minutes )

WITHDRAWAL TIME :

INSERTION TIME :

PLACE :

ENDOSCOPE USED : medica SN 00000 [medica]

BRIEF HISTORY :

INDICATION :

ANESTHESIA : N/A

MEDICATION : N/A

BOWEL PREPARATION : Good

TECHNIQUE : None

FINDINGS:

|                      |                                                      |
|----------------------|------------------------------------------------------|
| Anal canal:          | Normal                                               |
| Rectum:              | Normal                                               |
| Sigmoid Colon:       | Normal                                               |
| Descending Colon:    | Normal                                               |
| Splenic flexure:     | small sessile polyp 2 mm at LTC near splenic flexure |
| Transverse Colon:    | Normal                                               |
| Hepatic flexure:     | Normal                                               |
| Ascending Colon:     | Normal                                               |
| Appendiceal Orifice: | Normal                                               |
| Cecum:               | Normal                                               |
| Terminal ileum:      | N/A                                                  |

POST-DIAGNOSTIC

K635 Colonic polyp

PROCEDURE

4523 Colonoscopy

4542 Polypectomy

Hemoclip 1 pcs.

COMPLICATION : None Complication

ESTIMATED BLOOD LOSS : N/A

BLOOD TRANSFUSION : N/A

PLAN : N/A



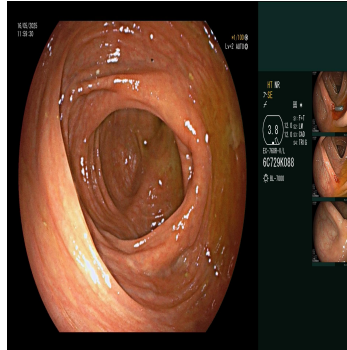

[1]Cecum



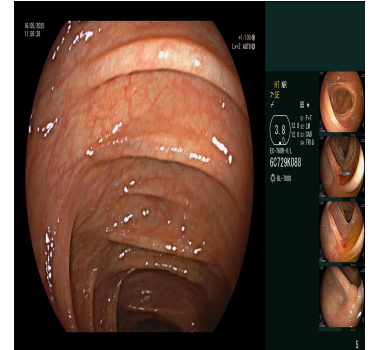

[2]Ascending Colon



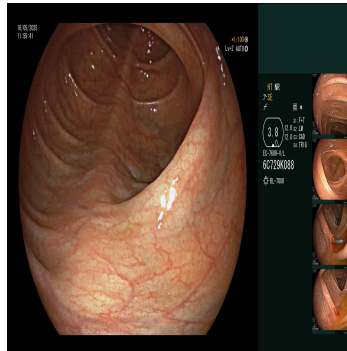

[3]Hepatic flexure



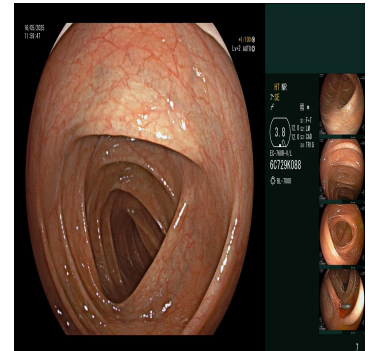

[4]Transverse Colon



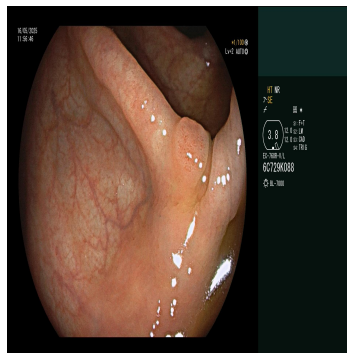

[5]Transverse Colon  
LTC near splenic flexure



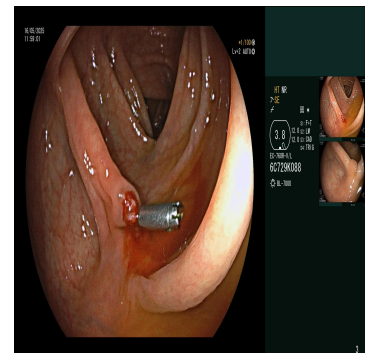

[6]Splenic flexure



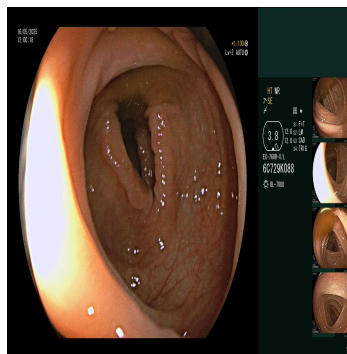

[7]Descending Colon



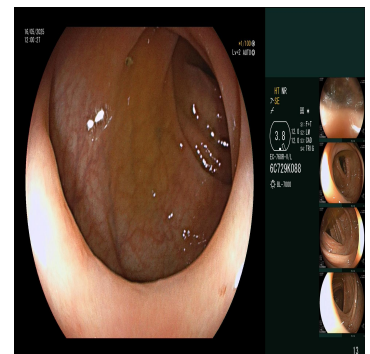

[8]Sigmoid Colon

Signature \_\_\_\_\_ นพ.กิตติพร กลิ่นขจร

Reported by EndoCAPTURE



โรงพยาบาลกมลาไสย

111 ตำบล กมลาไสย อำเภอบ้านดุง จังหวัดกาฬสินธุ์ 46130

HN : 0170324

Name : นายวราเทพ อยู่เกิด

Gender : ชาย

Age : 52 ปี

Operation Date : 16-05-2568 (11:49:07)

โครงการคัดกรองมะเร็งลำไส้ (Colonoscopy Screening)  
Screening Report (Colonoscopy)



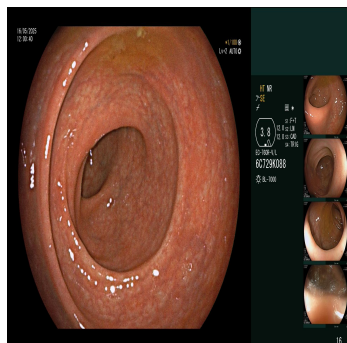

[9] Rectum



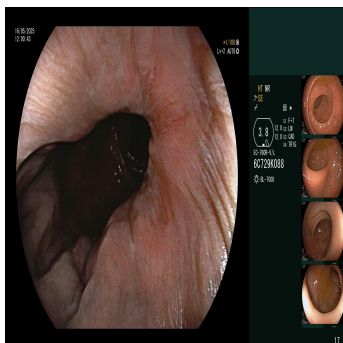

[10] Anal canal

Signature \_\_\_\_\_ นพ.กิตติพร กลิ่นขจร

Reported by EndoCAPTURE