



โรงพยาบาลกมลไสย

111 ตำบล กมลไสย อำเภอ ตำบล กมลไสย อำเภอ กมลไสย ภาพสินธุ์
46130

HN : 0171068

Name : นายจันทา จันทพรนุช

Gender : ชาย

Age : 59 ปี

Operation Date : 16-05-2568 (11:58:29)

โครงการคัดกรองมะเร็งลำไส้ (Colonoscopy Screening) Screening Report (Colonoscopy)

ENDOSCOPIST

นพ.บัญชา ปัทธารัตน์

ASSISTANTS

N/A

ATTENDENT

PATIENT IN: 11:56:46

OPERATION TIME : 11:58:29 - 12:07:40 (9 Minutes)

WITHDRAWAL TIME : 12:03:55 - 12:07:40 (3 Minutes)

INSERTION TIME : 11:58:29 - 12:03:55 (5 Minutes)

PLACE :

ENDOSCOPE USED : medica SN 00000 [medica]

BRIEF HISTORY :

INDICATION : Fit Positive

ANESTHESIA : IV sedation

MEDICATION : N/A

BOWEL PREPARATION : Excellent

TECHNIQUE : None

FINDINGS:

Anal canal:	Normal
Rectum:	Normal
Sigmoid Colon:	Normal
Descending Colon:	Normal
Splenic flexure:	Normal
Transverse Colon:	Normal
Hepatic flexure:	diverticulosis
Ascending Colon:	diverticulosis
Appendiceal Orifice:	Normal
Cecum:	diverticulosis
Terminal ileum:	N/A

POST-DIAGNOSTIC

Diverticulosis/Diverticulum

PROCEDURE

4523 Colonoscopy

COMPLICATION : None Complication

ESTIMATED BLOOD LOSS : N/A

BLOOD TRANSFUSION : N/A

PLAN : N/A



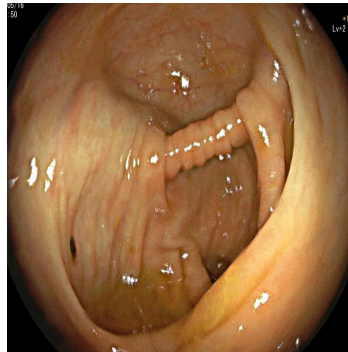

[1]Cecum



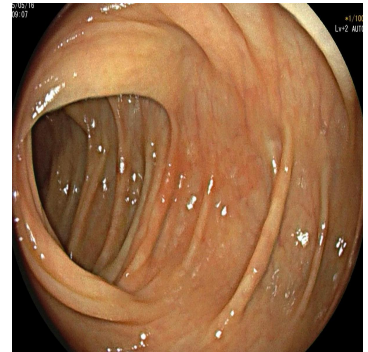

[2]Ascending Colon



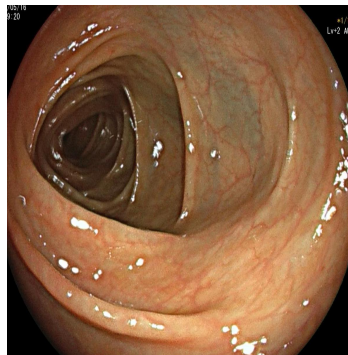

[3]Transverse Colon



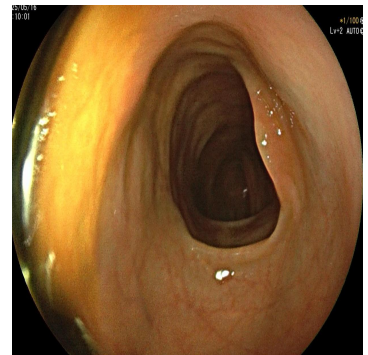

[4]Descending Colon



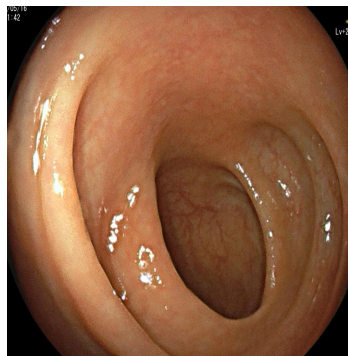

[5]Sigmoid Colon



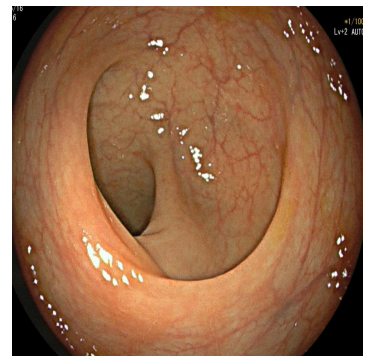

[6]Rectum

Signature

25 28

นพ.บัญชา ปัทธารัตน์

Reported by EndoCAPTURE