



โรงพยาบาลกมลาไสย

111 ตำบล กมลาไสย อำเภอ ตำบล กมลาไสย อำเภอ กมลาไสย ภาพสันธุ์
46130

HN : 0188292

Name : นางรุ่งนภา ไร่ปัดชา

Gender : หญิง

Age : 54 ปี

Operation Date : 16-05-2568 (13:50:24)

โครงการคัดกรองมะเร็งลำไส้ (Colonoscopy Screening)

Screening Report (Colonoscopy)

ENDOSCOPIST

นพ.บัญชา ปัทมรัตน์

ASSISTANTS

N/A

ATTENDENT

PATIENT IN: 13:46:13

OPERATION TIME : 13:50:24 - 14:16:40 (26
Minutes)

WITHDRAWAL TIME : 14:00:15 - 14:16:40 (16
Minutes)

INSERTION TIME : 13:50:24 - 14:00:15 (9 Minutes
)

PLACE :

ENDOSCOPE USED : medica SN 00000 [medica]

BRIEF HISTORY :

INDICATION : Fit Positive

ANESTHESIA : IV sedation

MEDICATION : N/A

BOWEL PREPARATION : Excellent

TECHNIQUE : None

FINDINGS:

Anal canal:

Normal

Rectum:

multiple sessile polyp 5-8
mm

Sigmoid Colon:

sessile polyp 6 mm

Descending Colon:

Normal

Splenic flexure:

sessile polyp 5 mm

Transverse Colon:

Normal

Hepatic flexure:

Normal

Ascending Colon:

clauiflower mass R/O
malignant polyp, biopsy
for tissue patho

Appendiceal Orifice:

Normal

Cecum:

Normal

Terminal ileum:

N/A

POST-DIAGNOSTIC

C189 CA colon

K635 Colonic polyp

K621 Rectal polyp

PROCEDURE

4523 Colonoscopy

4542 Polypectomy

Hemoclip 3 pcs. 4525 Biopsy

SPECIMEN : colonic mass, polyp colon and
rectum Bottle

COMPLICATION : None Complication

ESTIMATED BLOOD LOSS : N/A

BLOOD TRANSFUSION : N/A

PLAN : N/A



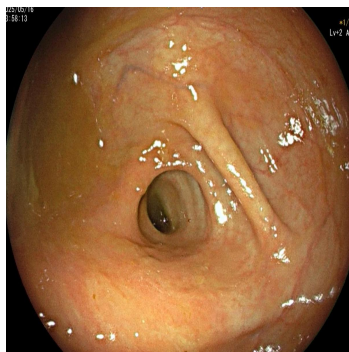

[1]Cecum



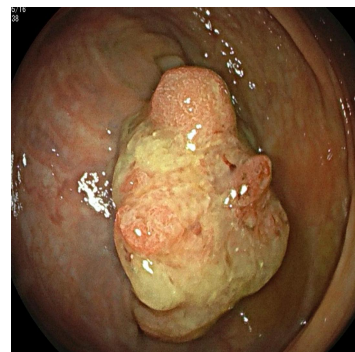

[2]Ascending Colon



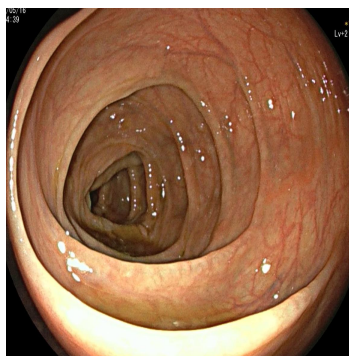

[3]Transverse Colon



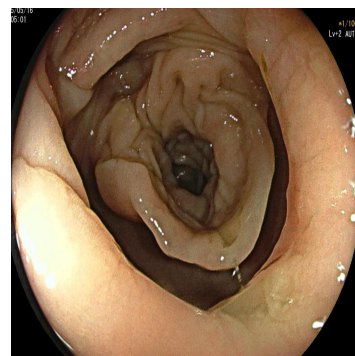

[4]Descending Colon



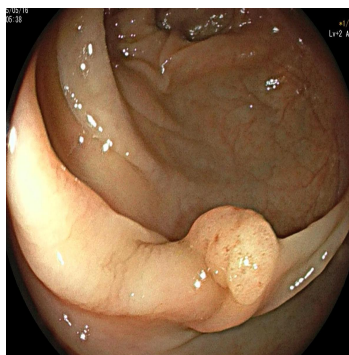

[5]Sigmoid Colon



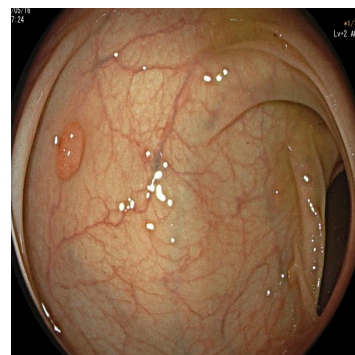

[6]Rectum



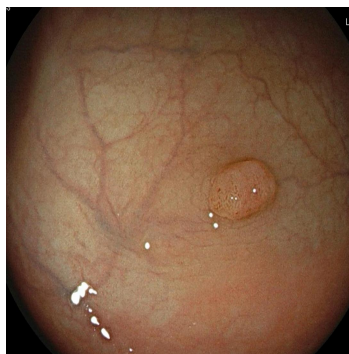

[7]Rectum



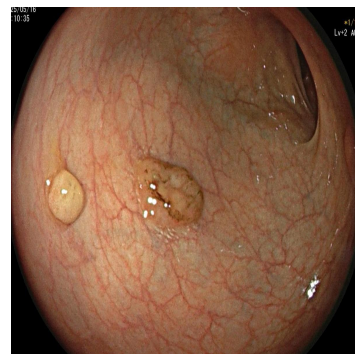

[8]Rectum

Signature _____ นพ.บัญชา ปัทมรัตน์

Reported by EndoCAPTURE