



โรงพยาบาลกมลไสย

111 ตำบล กมลไสย อำเภอ ตำบล กมลไสย อำเภอ กมลไสย ภาพสินธุ์
46130

HN : 0200138

Name : นางสุทิ ระดาเขต

Gender : หญิง

Age : 64 ปี

Operation Date : 15-05-2568 (15:43:05)

โครงการคัดกรองมะเร็งลำไส้ (Colonoscopy Screening)

Screening Report (Colonoscopy)

ENDOSCOPIST

นพ.บัญชา ปัทธารัตน์

ASSISTANTS

N/A

ATTENDENT

PATIENT IN: 15:43:05

OPERATION TIME : 15:43:05 - 15:52:11 (9 Minutes)

WITHDRAWAL TIME : 15:47:55 - 15:52:11 (4 Minutes)

INSERTION TIME : 15:43:05 - 15:47:55 (4 Minutes)

PLACE :

ENDOSCOPE USED : medica SN 00000 [medica]

BRIEF HISTORY :

INDICATION : Fit Positive

ANESTHESIA : IV sedation

MEDICATION : N/A

BOWEL PREPARATION : Good

TECHNIQUE : None

FINDINGS:

Anal canal:	Normal
Rectum:	Normal
Sigmoid Colon:	Normal
Descending Colon:	Normal
Splenic flexure:	Normal
Transverse Colon:	Normal
Hepatic flexure:	Normal
Ascending Colon:	Normal
Appendiceal Orifice:	Normal
Cecum:	Normal
Terminal ileum:	N/A

POST-DIAGNOSTIC

Normal Colonoscopy

PROCEDURE

4523 Colonoscopy

COMPLICATION : None Complication

ESTIMATED BLOOD LOSS : N/A

BLOOD TRANSFUSION : N/A

PLAN : N/A



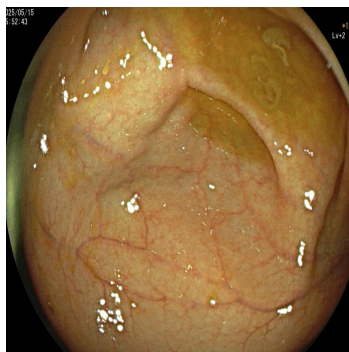

[1]Cecum



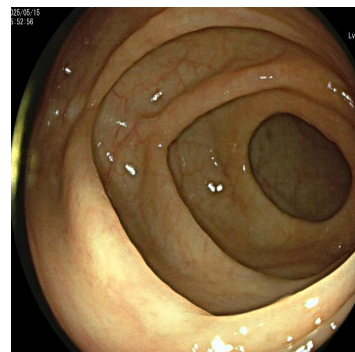

[2]Ascending Colon



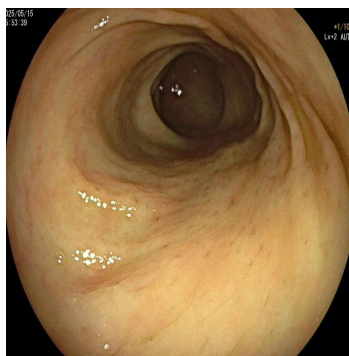

[3]Transverse Colon



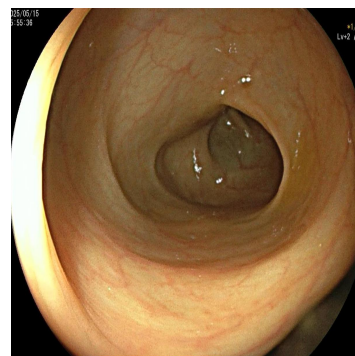

[4]Descending Colon



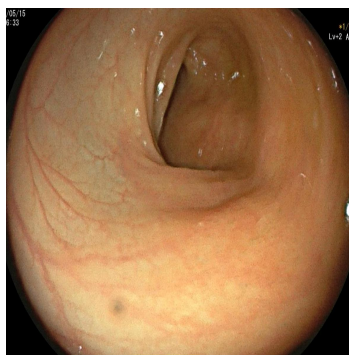

[5]Sigmoid Colon



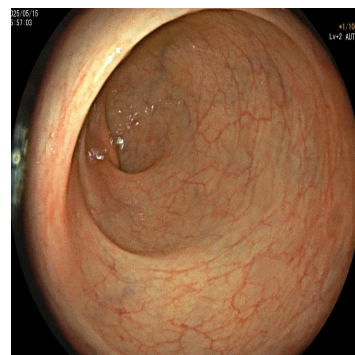

[6]Rectum

Signature _____ นพ.บัญชา ปัทธารัตน์

Reported by EndoCAPTURE