



โรงพยาบาลกมลาไสย

111 ตำบล กมลาไสย อำเภอ ตำบล กมลาไสย อำเภอ กมลาไสย ภาพสันธุ์
46130

HN : 0200202

Name : นางวิราวรรณ ยุกุลเมฆ

Gender : หญิง

Age : 56 ปี

Operation Date : 15-05-2568 (14:50:55)

โครงการคัดกรองมะเร็งลำไส้ (Colonoscopy Screening)

Screening Report (Colonoscopy)

ENDOSCOPIST

นพ.บัญชา ปัทถารัตน์

ASSISTANTS

N/A

ATTENDENT

PATIENT IN: 14:50:55

OPERATION TIME : 14:50:55 - 15:04:25 (13
Minutes)

WITHDRAWAL TIME : 14:57:36 - 15:04:25 (6
Minutes)

INSERTION TIME : 14:50:55 - 14:57:36 (6 Minutes
)

PLACE :

ENDOSCOPE USED : medica SN 00000 [medica]

BRIEF HISTORY :

INDICATION : Fit Positive

ANESTHESIA : IV sedation

MEDICATION : N/A

BOWEL PREPARATION : Good

TECHNIQUE : None

FINDINGS:

Anal canal: Normal

Rectum: Normal

Sigmoid Colon: Normal

Descending Colon: Normal

Splenic flexure: Normal

Transverse Colon: Normal

Hepatic flexure: Normal

Ascending Colon: sessile polyp 3 mm,
specimen loss

Appendiceal Orifice: Normal

Cecum: Normal

Terminal ileum: N/A

POST-DIAGNOSTIC

K635 Colonic polyp

Diverticulosis/Diverticulum

PROCEDURE

4523 Colonoscopy

4542 Polypectomy

specimen loss

COMPLICATION : None Complication

ESTIMATED BLOOD LOSS : N/A

BLOOD TRANSFUSION : N/A

PLAN : N/A



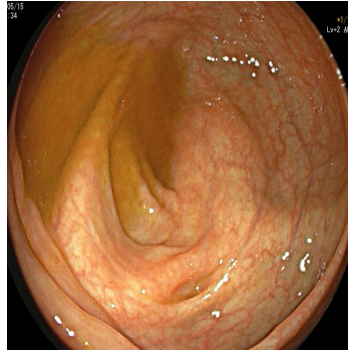

[1]Cecum



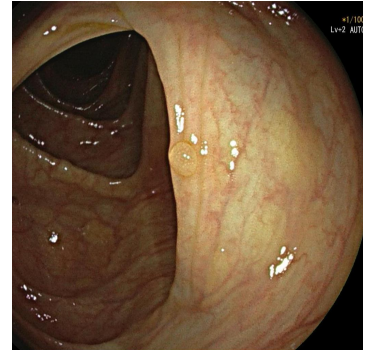

[2]Ascending Colon



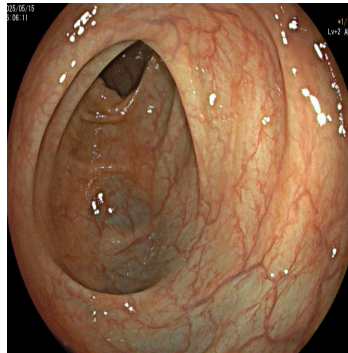

[3]Transverse Colon



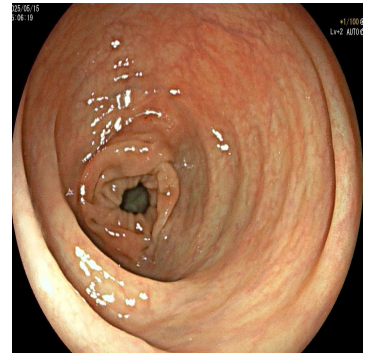

[4]Descending Colon



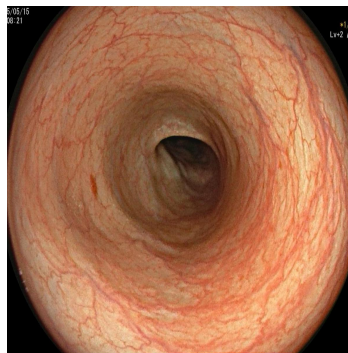

[5]Sigmoid Colon



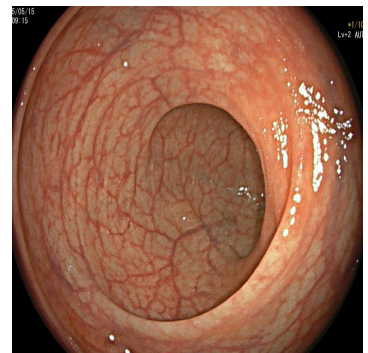

[6]Rectum

Signature

25 Dr.

นพ.บัญชา ปัทถารัตน์

Reported by EndoCAPTURE