



โรงพยาบาลกมลาไสย

111 ตำบล กมลาไสย อำเภอบ้านดุง จังหวัดกาฬสินธุ์ 46130

HN : 0200534

Name : นางสาวสมหมาย วัฒนศิริ

Gender : หญิง

Age : 65 ปี

Operation Date : 16-05-2568 (11:13:17)

โครงการคัดกรองมะเร็งลำไส้ (Colonoscopy Screening)

Screening Report (Colonoscopy)

ENDOSCOPIST

นพ.กิตติพร กลิ่นขจร

ASSISTANTS

N/A

ATTENDENT

PATIENT IN: 11:12:53

OPERATION TIME : 11:13:17 - 11:27:23 (14 Minutes)

WITHDRAWAL TIME : 11:17:39 - 11:27:23 (9 Minutes)

INSERTION TIME : 11:13:17 - 11:17:39 (4 Minutes)

PLACE :

ENDOSCOPE USED : medica SN 00000 [medica]

BRIEF HISTORY :

INDICATION : CRC screening
Fit Positive

ANESTHESIA : N/A

MEDICATION : N/A

BOWEL PREPARATION : Good

TECHNIQUE : None

FINDINGS:

Anal canal:

Normal

Rectum:

pedunculated polyp 5 mm
15 cm from AV

Sigmoid Colon:

Normal

Descending Colon:

Normal

Splenic flexure:

Normal

Transverse Colon:

Normal

Hepatic flexure:

Normal

Ascending Colon:

Normal

Appendiceal Orifice:

Normal

Cecum:

Normal

Terminal ileum:

N/A

POST-DIAGNOSTIC

K621 Rectal polyp

PROCEDURE

4523 Colonoscopy

4542 Polypectomy

4543 Adrenalin injection

45432 Hemoclip

4836 EMR

SPECIMEN : rectal polyp Bottle

COMPLICATION : None Complication

ESTIMATED BLOOD LOSS : N/A

BLOOD TRANSFUSION : N/A

PLAN : N/A



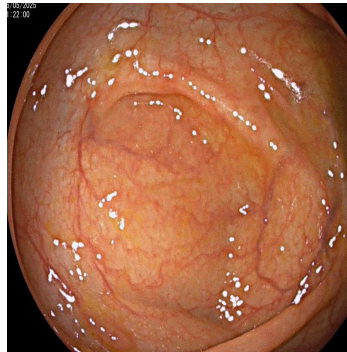

[1]Appendiceal Orifice



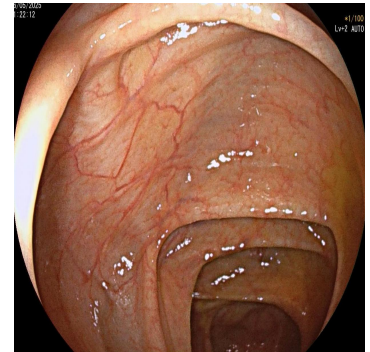

[2]Ascending Colon



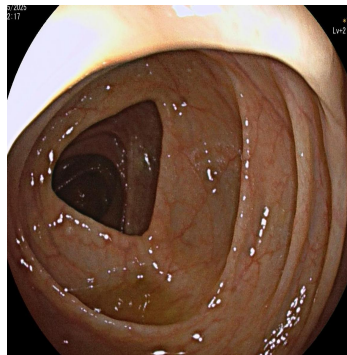

[3]Transverse Colon



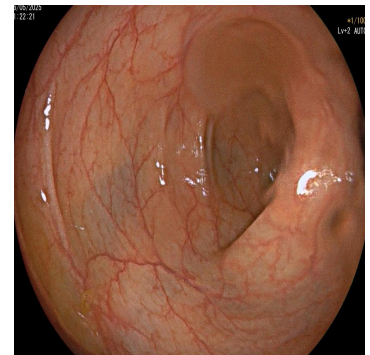

[4]Splenic flexure



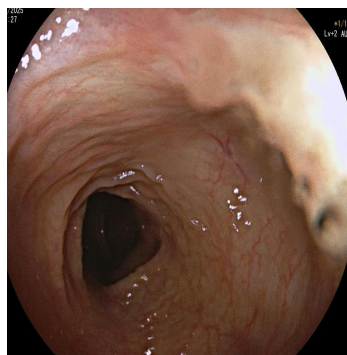

[5]Descending Colon



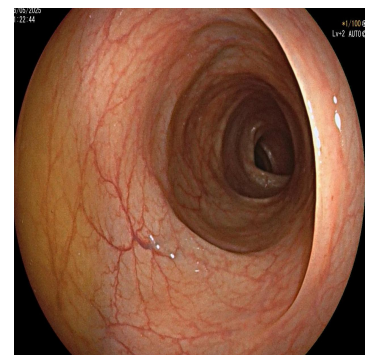

[6]Descending Colon



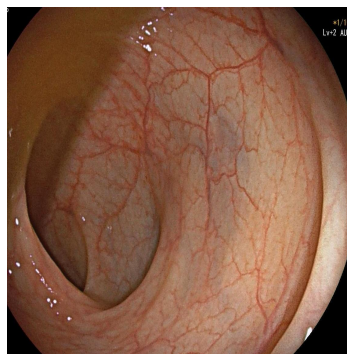

[7]Sigmoid Colon



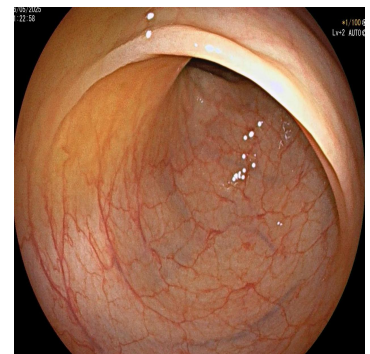

[8]Sigmoid Colon

Signature

นพ.กิตติพร กลิ่นขจร

Reported by EndoCAPTURE



โรงพยาบาลกมลาไสย

111 ตำบล กมลาไสย อำเภอบ้านดุง จังหวัดกาฬสินธุ์ 46130

HN : 0200534

Name : นางสาวสมหมาย วิรัตน์ศรี

Gender : หญิง

Age : 65 ปี

Operation Date : 16-05-2568 (11:13:17)

โครงการคัดกรองมะเร็งลำไส้ (Colonoscopy Screening)
Screening Report (Colonoscopy)



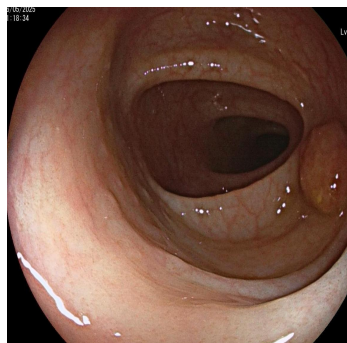

[9] Rectum
15 cm from AV



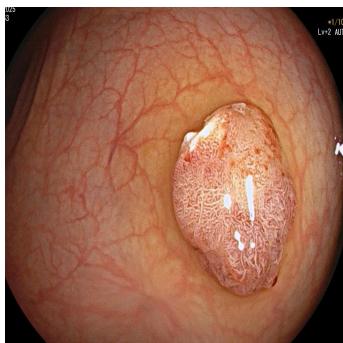

[10] Rectum



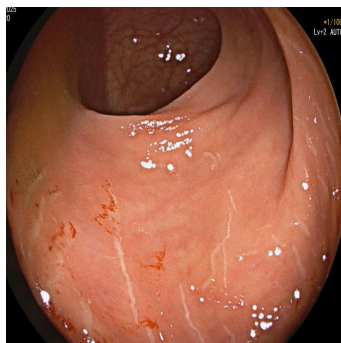

[11] Anal canal

Signature

พ.กิตติพร กลิ่นขจร

Reported by EndoCAPTURE