



## โครงการคัดกรองมะเร็งลำไส้ (Colonoscopy Screening)

### Screening Report (Colonoscopy)

#### ENDOSCOPIST

#### ASSISTANTS

#### ATTENDENT

นายแพทย์จักรกริช เลื่อนคำแสน วิชากรณ, นวรัตน์, ธีรพงษ์

PATIENT IN: 10:20:00

OPERATION TIME : 10:21:00 - 11:07:00 ( 46 Minutes )

WITHDRAWAL TIME : 10:32:00 - 11:07: (35 Minutes)

INSERTION TIME : 10:21:00 - 10:32:00 ( 11 Minutes )

PLACE :

ENDOSCOPE USED :

BRIEF HISTORY :

INDICATION : Fit Positive

ANESTHESIA : IV sedation  
ประทีป

MEDICATION : N/A

BOWEL PREPARATION : Good

TECHNIQUE : None

FINDINGS:

Anal canal:

normal

Rectum:

polyp 8 mm at upper  
rectum

Sigmoid Colon:

polyp at 40 cm xII , polyp at  
30 cm NICE II

Descending Colon:

normal

Splenic flexure:

normal

Transverse Colon:

polyp 7 mm, NICE I at mid  
transverse colon

Hepatic flexure:

normal

Ascending Colon:

polyp 5 mm NICE I at  
ascending

POST-DIAGNOSTIC

K635 Colonic polyp

PROCEDURE

4523 Colonoscopy

4542 Polypectomy

COMPLICATION : None Complication

ESTIMATED BLOOD LOSS : N/A

BLOOD TRANSFUSION : N/A

PLAN : N/A



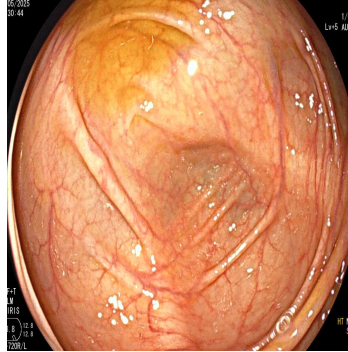

[1]Cecum



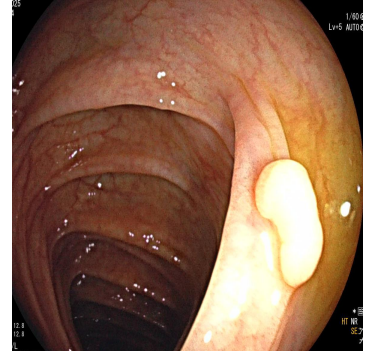

[2]Ascending Colon



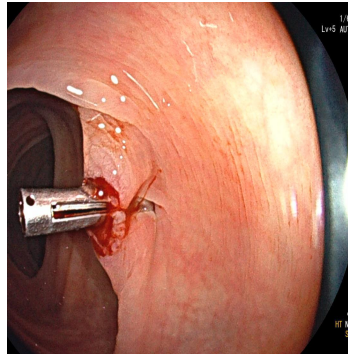

[3]Transverse Colon



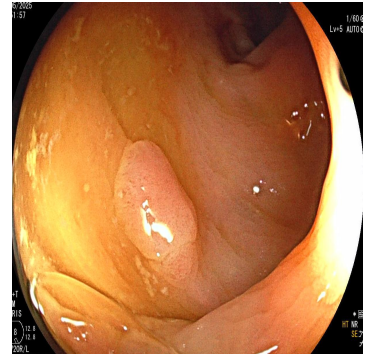

[4]Sigmoid Colon  
proximal sigmoid



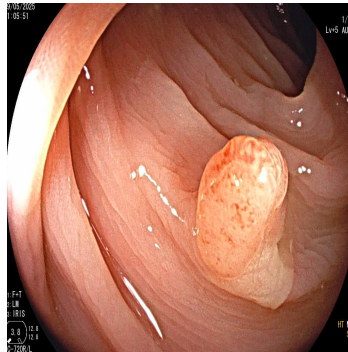

[5]Sigmoid Colon  
distal sigmoid



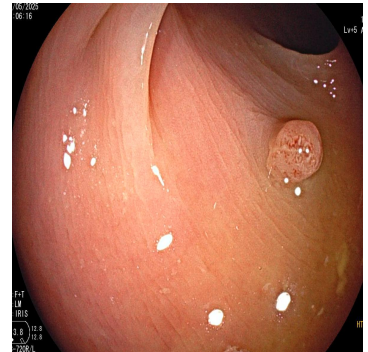

[6]Rectum  
upper rectum



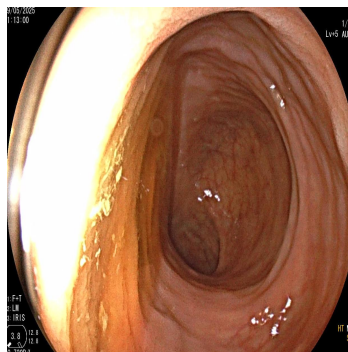

[7]Rectum

Signature \_\_\_\_\_ นายแพทย์จักรกริช เลื่อนคำแสน

Reported by EndoCAPTURE